Investigation study of some parasites infected domestic pigeon (Columba livia domestica)in Al-Dewaniya city

Alaa Abdul Aziz Abed, Hala Abbas Naji, Atiaf Ghanim Rhyaf

Department of pathology and poultry diseases College of veterinary medicine university of Al-Qadissiya/Iraq

Abstract: The objectives of present study were to investigate some types of parasites that infects pigeon and study the histopathological changes of the intestine and liver from parasitized pigeons, 95 pigeon were examined obtained from local market of Al-Dewniya city oblood samples were examined for blood parasites, oral cavity and intestine examined for trichomonas and helminthes respectively 0,28/95(29.47%) with blood parasites (Haemoproteus spp),63 pigeon of 95(66.31%) were parasitized with tape worms 19(20%) belongs to Cotugnia spp, and 44 (46.31%) belongs to Raillietina spp. 0,37/95(38.94%) with nematodes (Ascaridia spp.),10/95(10.52%) with Trichomonas, and 7/95(7.36%) apparently clean, we recorded alsomany birdsholds more than one parasite,

Histopathological study shows there are ulceration and sloughing of epithelial lining of intestine mucosa, distraction and degeneration of villi. Also there are desquamation of epithelium, destruction of secretary glands, infiltration of inflammatory cells and atrophy of villi. Liver of pigeon show sever necrosis and infiltration of inflammatory cells also there is vaculation of hepatocytes, congestion, hyperplasia of hepatocytes and some hepatocytes undergone fatty changes.

Our results showed that there are a serious problem in the domesticated pigeonswe conclude the problem is need more study and not easy to solved and need more hard work to be minimized

Key word: pigeon parasites, AlDewaniya, domestic pigeon

I. Introduction

Pigeon are worldwide free living species which found of ancient time, (Sari et al., 2008) and are most widely distributed among hoppy in the world including Iraq, in some countries pigeon are used for human food as well as ornamental purposes, also feral pigeon used as a bioindicator of chemical pollution (klein etal., 2008, Nam etal., 2004), In Iraq pigeon s are kept solely for ornamental purposes, although pigeon are considers as a serious health problem for man(Vazquez etal., 2010, Ritchie etal., 1994, Gonzalez-Acuna etal., 2007) and livestock including poultry(Weber, 1979), it may carry such many infectious agents or pathogens as Campylobacter and Chlamuydophila psittaci(Vazquez etal., 2010) and Listeria Salmonella, Asperigllus and Newcastle disease (Al-Jumaily etal., 1989, Ritchie etal., 1994, Barnek etal., 2003, Haag-Wackernagel and Moch 2004) and Microsporidia, including Enterocytozoon and Encephalitozoon (Haro etal., 2005), and Nematodes such as Filaria(Pizarro etal., 1994) Humans or may be other poultrymay be infected by dry fecal dust, (Marques et al., 2007), this preliminary work was carried out with the aim of determining the presence of the most prevalent parasites in domestic pigeon of Al-Diwaniya city.

II. Material and Methods

A sample of 95 pigeons (*Columba livia domestica*) were randomly selected from local market at Al-Dewaniya city to be examined in this study, the specimens consist of 42 adult females and 53 adult males ,It does not seems diseased (apparently healthy), the period of study between March to November 2010.

Blood samples

Blood was obtained from wing(brachial) vein or sometimes from the heart of each bird and used for the preparation of blood smear ,leave to dried and fixed in absolute methanol and stained with 5-10% Giemsa stain (PH.7.2) for detection the presence of any blood parasites.

Buccal cavity

Fresh scraping from oral mucosa with pale yellow lesion were taken to clarified the presence of *Trichomonas* gallinae, the identification is easy and not so difficult, it done by preparation of wet mount and confirmed by the motile trophozoites with pear-shaped parasite. (McDougald, 2003)

Evisceration

The evisceration process include complete separation of digestive tract from esophagus to vent was investigated of any presence of ant type of worms ,when it found ,the worms cleaned in saline and the identification done by dissecting microscope then preserved in 70% ethanol .(Soulsby, 1986)

Histopathology

For histopathology ,pieces of 1-2cm3 from intestine and liver taken then kept in normal buffered formalin for fixation , processed routinely in histokinette , cut at 5mm thickness by microtome (Juny 4291, west Germany) and stained with Haematoxylin &Eosin stain then examined under light microscope. (Luna 1968)

III. Results and Discussion

Healthy pigeons without any significant size difference are chosen, Five form of parasites were identified in the pigeon under examination of our study (Table. 1). Our results revealed that this 5 form of parasites are belong to many species of Cestode ,Nematode,blood parasite and GIT protozoa .

The prevalence percentage of infection was 28(29.47%), 10(10.52%), 30(31.57%), 44(46.31%), 37(38.94%) for *Haemoproteus spp.*, *Trichomonas*, *Cotugnia spp*, *Raillietina spp.*, *Ascaridia spp.* respectively, however there is some differences between adult female and adult male, also many birds not just harbor one parasite but others have 2 or more.

Table 1. showed the type of parasites and infection rate				
Parasite spp.	No. of infected birds	Total %	Male	Female
			No. and % of infected birds	No. and % of infected birds
Hemoproteus	28/95	(29.47%)	10/28(35.7%)	18/28(64.3%)
Trichomonas	10/95	(10.52%)	4/10(40%)	6/10(60%)
Cotugina spp.	19/95	(20 %)	8/19(42.1%)	11/19(57.9%)
Raillietina spp.	44/95	(46.31%)	21/44(47.7%)	23/44(52.3%)
Ascaridia spp.	37/95	(38.94%)	17/37(46%)	20/37(54%)

With respect to blood parasite (Table.1) showed higher percentage in the female than male, the examined blood smear showed that the cytoplasm of RBCs, contains variable amounts of a golden—brown granular pigment gametocyte, Fig.1, as mentioned by (Bennett etal., 1993, Ritchie etal., 1994) blood parasites it seems to be belong to the *Haemoproteus spp.*.two spp. were recorded by (Lund, 1972) *H. columbae* and *H. saccharovi* in pigeons and doves.

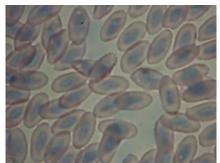

Fig. 1 Goleden brown bodies

Haemoproteus spp it was the first blood parasites recorded in the pigeon in Mousl province(north of Iraq) (Al-Janaby etal.,1980), while it was first time recorded in Al-Diwaniya city(middle Euphrates) according to our knowledge, with total infection rate of 29.47%, this parasite have been repeatedly identified in many birds worldwide with different rate of infection ,18.8% (Senlik etal.,2005) 43.2% (Gulnaber etal.,2002), it clearly that the infection rate of female were higher 64.3% than male 35.7%, while (Senlik etal., 2005) found no difference between male and female ,our result in agreement with (Earle and Little,1993), but in contrast with Al-Barwari and Saeed,2012 who they found that ,male pigeon have more prone than female to infection , the infection rate of blood parasites may be depending on many factors related to the variation in the incidence or prevalence like health status of bird , sex, age, feeding and feeding habitats, season and the presence of transmitters (Senlik etal., 2005), beside that we can say that the results variation influenced by vector abundance.

Trichomonas is unicellular organism, motile with flagella, have pear shaped, Trichomonads multiplied locally in secretions, *T. gallinae* invade the mucosal surface of the buccal cavity, sinuses, pharynx, esophagus, and crop

(**McDougald, 2003**), the total infection rate was 10.52 %, female with 60% of infection rate, while male with 40% as shown in the (Table 1)

The infection rate of *T. gallinae* was the lowest among all parasites identified from sampled pigeon ,the reason may be the selective procedure (only birds with obvious lesion),this result is with agreement of study (**Tasca etal., 1999**)but differ from (**Martinez-Moreno etal., 1989**)

Two species of tape worms were found, Cotugnia spp. and Raillietina spp. Which both belong to the Davaineidae family, They were recovered from small intestine anchored to the mucosa with thickened wall and small scattered nodules, the birds also suffered from enlargement of heart and liver, some heavy infected birds showed semi-necrotic membrane we believed this lesion is results from anther secondary bacterial infection in the intestine due to destruction of intestinal epithelium by parasites, hemorrhage have been noticed in others may be due to irritation of heavy infection, there is differences were found between male and female in the degree of parasitism, with respect to Cotugnia sppthis study showed that the infection rate of female was higher 57.9% than male 42.1% with total rate 20%, while Al Jabri (2006) found the infection rate of domesticated pigeon with Cotugna intermedia was 13%, according to (Al-Bayati 2011) the prevalence with Cotugna intermetia in Diyala city(middle of Iraq) was found to be 21%, with regard to Raillietina spp. which recorded previously in Iraq by (AlHubaity and AlHabib 1979, Zangana, 1982, Sawada et al., 1990 and AlBarwari and Saeed, 2012), Al-Bayati (2011) recorded 36.5% infected pigeon with Raillientina microcantha, and AlHubaity and AlHabib (1979) recorded that R. tetragona in 18.5% of domestic fowls from the Mosul district, but our study showed that the total rate was 46.31%, while the infection rate of female was 52.3%, while male 47.7%, we need more investigation and more samples to confirm this fact and to explain the causes for high prevalence recorded here, although (Forondaetal., 2004) they said Raillietina is one of the most prevalent helminthes in pigeon , this information may be highlighted the dangerous role of pigeon to play in poultry and may be human health, the total rate of cestodes in our study was 66.3%. The other investigations demonstrated that the prevalence with cestodes in pigeons (Columba livia) was found to be 73% (Al-Bayati, 2011), and in Al-Basrah city (south of Iraq) (67.4%) (Mustafa, 1984). These results is higher than the result recorded in Nineva (mousl) and some areas of Erbil and Duhouk provinces with(0.66%) infection percent (Zangana ,1982).

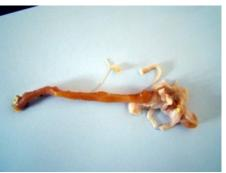

Fig.2 Raillietina

We also recorded a worms belong to *Ascaridia spp*.(Nematodes) with no gross lesion ,although there is differences between male46% and female 54% in the infection rate with total of 38.94%, **Zangana (1982)** from the first researchers who described the *Ascaridia galli* in pigeon, He recorded 30% infection rate in the pigeon of Mousl province according to our study in the Al- Diwaniya city it was higher with low burden may be for that the birds seems in good physical condition with no gross lesion, but again such birds considers as potential source of poultry infection .

It's clear that, only 7 birds apparently clean from parasitism with percentage of 7.36% this situation revealed a presence of serious problem in domesticated pigeons, although infected birds appear as healthy birds with normal body size may be due to the heavy of infection, rather than prevalence ,a high percentage of parasitized pigeon a problem must look after and more samples needs for a confidence statistical analysis.

This high percentage of infected pigeons, this fact may shed light on the role of pigeons in the perpetuation or continuation of the different pathological agents and may lead to infect more and more number of pigeons that contact with infected ones. Finally a little information about the reality of the infection prevalence, misdiagnosis and errors in treatment, Poor sanitation, unsuitable condition, crowding ,heavy presence of vectors and low value food, factors can related with continuity of infection rate in the pigeon, we must concentrate on the education of the owners

The histopathology of the infected intestine with tape worm described as follows, Pathologically the study showed there are ulceration and sloughing of epithelial layer of intestinal mucosa (figure 1 and 2), destruction and degeneration of villi (figure 3) and desquamation of epithelium (figure 4 and 5), These results

are agreed with (Samad, etal.,1986), also there are destruction of secretary glands and infiltration of inflammatory cells (figure 6 & 7) and atrophy of villi (figure 8)

These observation agree with (Padhi,etal, 1986) who reported similar pathologicallesions in gut of Desi fowls that infected with *R. echinobothrida*, who showed desquamation of epithelium, congestion, cellular infiltration, hemorrhagic exudates and desquamation of sub-mucosal glands especially in duodenal These changes may be linked to the migration of the larvae during the tissue phase of the life cycle.also the atrophy of villi and infiltration of inflammatory cell especially lymphocyte and eosinophil agreed with *Al Jabri* (2006). these changes is due to contact of villi with parasite and leads to atrophy and malabsorption

The report showed that the liver of infected birds had severe necrosis and infiltration of inflammatory cells(figure 8&9), vaculation—of hepatocytes and congestion(figure10 & 11) fatty degeneration and areas of coagulation necrosis of the hepatic cells most predominantly at the portal areas(figure 12) this agreed with(Bahrami etal.,2013) they report there were mononuclear and polymorphonuclear cellular infiltrations in the necrotized areas with fatty degeneration. The liver had congested blood vessels and congested sinusoids. These vital organs of the body, such effects of them, could lead to high mortality, or could lead to secondary infections. It is hereby recommended that further research be conducted to ascertain any histopathological effects of tape worms or *nematode* infection on the vital organs, in support of the present study.

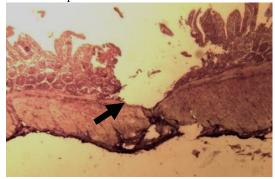

Figure(1): Histopathological section of intestine of pigeon show the mucosa ulceration and sloughing of epithelial lining of villi and degeneration(black arrow)(4X H&E)

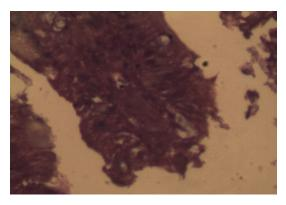

Figure(2): Histopathological section of intestine of pigeon show the mucosa ulcerationand sloughing of epithelial lining of villi and degeneration.(100X H&E)

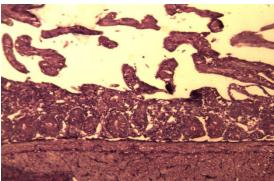

Figure(3):Histopathological section of intestine of pigeon show distraction and degeneration of villi (10X H&E)

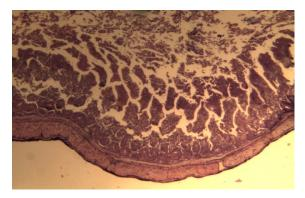

Figure(4): Histopathological section of intestine of pigeon show desquamation of epithelium(4X H&E).

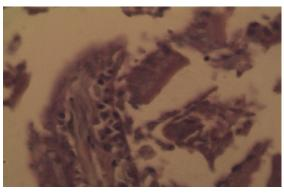

Figure(5): Histopathological section of intestine of pigeon show desquamation of epithelium(100XH&E)

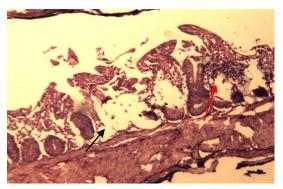

Figure(6): Histopathological section of intestineof pigeon show destruction of secretary glands(black arrow) and infiltration of inflammatory cells(red arrow) (10X H&E)

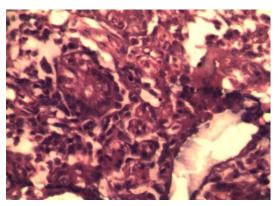

Figure(7): Histopathological section of intestine of pigeon show infiltration of inflammatory cell(100X H&E)

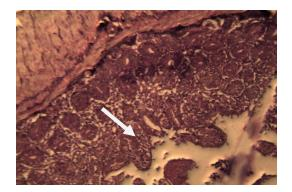

Figure(8): Histopathological section of intestineof pigeon show atrophy of villi (white arrow)(10X H&E)

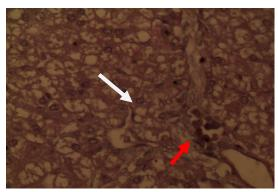

Figure(9):Histopathological section of liver ofpigeon show sever necrosis(white arrow)and infiltration of inflammatory cells(red arrow) (40X H&E)

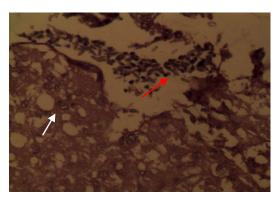

Figure(10):Histopathological section of liver pigeon show vaculation of hepatocytes and congestion(red arrows)(40X H&E)



Figure(11):Histopathological section of liver of pigeon show hyperplasia of hepatocytes (yellow arrow) (40X H&E)

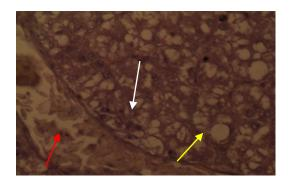

Figure(12):Histopathological section of liver of pigeon show fatty changes(yellow arrow) congestion(red arrow) and infiltrationof inflammatory cells (white arrow) (40X H&E)

References

- [1]. Al-Barwari, S. and Saeed, I.; 2012. The parasitic communities of the rock pigeon Columba Livia in Iraq Component and Importance . Turkiye Parazitol. Derg. 36:232-239.
- [2]. Al-Bayati N. Y. 2011. Astudy on pigeons (Columba livia) Cestodes infection in
- [3]. Diyala Province. Diyala Agri. Sci. J.. 3 (2)1-12.
- [4]. Al-Hubity, I.A.and Al-Habib, W.M.S. 1979.A survey of the helminth parasites of the domestic fowl (Gallus gallus domesticus) in Mosul district, Iraq. Mesopotamia J Agric; 14: 197-205.
- [5]. Al Jabri M. K. 2006. Diagnostic and pathological study of the tapeworm parasitized the GIT of the three types of pigeons in the province of Najaf. Master Thesis, college of Science, University of Kufa
- [6]. Al-Janabi, B.M.; Al-Sadi, H.I.; and Hayatee, Z.G. 1980Some parasites of pigeons from Mosul province. J Coll Vet Med; 1: 15-26.
- [7]. Al-Jumaily, W.T.; AL-Atar, M.A.; Al-Tae, A.R.; Mansour, A.D.; Jiad, J.H. and Abdul-Latif, H.1989. The incidence of Salomenlla and serological evidence of Nwecastle disease in some wild birds from Baghdad area. JBSR., 20:213-219.
- [8]. Bahrami, A. M.;Razmjoo, M.; Hafaziahmadi, M. R.;Louei, M. A. and Hosseini E. .2013. Histo-pathological effects of different arthropoda, oocyste and worms infestation on the wild pigeon. European Journal of Experimental Biology, 2013, 3(1):411-416.
- [9]. Barnek, B.W.;Barnes, H.J.;Beard, C.W.;McDougald, L.R.;Siaf, Y.M.Diseses of Poultry, 10th ed. Ames, IA:Iowa State University Prss
- [10]. Bennett, G.F.; Peirce, M.A.; and Ashford, R.W. 1993. Avian haematozoa: Mortality and pathogenicity. J Nat Hist; 27: 993-1001. [CrossRef]
- [11]. Earle, R.A.; Little, R.M. 1993. Haematozoa of feral rock doves and rock pigeons in mixed flocks. S Afr J Wildl Res; 23: 98-100.
- [12]. Foronda, P.; Valladares, B.; Rivera-Medina, J.A.;, Figueruelo, E.; Abreu, N.; and Casanova, J.C.2004. Parasites of Columba livia (Aves: Columbiformes) in Tenerife (Canary Islands) and their role in the conservation biology of the Laurel pigeons. Parasite 11:311-316
- [13]. Gonzalez-Acuna, D.; Silva, G.; Moreno, S.L.; Cerda, L.F., Donoso, E.S.; Cabello, C.J.; and Lopez, M.J.2007. Detection of some zoonotic agents in the domestic pigeon (Columba livia) in the city of Chillan, Chile. Rev Chilena Infectol, 24:199-203.
- [14]. Gulanber, A.; Tuzer, E.;and Cetinkaya, H. 2002. Haemoproteus columbae infections and Pseudolynchia canariensis infestations in pigeons in Istanbul, Turkey. Istanbul Univ Vet Fak Derg Istanbul; 28: 227-9.
- [15]. Haag-Wackernagel, D.and Moch ,H. 2004.Health hazards posed by feral pigeons. J. Infect . 48:307-313.
- [16]. Haro, M.; Izquierdo, F.; Henriques-Gil, N.; Andre's, I.; Alonso, F.; Fenoy, S.; and del A' guila, C. 2005. First Detection and Genotyping of Human-Associated Microsporidia in Pigeons from Urban Parks. Appl.Environ. Microbiol.: 71 (6) 3153–3157.
- [17]. Klein, R.; Bartel, M.; Paulus, M.; Quack, M.; Tarricone, K.; Wagner, G.; Ball, M.; Ru"del, H.; and Schlu"ter, C. 2008. Pollution of urban industrial ecosystems in Germany—the use of bioindicators from different trophic levels. Environ Bioindic 3:W19.
- [18]. Luna, L.G. 1968.Manual of histologic staining methods of the armed force institute of pathology .3rd ed. ,McGraw Hill book company , Toronto.london ,Sydney .p.p.12-31.
- [19] Lund, E. E. 1972. Other protozoan diseases. In M. S. Hofstad, B. W. Calnek, C. F. Helmboldt, W. M. Reid, and H. W. Yoder, Jr. (eds.). Diseases of Poultry, 6th ed. Iowa State University Press: Ames, IA, 990 1046.
- [20]. Marques, S.M.; De Quadros,R.M.; Da SailvaC.J.; and BaldoM.2007. Parasites of pigeons (Columba livia) in urban areas of Lages, Southern Brazil. Parasitol. Latino Amr., 62: 183-187.
- [21]. Martinez- Moreno, F.J.; Martinez- Moreno, A.; Becerra- Martell, C.; Martinez Cruz, M. deS.1989. Parasitic fauna of pigeon Columba livia I Cordoba Province, Spain. Rev Iber Parasitol. 49:270-281.
- [22]. McDougald LR, 2003:In: Saif YM. (chief editor) ,Barnes HJ , Glisson JR , Fadly AM , McDougald LR, and Swayne D. Diseases of poultry. 11th ed, Iowa state press, Ames, Iowa.;pp.1006-1008.
- [23]. Mustafa, F.A. 1984. Epidemic study on some cestode infecting the elimentary canal of pigeons. M. Sc. Theses, Coll. Sci., Univ. Basrah. Pp. 113.
- [24]. Nam, D.H.; Lee, D.P.;and Koo, T.H. (2004) Monitoring for lead pollution using feathers of feral pigeons (Columba livia) from Korea. Environ Monit Assess 95:13–22.
- [25] Padhi ,B.C. ; Misra , S.C. and Panda ,D.N. 1986."Pathology of helmintheasis on Desi fowls : Cestode infection". India J. Anim. Hlth.: 25 : 127-131 .
- [26]. Pizarro, M.; Villegas, P.; Rodriguez, A.; and Rowland, G. N. 1994. Filariasis (Pelecitus sp.) in the Cervical Subcutaneous Tissue of a Pigeon with Trichomoniasis. AvianDiseases 38:385-389.
- [27]. Ritchie,B.W.;Harrison,G.J.;Harrison,L.R.1994.AvianMedicine:Principles and Applications. Lake Worth, FL: Wingers Publishing Inc.
- [28]. Samad, M.A.; Alam, M.M. and Bari, A.S.M. 1986. Effect of Raillietina echinobothrida infection on blood values and intestinal tissues of domestic fowls of Bangladesh. Vet. Para.J.; 21 (4) 279-284.).
- [29]. Sari, B.; Karatepe, B.; Karatepe, M.and Kara, M.. 2008. Parasites of domestic (Columba livia domestica) and wild (Columba livia livia) pigeons in NIĞDE. Turkey Bull. Vet. Last. Palawy, 52: 551-554.
- [30]. Sawada, I.; Molan, A.L.; and Saeed, I.S. 1990. Further studies on avian cestodes in Iraq Jpn. J. Parasitol. 39:36-41.
- [31]. Senlik B.; Gulegen E.; and Akyol V. 2005.Prevalence and intensity of Haemoproteus columbae in domestic pigeons. Indian Vet. J. 82: 998-9.

Investigation study of some parasites infected domestic pigeon (Columba livia domestica)in Al-

- Soulsby EJL. Helminths, Arthropods and Protozoa of Domesticated Animals. 7 th ed. London: Bailliere Tindall 1986.
- [32]. [33]. Tasca T.; Carli G.A.; and de Carli G.A. 1999. Prevalence of Trichomonas gallinae from the upper digestive tract of the common pigeon, Columba livia in the Southern Brazilian State, Rio Grande do Sul. ParasitologDia. 23: 42-3.
- Vazquez, B.; Esperon, F.; Neves ,E.; Lopez, J.; Ballesteros ,C. ; and Munoz,V. M J. 2010 Screening for several potential pathogens in feral pigeons (Columba livia) in Madrid. Acta Veterinaria Scandinavica 2010, 52:45-50. [34].
- Weber, W. J. 1979. Health Hazards from Pigeons, Starlings and English Sparrows. Thomson Publ., Fresno, CA. 138 pp.
- [36]. Zangana, M.F.1982. Study on the Parasites of Domestic Pigeon Columba Livia domestica in Nineveh and Some Area of Erbil and Dohuk Provinces. M.Sc. Thesis ,Mosul University ,Iraq.