## **Clinical study of Schwannomas of extremities**

Dr.S.Sirisha M.S,M.Ch, Assistant professor plastic surgery, Srivenkateswara medical college, Tirupati

Dr.G.Raveendra Reddy M.S,M.Ch, professor & HOD plastic surgery, Srivenkateswara medical college, Tirupati

Dr.V.Ravisankar, M.D, Associate professor Anaesthesiology, Srivenkateswara medical college, Tirupati

Corresponding Author- Dr.S.Sirisha

**AIMS & OBJECTIVES-** BENIGN SCHWANNOMAS ARE the most common tumour of peripheral nerve. we present our experience in operative management of schwannomas involving extremities and analyse results of treatment.

**MATERIALS AND METHODS**- This study involved 10 cases of schwanommas of extremities admitted in Srivenkateswara medical college, Tirupati, over a period of 3 yrs (2015-2019). Criteria for inclusion is the presence of schwanommas of extremity confirmed by imaging. Assessment was done by assessing functional and cosmetic appearance of the patients. Results: There were five males and six females with a mean age of 37.6 (range: 17–62) years. 7 tumours originated from major peripheral nerves and 3 involved digital nerve branches.2 cases of schwanomma diagnosed in lower extremities involving sciatic nerve. In upper limb, 1 case involved ulnar nerve, 2 median nerve at forearm, 5 involving digital nerves. No recurrences were observed during the follow-up period. No motor and sensory deficits were observed .improvement in pain , paraesthesia, sensory and motor symptoms was seen. All cases were planned under regional Anesthesia.

**CONCLUSION**- Schwannomas involve peripheral nerves, most commonly ulnar , median and sciatic nerves. Compression neuropathy causing pain , paraesthesia, sensory and motor symptoms are indications for surgery. Excision of schwanommas with meticulous dissection alleviates symptoms with low risk of new postoperative neurological deficits.

**Keywords:** Neurilemmoma; neuroma; perineural fibroblastoma; peripheral nerve; schwannomas; Regional Anesthesia.

Date of Submission: 14-06-2022

Date of Acceptance: 29-06-2022

--------

## I. Introduction:

Schwannomas / neurilemmas was first described by Verocoy in 1908 (1).schwanommas are beningn peripheral tumours(2,3).they usually occur in the third to fifth decades of life, with no racial and gender differences.(2,4).It arises from schwan cells ,although rare, is the most common slow growing, localized, encapsulated benign tumour of the peripheral nerve sheath, comprising 5% of all soft tissue tumours.they most commonly occur on the head and neck, followed by the trunk , and then upper limb and lowerlimbs.(5-11) .schwanommas located in the upper extremity account for 12 to 19 % and in the lower extremity 13,5 to 17.5% of all cases,(8).in the upper extremity the schwanommas are are mostly located on its volar surface (2,12,13,14).The most affected nerves are the ulnar and median nerves in the upper limbs and in lower limbs ,it is found in association with either sciatic nerve (1%) or the posterior tibial nerve.(1,15-17).

They are composed of almost entirely of Schwann cells.(12,18). the tumours are well encapsulated ,with slow growing, non infiltrating pattern causing mass displacement of nerve fascicles.(19,20).Clinical symptoms that develop over time are mainly due to compression of nerve fascicles(12,20).it may persist as painless edema for years before other symptoms such as pain, paresthesia ,hyposthesia, and motor defecit arise due to compression of adjacent structures and absence distensibility of the local tissue (6,11,21-23).On Physical examination, the mass is painful at pressure and movable in transverse axis, but not longitudinally to the limb;the tumour percussion induce painful paraesthesia in the nerve area,positive Tinels sign.(6,22)

MRI is the preferred imaging technique in the diagnosis of tumours of peripheral nervous schwannomas. On imaging scans, it presents as a well defined mass, usually fusiform in shape located within the nerve ,ispintense to surrounding muscles on T 1- weighted images, and hyperintense on T2 –weighted images(24,25).neurogenic tumours usually show signal enhancement after intravenous administration of contrast medium(24).Immunohistochemical analysis is useful in differential diagnosis of peripheral nerve

tumours. It is performed with the use of monoclonal antibodies against proteins: S-100 , CD 31 , CD 34, and GFAP((18)

Two types of tissue can be distinguished under microscopy:Antoni-A and Antoni –B.Type A areas are highly cellular and composed of closely packed spindle cells which form a palisade and produce Verocay bodies.Antonia type B areas are composed of loosely arranged Schwann cells in a mucinous –like matrix().one area is usually predominant over the other in every tumour.other rare variants of schwannoma:cellular , ancient , epitheloid ,melanotic and plexiform.()

Treatment of choice for schwanommas is microsurgical resection(13,14,5,9,20) with aims to remove the tumour and preserve nerve function. Surgery is indicated in symptomatic cases.

### II. Patients & Methods:

The study was conducted at department of plastic surgery, SriVenkateswara medical college, TIRUPATI between 2015 -2020.the study includes 10 cases of schwannomas of extremities of both sexes with mean age of . The inclusion criteria were upper and lower limb tumours ,evaluated by physical examination,ultrasound and MRI.The treatment of choice was complete tumour excision using microsurgical technique.

The patients were examined in respect to their complaints like pain, swelling, duration of the complaint, presence of Hofman tinel signs, presence of any sensory or motor deficits of invoved extremity. The swelling was INVESTIGSTED BY ULTRASOUND EXAMINATION OF THE SWELLING AND MRI of the swelling was done in all cases.

All cases operated under regional Anesthesia.

#### III. Results:

A total of 10 cases of schwanommas involving extremities were operated in our study. Out of 10 patients, 6 were male patients and 4 were female patients. The ages ranged between 25 yr to 50 yrs, the mean age being 36 years.2 cases had schwanomma involving median nerve at distal forearm, 1 case invoving ulnar nerve at the cubital tunnel, 1 at the radial groove of arm, 4 cases invoving digital nerves in palm, out of which 3 cases invoved digital nerve branches of median nerve distribution, 1 case involve ulnar digital nerve. In lower limb,2 cases were involving sciatic nerve. All cases operated under regional anesthesia In all cases, exploration and ennucleation of the tumor was done under loupe magnification, except in 1 case which involve schwanomma were enucleated. In 1 case of schwannoma involving median nerve at distal forearm, which was explored outside was referred to plastic surgery department anticipating nerve injury, which was reexplored and tumor enucleated. The size of the tumors ranged between 0.2 cm to 4 cm.All the specimens were sent for histopathology examination a nd confirmed.postoperative followup was good. Suture removal was done on day 14. All patients regained their normal sensory and motor power after 1 month and resumed their normal activities.

case	age	sex	Duration	symptoms	Tinels	Previous	Site of	Size	Post op
			of symptoms		sign	surgery	schwanomma		recovery
1	25	F	2YEARS	PAIN,SWELLING,paresthesia of medial 3 fingers	+	YES	FOREARM	3X2CM	good
2	30	М	1.5 YR	PAIN	+	-	RT PALM	1.2X1CM	good
3	55	F	8 MONTHS	SWELLING, PAIN	+	-	RT THIGH	3.5x2.5CM	good
4	26	М		Swelling,pain,	+		RT PALM	1.2X1 CM	good
5	28	F	2 YR	SWELLING, PAIN	+	-	LT THIGH	4X3 CM	good
6	30	m	6 months	Swelling, pain, weakness of hand	+		Rt forearm	1x1 cm	Transient hyposthesia
7	40	М	1 YR	PAIN ,SWELLING,paresthesia of middle finger	+	-	Left palm	0.8cmx0.6 cm	recovered
8	50	F	8 MONTHS	swellingRIGHT POSTERIOR ASPECT ARM, pain	+	-	RT ARM	1X1CM	good
9	42	m	6 months	Swelling, pain, paresthesia of thumb, index finger	+		Rt palm	0.6x0.3 cm	Transient paraesthesia
10	34	F	3 months	Swelling, pain, paresthesia of little finger	+		Lt palm	o.2x0.2 cm	Transient paraeshesia

# 1.PATIENT DEMOGRAPHIC DATA AND CLINICAL RESULTS OF 10 CASES TREATED SURGICALLY FOR PERIPHERAL NERVE SCHWANNOMAS:

2.Location of schwannomas :

Nerve involved	No. of cases
Median nerve	2
Ulnar	1
Radial nerve	1
Digital nerve	4(3median nerve, 1
	ulnar nerve)
Sciatic nerve	2

Regarding postoperative complications, 1 patient had transient hyposthesia ,and 2 patients had paresthesia.No motor deficit was observed in the patient postoperatively. In total 3 cases(30%) had postoperative complication, which were transient and after 6 months none had any sensitivity changes. No recurrence of cases seen.

Case 1

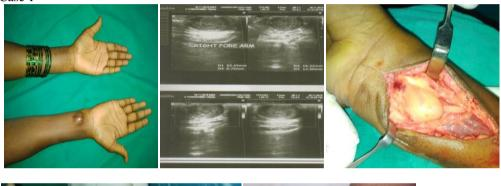

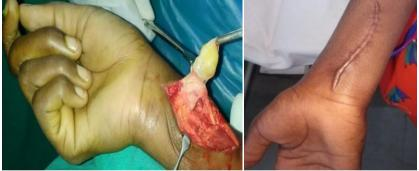

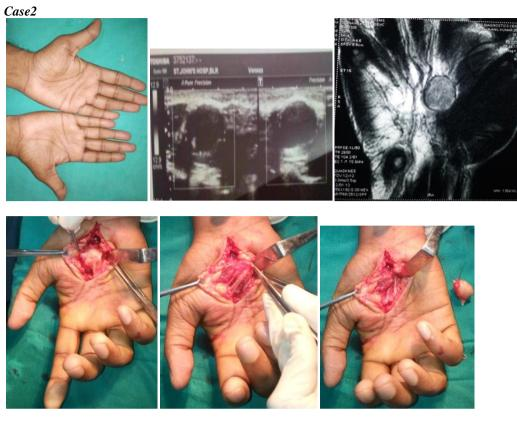

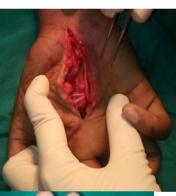

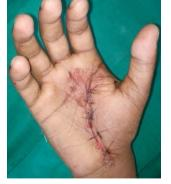

DOI: 10.9790/0853-2106085258

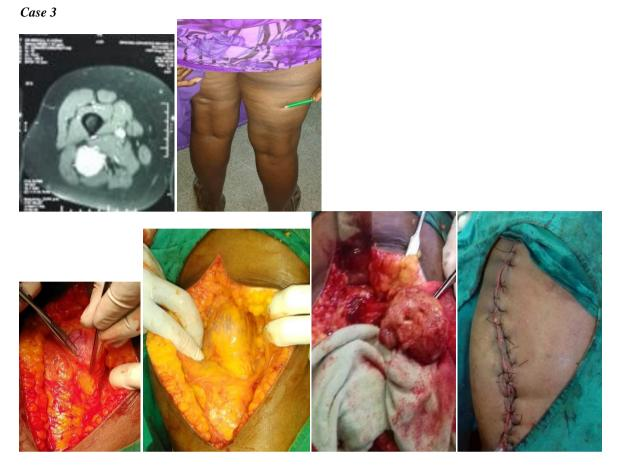

Case 4

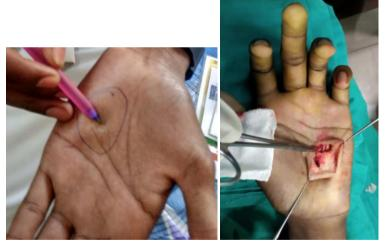

Case 5

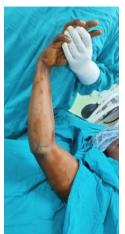

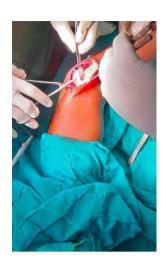

## IV. Discussion:

Schwannomas or neurilemmomas are tumours of Schwann cells on the peripheral nerves. Usually being encapsulated and benign in nature, (26), they rarely metastise. Schwanommas are commonly solitary, multiple schwannomas are seen in schwannomatosis, neurofibromatosis type 1 & type 2(27). Capsule of schwannoma consists of perineurium and deepest layers of epineurium(27) which permits surgeons to resect tumour without damaging the nerve fibres. Uncommonly, plexiform subtypte of schwannomas may invade neural bundles, making excision more difficult than expected. (28)

Schwannomas account for most common tumour of peripheral nerves accounting 5% incidence in adult population(26), affecting ages between 20 and 50 years and I our series mean age was 36 years and most commonly in head and neck region followed by flexor surfaces of upper and lower limbs(29). The most affected nerves are the ulnar and median nerves in the upper limbs, and sciatic and posterior tibial nerves(1,14-15)

Schwannomas present as painful small lumps along the course of peripheral nerves. They rarely reach large size, especially in confined areas, such as hands & feet. A positive tinels sign is an important finding due to nerve compression and they appear as a hypoechoic encapsulated mass on ultrasound(26). The classic schwannoma triad comprises the presence of tumour, positive Tinels sign, and mobility in the transverse axis of the limb. Clinical picture also include pain, paresthesia, hyposthesia and motor deficit.(7,10,23)Continuity with a nerve on ultrasound is a positive finding for a schwannoma & helps to distinguish from a neurofibroma.(29). A classic image for a schwannoma on T1- weighted MRI sequences is an isointense or mildly hypointense solid mass, whereas they are seen as marked hyperintense masses in T2 weighted MRI sequences.(30).

In our series, 10 cases of schwannomas were found, 8 of which involved upper limb( 80%), and 2 on the lower limb( 20%). There was predominance of upper limbs over the lower limbs. Females & maleswere equally affected. The mean age was 36 years all patients had palpable mass, positive Tinels sign and 3 patients had sensory disturbances and 1 patient had motor disturbance.

Large or symptomatic tumours require excision which despite a favourable prognosis commonly presents temporary postoperative complications, such as sensory and /or motor disorders.(9,10).It is extremely important to inform patients of the risks during the procedure.(7).In our study there were only sensory complications, comprising 30 % cases which was transient with complete recovery. In our study ,there was no recurrence.

## V. Conclusion:

Schwanommas located in extremities arise predominantly from major peripheral nerves median nerve, sciatic nerve in our series.Compressive neuropathy caused by gradual tumor growth warrants surgical intervention.With meticulous dissection under loupe magnification , most of the schwannomas can be enucleated safely with very low risk of new permanent postoperative neurological deficits & benefits patient from being symptom free with complete recovery with no recurrence.

### **Bibiliography:**

- [1]. Gosk J, Gutkowska O,Urban M,Wnukiewicz W, Reichert P,Ziokpwski P.Results of surgical treatment of schwanommas arising from extremities.Biomed Res Int 2015;2015:547926
- [2]. Gosk J.,Zimmer K.,Rutowski R .Peripheral nerve tumours- diagnostic and therapeutical basics.Folia Neuropathologica.2004;42(1):31-35.
- [3]. Zhou J ., Man X.Y., Zheng M., Cai S.Q.Multiple plexiform schwanomma of a finger. Eueropean Joural of Dermatology. 2012;22(1):149-150:10.1684/ejd.2011.1609.

- [4]. Pilavaki M., Chourmouzi D., Kiziridou A., Skordalaki A., Zaarampoukas T., Drevelengas A.Imaging of peripheral nerve sheath tumours with pathologic correlation :pictorial review.European Journal of Radiology.2004;52(3):229-239.doi:10.1016/j.ejrad.2003.12.001.
- [5]. Kim SM, Seo sw,Lee JY, Sung KS.Surgical outcome of schwannomas arising from major peripheral nerves in lower limb.Int Orthop ;2012;36(08):1721-1725.
- Knight DMA,Birch R,Pringle J.Benign solitary schwannomas: A REVIEW OF 234 Cases.J Bone Joint Surg Br 2007;89(03)382-387.
- [7]. Jonathan CK,Fu-Keung IP, Tak-Chuen W, et al.Neurilemmomas of the hand:a review of the clinical presentation, surgical outcome, and potential risk factors.J Orthop 2017;22(01):48-51.
- [8]. Kransdorf MJ.Benign soft –tissue tumours ina a large referral population: distribution of specific diagnoses by age ,sex and location.AJR Am J Roentgenol 1995;164(02):395-402.
- [9]. Ozdemir O, Ozsoy MH, Kurt C, Couskunol E, Calli I.Schwannomas of the hand and wrist:long term results and review of the literature .J Orthop Surg (HongKong)2005;13(03):267-272.
- [10]. Park MJ, Seo KN, Kang HJ.Neurological deficit after surgical ennucleation pf schwanommas of the upper limb.J Bone Surg Br 2009;91(11):1482-1486
- [11]. Rammohan R,Gupta P, Maini L, Gautam VK.Neeurilemmoma of median nerve.J Clin Orthop Trauma 2014;5(01):33-37.
- [12]. Rosnberg A.E., Dick H.M., Bottle M.J.Operative Nerve Repair and Reconstruction. Vol. 2. Philadelphia, Pa, USA: JB Lippincot company;1991.Benign and malignant tumours of peripheral nerve;pp 1587-1619.
- [13]. Adani R, Baccarani A, Guidi E, Tarallo L .Schwannomas of the upper extremity: diagnosis and treatment .Chir Organi Mov 2008;92:85-88.
- [14]. KEHOE N.J.S., Reid R.P., Semple J.C.Solitarybenign peripheral nerve tumours. The journal of Bone & Joint SurgeryB.1995;77(3):497-500.
- [15]. Gosk J , Gutkowska O ,Mazurek P,Koszewicz M, Ziołkowski P.Peripheral nerve tumours : 30-year experience in the surgical treatment.Neurosurg Rev 2015;38(03):511-520
- [16]. Ahmed AR ,Watanabe H, Aoki J ,Shinozaki T,Takagishi K.Schwannoma of the extremities: the role of PET in preoperative planning.Eur J Nucl Med 2001;28(10):1541-1551.
- [17]. Omezzine SJ, Zaara B, Ben Alim, Abid F, Sassi N, Hamza HA. A rare cause of non discal sciatica :schwannoma of the sciatic nerve.Orthop Traumatol Surg Res 2009;05(07):543-546.
- [18]. Peksa R., Izycka –Swieszewska E., Rzepko R., Szurowska E., Osloniaki nerwowe osrodkowe I obwodowe-badania morfologiczne, immunohistochemiciczne i analiza naczyniowa. Annales Academiae Medicae Gedanensis. 2008;38:71-78.
- [19]. Rockwell G.M., Thoma A., Salama S.Schwannoma of the hand and wrist.Plastic and Reconstructive Surgery 2003;111(3):1227-1232.
- [20]. Jerzy G., Roman R., Jerzy R. Periheral nerve tumours in own material. Folia Neuropathologica. 2004;42(4):203-207.
- [21]. Sandberg K, Nilsson J, Soe Nielsen N, Dahlin LB. Tumours of peripheral nerves in the upper extremity :a 22- year epidemiological study.Scand J Plast Reconstr Surg Hand Surg 2009;43(01):43-49
- [22]. Sa A, Azevedo LN,Cunha L.Schwannoma do membro superior :analise retrospective de 17 casos.Acta Med Port 2016;29(09):519-524.
- [23]. Levi AD, Ross AL, Cuartas E, Qadir R, Temple HT. The surgical management of symptomatic peripheral nerve sheath tumours .Neurosurgery 2010;66(04):833-840.
- [24]. Ergun T., Lakadamyali H., Derincek A., Tarhan N.C., Ozturk A.Magnetic resonance imaging in the visualization of the benign tumours and tumour-like lesions of hand and wrist .Current Problems in Diagonostic Radiology.2010;39(1):1-16.DOI:10.1067/j.cpradiol.2009.01.002
- [25]. Villanova J.C., Woertler K., Narvaez J.A., et al. Soft –tissue tumour update :MR imaging features according to WHO Classifiaction.European Radiology .2007;17(1):125-138.
- [26]. Sando IC, Ono S, Chung KC. Schwannoma of the hand in an infant: case report. J Hand Surg Am. 2012 Oct; 37:2007-2011.
- [27]. Anghel A,Tudose I,Terzea D,Raducu L,Sinescu RD.Unusual median nerve schwannoma :a case presentation.Rom JMorphol Embryol.2014;55:159-164.
- [28]. Birch R, Bonney G, Wynn Parry CB. The peripheral nervous system and neoplastic disease. In:Birch R, Bonney G, Wynn Parry CB, eds. In:Surgical Disorders of the peripheral nerves. Edinburg: Churchill Livingstone: 1988:335-372.
- [29]. Vlychou M, Dailiana ZH. Ancient schwannoma of the hand.J Hand Surg Am.2011 Dec,36:2030-2033.o
- [30]. Kuo YL, Chiu HY, Yao WJ, Shieh SJ. Ultrasound forschwannoma in the upper extremity. J Hand Surg Eur Vol. 2009 Oct; 34:697-698.
- [31]. Nguyen V, Choi J.Davis KW.Imaging of wrist masses.Curr Probl Diagn Radiol.2004 Jul-Aug:33:147-160.

Dr.S.Sirisha, et. al. "Clinical study of Schwannomas of extremities." IOSR Journal of Dental and Medical	
Sciences (IOSR-JDMS), 21(06), 2022, pp. 52-58.	
!	