# Dermoid Cyst in the Posterior Cerebral Fossa Associed to the Basilar Impression, Case Report

K.BOUAITA, Z.ABDELLAOUI - N.BAZ - A.MELIANI

Neurosurgery Department, cherchell hospital

## Abstract :

**BACKGROUND**: Basilar impression is a rare clinical condition characterized by upward protrusion of the odontoid process into the intracranial space, leading to bulbomedullary compression. decompression is indicated with or without posterior fixation.

Klippel-Feil syndrome (KFS) is characterized by specific congenital anomalies of segmentation of the cervical spine.

On the other hand, dermoid cyst is a rare entity accounting for 0.04–0.7% (1-2-3) of all intracranial tumours and the most common location is in the posterior fossa, at or near the midline.

We present a rare case that associate a basilar impression, Klippel Feil syndrome and dermoid cyst in the posterior cerebral fossa.

**CASE DESCRIPTION**: A 16 -year-old woman presented with HIC syndrome

Findings on magnetic resonance imaging revealed hydrocephalus and cranial settling with the

odontoid indenting the ventral medulla with posterior compression.

Computed tomography demonstrated the presence of basilar invagination with Kippel -Fiel syndrome.

The patiente underwent a surgery with the setting of DVP in the first place than decompression with posterior fixation and dermoid cyst excision in the second place.

**CONCLUSION**: In this case, dermoid cyst of the posterior cerebral fossa is associated with dermal sinus and hydrocephalus, Klippel Feil syndrome and impression basilaire.

The therapeutic management include a ventriculopéritoneal shun, decompression with posterior fixation and dermoid cyst excision.

Key words: a case report, dermoïde cyst, posterior fossa, dermal sinus. Klippel–Feil syndrome, basilar impre

Date of Submission: 15-03-2022

\_\_\_\_\_ Date of Acceptance: 29-03-2022 

#### I. Introduction:

Dermoid tumour is a rare entity, accounting for 0.04–0.7% of all primary intracranial tumours (1-2-3) .Embryologically, it is derived from ectopic inclusion of epithelial cells during neural tube closure and it may be associated with various dysraphic disorders such as dermal sinus, myelomeningocele, and Klippel-Feil syndrome (KFS) as a consequence of a somite segmentation failure (4-5-6-7). The coexistence of dermoid tumour located within the posterior fossa and KFS is extremely (4-6-8-9-10). In this report, a review of cases with KFS in association with posterior cranial fossa dermoid tumour, illustrated by a recently admitted patient is reported, with special attention to the clinical and anatomical features of this rare combination of anomalies.

#### **Case Report :** II.

This 16-year-old woman presented with a sudden headache followed by nausea and vomiting. On examination at admission her Glasgow Scale was 15 points with cerebellar syndrome was found. The patiente had a short neck with a low hairline implantation and restricted neck motion. Fourth weeks before admission started with a mild headache and neck pain.

Magnetic resonance imaging (MRI) showed an hydrocephalus due to a tumor located in the midline of the posterior fossa and placed dorsally to the fourth ventricle(Figure 1A-1B).

Emergent computed tomographic (CT) scan showed an absence of fusion of the anterior arch of C1 and agenesis of the posterior arch of C1.(Figure 2).

Cervical MRI disclosed no abnormalities in the spinal cord or in the soft tissues (Figure 3).

A DVP was inserted just after admission.

Surgical management of basilar impression was done by decompression with posterior fixation (Occipital-C2-C3) with excision of the dermaoid cyst (Figure 4). A very rudimentary dermal sinus was discovered in the skin reaching the duramater through a small midline hole in the occipital bone. A well encapsulated intradural lesion was found the tumor was totally removed. Pathological examination confirrmed the diagnosis of dermoid cyst and dermoid tract. The postoperative course of the patient was uneventful and 2 months after surgery she remains free of symptoms.

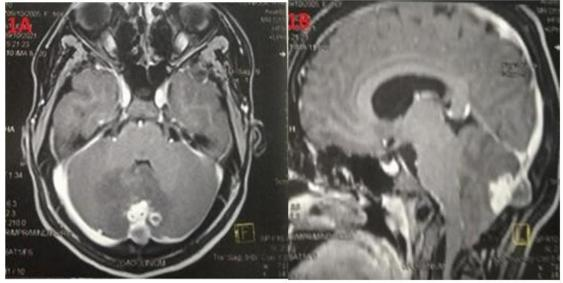

*Fig1A* : T1-weighted axial MR images *Figure 1B* : T1-weighted sagittal MR image showing an intra axial expansive process of the inferior vermis, arnold chiari malformation type 1, medial cerebrospinal dermoid cyst and median occipital bone opening without fluid sac or nerve herniation.

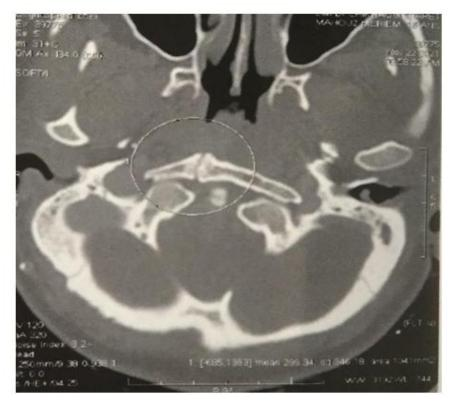

Fig 2 : computed tomographic (CT) scan showed an absence of fusion of the anterior arch of C1.

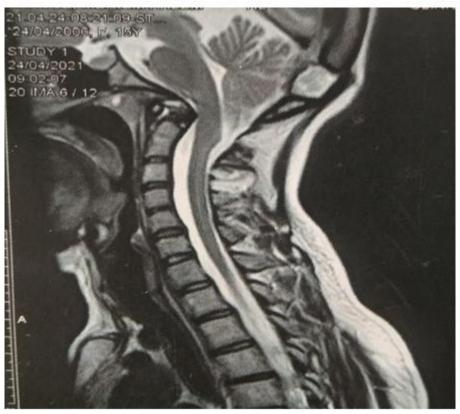

*Fig3* : T2-weighted sagittal MR images showed a fusion of C2-C3, dermoid cyst, dermal sinus ans arnold chiari malformation type 1 witn no abnormalities in the spinal cord .

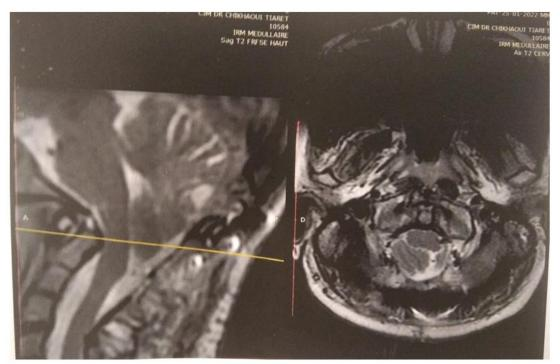

Fig 4: post operative T2-weighted axial MR images and T2-weighted sagittal MR image of the same patient.

# III. Discussion:

The intracranial dermoid cyst arises from ectoderm, probably derived from cell nest included during the closure of neural tube. The cyst wall is lined with stratified squamus epithelium and mixed appendages of ectodemal origin including sebaceous gland, sweat gland, and hair follicles (11-12). The cyst content is mixture

of decomposed epithelial cells containing keratin, glandular secretion, lipid metabolites, and cholesterol. Rarely dental enamels are also observed [6]. Dermoid cysts are found in supratentorial and infratentorial compartment and within the spinal canal (13). The commonest location of intracranial dermoid cyst is posterior fossa.

Intracranial dermoid cyst can be associated with complete or incomplete sinus tract, usually ending in an intracranial location of dermoid (12).

Kippel- Feil syndrome may be associated with craniovertebral junction anomaly, 52 % cases of Kippel-Fiel syndrome had classical triad of short neck, low hairline, and limitation of neck movements. However, the association with posterior fossa dermoid is rare. (14-15)

Many hypotheses are postulated for association of Kippel-Feil syndrome and cranio- verteberal junction anomaly with posterior fossa dermoid.

Gardner postulated Kippel-Feil deformity production is associated with neural and skeletal abnormalities, are produced due to distortion of somites by over distension of the neural tube. The failure of segmentation of cervical sclerotome can produce altered tissue tension at the cranio-vertebral junction region. These promote entrapment of dermal tissue, which give rise to posterior fossa dermoid, which may have associated dermal sinus (16). Castillo et al. (18) postulated abnormal migration of neural crest might play a role in constellation of associated pathology.

A cranial computed tomography may show associated bone defect, intracranial dermoid or other associated defects. The posterior fossa dermoid cyst should be differentiated from another cystic lesion of posterior cranial fossa including cerebellar abscess. An early defect with few differentiated cells leads to development of dermoid(17).

These are hypodense due to cholesterol and keratin of epithelial cells, having well defined hypodense margin with a slight post contrast peripheral enhancement produced bycapsule nad inflamed pericapsular area.

### IV. Conclusion:

Here, we report a case of a patient with complex craniocervical malformation accompanied by posterior cranial fossa dermoid cyst.

Full evaluation is needed before surgery as well as careful management .

An early diagnosis and an appropriate surgery to prevent complications such as neural compression should be the goal.

### **Reference :**

- GUIDETTI B, GAGLIARDI FM. Epidermoid and dermoid cysts: clinical evaluation and late surgical results. J Neurosurg 1977; 47: 12-18.
- [2]. LUNARDI P, MISSORI P, GALIARDI FM, FORTUNA A. Dermoid cyst of the posterior fossa in children: report of nine cases. Surg Neurol 1990; 34: 39-42.
- [3]. YASARGIL MG, ABERNATHEY CD, SARIOGLU AC. Microneurosurgical treatment of intracranialdermoid and epidermoid cyst. Neurosurgery. 1989; 24: 561-567.
- [4]. Aksoy FG, Aksoy OG, Gomori JM (2001) Klippel–Feil syndrome in association with posterior fossa suboccipital dermoid cyst. Eur Radiol 11:142–144
- [5]. González-Darder JM, Feliu-Tatay R, Pesudo-Martínez JV, Vera-Román JM (2002) Klippel–Feil syndrome associated with posterior fossa dermoid cyst. Case report. Neurol Res 24:501–504
- [6]. Hinojosa M, Tatagiba M, Harada K, Samii M (2001) Dermoid cyst in the posterior fossa accompanied by Klippel–Feil syndrome. Childs Nerv Syst 17:97–100
- Sharma MS, Sharma BS, Yadav A, Khosla VK (2001) Posterior fossa dermoid in association with Klippel–Feil syndrome: a short report. Neurol India 49:210–212
- [8]. Chandra PS, Gupta A, Mishra NK, Mehta VS (2005) Association of craniovertebral and upper cervical anomalies with dermoid and epidermoid cysts: report of four cases. Neurosurgery 56:E1155
- [9]. Muzumdar D, Goel A (2001) Posterior cranial fossa dermoid in association with craniovertebral and cervical spinal anomaly: report of two cases. Pediatr Neurosurg 35:158–161
- [10]. Pai VV, Lowe LH, Castillo M, Huang BY, Shao L (2007) Posterior fossa dermoid cysts in association with Klippel–Feil syndrome: report of three cases. AJNR Am J Neuroradiol 28:1926–1928
- [11]. Dickey W, Hawkins SA, Kirkpatrick DH, McKinstry CS, Gray WJ (1991) Posterior fossa dermoid cysts and the Klippel-Feil syndrome. J Neurol Neurosurg Psychiatry 54: 1016-1017.
- [12]. Schijman E, Monges J, Cragnaz R (1986) Congenital dermal sinuses, dermoid and epidermoid cysts of the posterior fossa. Childs Nerv Syst 2: 83-89
- [13]. Lunardi P, Missori P (1991) Supratentorial dermoid cysts. J Neurosurg 75: 262-266
- [14]. Oursin C, Wetzel SG, Lyrer P, Bächli H, Stock KW (1999) Ruptured intracranial dermoid cyst. J Neurosurg Sci 43: 217-220.
- [15]. Whittle IR, Besser M (1983) Congenital neural abnormalities presenting with mirror movements in a patient with Kippel-Feil syndrome, Case report. J Neurosurg 59; 891-894.
- [16]. Gardner WJ (1979) Klippel-Feil syndrome, iniencephalus, anencephalus, hindbrain hernia and mirror movements: overdistention of the neural tube. Childs Brain 5: 361- 379
- [17]. Schijman E, Monges J, Cragnaz R (1986) Congenital dermal sinuses, dermoid and epidermoid cysts of the posterior fossa. Childs Nerv Syst 2: 83-89
- [18]. Castillo M, Scatliff JH (1998) Association of posterior fossa dermoid cyst and KippelFeil syndrome (Comment to letter). Am j Neuroradiol 19: 196