Intra Oral Beningn Mixed Tumor of Hard Palate: A Case Report

Dr. Avinassh Tippani¹ M.S (Gen), DNB-Surgical Oncology-NIMS,

PDCC Surgical Gastroenterology-SVIMS,

FIAGES, EFIAGES, FMAS, FAIS

Ex-Asst.Prof, General Surgery, PIMS.

Reg.no.46869.

Dr. Bachu Brahmani²_{Pharm.D, Ex.Asst Prof-BIPS.}

¹(Sai shree hospitals cancer and surgical gastro centre, Warangal, 506002) ²(Sai shree hospitals cancer and surgical gastro centre, Warangal, 506002)

Abstract:

Background: Pleomorphic Adenoma (PA) is a most common benign mixed tumor (50%) of major and minor salivary gland, comprising of myoepithelial and epithelial cells origin with various morphological patterns, demarcated from surrounding tissues by fibrous capsule. 40 to 70% of minor salivary gland tumors are PA's. The formation is seen in superficial lobe of lower pole of salivary gland (paratoid gland), the most common intra oral site is palate followed by upper lip and buccal mucosa. We report a patient with soft tissue swelling who is diagnosed as palate pleomorpic adenoma.

Keywords: Minor salivary glands, Pleomorphic Adenoma, Mixed tumor, Enchondroma, Palate Pleomorphic Adenoma

Date of Submission: 25-08-2021	Data of Assentance: 00 00 2021
Date of Submission: 23-08-2021	Date of Acceptance: 09-09-2021

I. Introduction

Salivary gland tumors account for lessthan 3% of the head and neck tumors. Among all salivary glands Pleomorphic Adenomas (PA) are most common benign mixed tumor (50%) of major and minor salivary gland, comprising of myoepithelial and epithelial cells origin hence called mixed tumor with various morphological patterns, demarcated from surrounding tissues by fibrous capsule ^[1-6]. The parotid gland accounts for maximum of 85% of PA's, where as sub mandibular gland and the intra oral minor salivary glands accounts for 8% and 7% respectively. They rarely rise from the minor salivary glands localized in the hard palate (42.63%), followed by the lip (10%), buccal mucosa (5.5%), retromolar area (0.7%) and the floor of the mouth PA occur at all ages, the commonly affected age groups are the 5th and 6th decade; women are more affected than men ^[7-16].

Pleomorphic adenoma appears as a firm painless mass that doesnot cause ulceration of the normal appearing and adjacent mucosa. The mass is generally mobile in soft tissue regions but not in the hard pal;ate region. The lack of well defined capsule is noted in the beningn mixed tumors located in the palate. The invasion of the lesion in peristoeum or bone is noted in this condition and out of which 25% of beningn missed tumors can undergo malignant transformation ^[17-19]. The treatment of choice for pleomorphic adenoma should be wide local excision with the removal of periosteum oe bone if they are involved. Simple enucleation of tumor leaves pseudo pod like microscopic extensions which may lead to high recurrence rate and should be avoided ^[20]. We report a case of beningn pleomorphic adenoma of the palate in a 34years male patient.

II. Case Summary

A 34 year old male patient reported to the outpatient department with chief complaints of painless ulceration at soft tissue and swelling in the oral palatal region since 4years. On examination the overlying mucosa was intact but bulging at places. It was ulcerated, non tender, firm and immovable at underlying region measuring 3.5×1.5 cm. Biopsy was not performed in this patient because there was bleeding at soft tissue and necrotic. Fine needle aspiration cytology reports suggested Pleomorphic Adenoma of minor salivary gland.

CT scan of neck (plain and contrast) revealed well defined isodense lesion along left posteriolateral of hard palate and adjacent soft palate. Lesion extending upto midline, exphyotic into oral cavity causing compression of tongue. Lesion measures approximately $3.7 \times 2.4 \times 2.2$ cm. CT scan of Para Nasal Sinuses revealed normal.

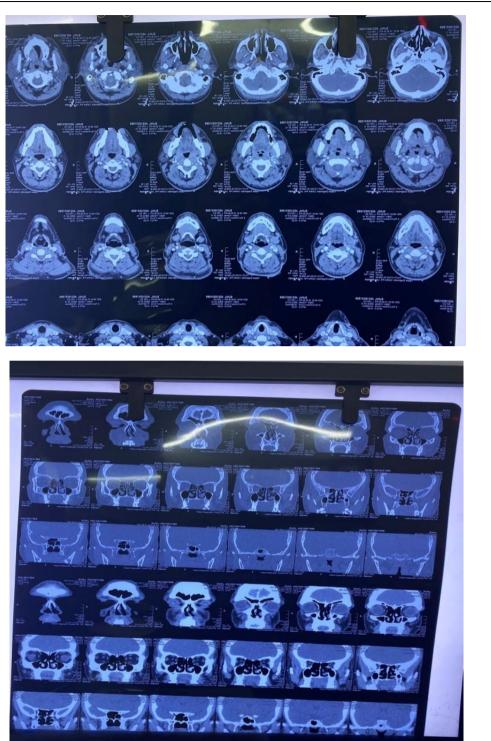

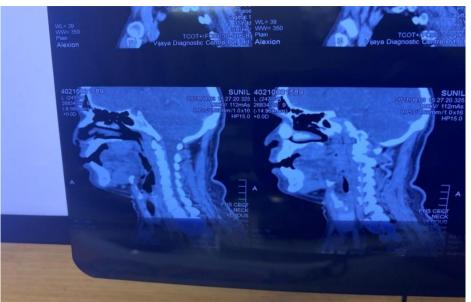

Fig 1,2,3 showing CT scan of head and neck, CT scan of PARA Nasal Sinuses

Histopathological investigations were done. On gross examination soft tissue measuring $3.5 \times 3.5 \times 1.5$ cm with mucosal ulceration of size measuring 1×1 cm. The surface is irregular grey brown mass.

Microscopic examination shows tumor mass well encapsulated with very small areas of ductal componentforming inner layer of cysts and tubules. Myoepithelial cells are seen scattered in the stroma which is chondromyxoid. Margins shows minor salivary gland tumor.

The patient was admitted and operated upon, under general anaesthia. Wide local excision and flap reconstruction was done. There was no complication post operatively and the raw area healed with in 1 month.

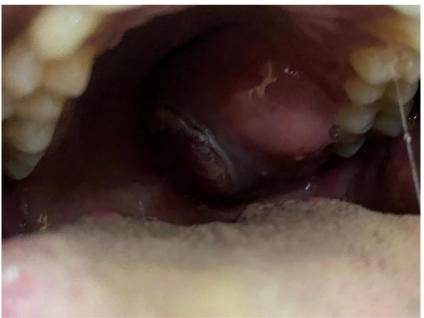

Fig.4 showing swelling on left side in intra oral cavity before surgery.

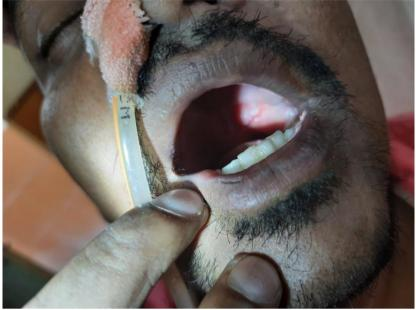

Fig.5 showing healing tissue after surgery

III. Conclusion

Pleomorphic adenomas of palate are rare salivary gland tumor, which is challenging for pathologist, radiologist and surgeon because of its diverse histopathological and topographical property. The diagnostic investigations with FNAC and radiological investigations are necessary due to higher risk of malignancy in minor salivary glands as compared to tumors of major salivary glands. For accurate histopathological diagnosis, excisional biopsy is a mandatory. PA generally doesn't recur after adequate surgical wide excision. Long term followup of the patient is necessary as the chances of recurrence exist.

References

- [1]. [2].
- Luna MA, Batsakis JG, El-Naggar AK. Salivary gland tumors in children. Ann Otol Rhinol Laryngol 1991; 100:869–71. Clauser, Luigi MD, DMD, PhD*; Mandrioli, Stefano MD*; Dallera, Vittorio MD*; Sarti, Elisabetta MD*; Galiè, Manilio MD, DMD*; Cavazzini, Luigi MD† Pleomorphic Adenoma of the Palate, Journal of Craniofacial Surgery: November 2004 Volume 15 Issue 6 p 1026-1029
- [3]. [4]. [5].
- Adenoma of the Palate, Journal of Craniofacial Surgery: November 2004 Volume 15 I ssue 6 p 1026-1029 Byakodi S, Charanthimath S, Hiremath S, Kashalika JJ. Pleomorphic adenoma of palate: a case report. In J Dent Case Reports. 2011; 1: 36-40. Zemmouri Yousra et al. Pleomorphic adenoma of the palate: At a case report. Pan African Medical Journal. 2021; 38:146. Sharma Y, Maria A, Chhabria A. Pleomorphic adenoma of the palate. Natl J Maxillofac Surg 2011; 2:169-71. Shafer, Hine, Levy. Shafer's Textbook of Oral Pathology: 4th ed. Japan, W.B. Saunders Co. 1983. Suen JY, Synderman NL. Benign neoplasms of the salivary glands. In: Cummings CW, Fredrickson JM, Harker LA, Krause CJ, Schuller DE eds., Otolaryngology-Head and Nech surgery. Mosby Year Book, 2nd edition, Vol. 2, 1993; 1029-1042. [6]. [7].
- [8].
- [9]. [10].
- [11].
- Nech surgery. Mosby Year Book, 2nd edition, Vol. 2, 1993; 1029-1042. Feinmesser R, Gay I. Pleomorphic adenoma of the hard palate: an invasive tumour? J Laryngol Otol 1983; 97:1169-1171. Kaur S, Thamii G P, Nagarkar N M. Pleomorphic adenoma of the hard palate. Indian J Dermatol Venerol Leprol 2003;69:74-75. Arumugam P, Christopher P J, Kumar S, et al. (March 25,2019) Pleomorphic Adenoma of the Palate: A Case Report. Cureus 11(3):e4308. Lucas RB (1984). Pathology of tumors of the oral tissues. 4th ed. Edinburgh: Churchill Livingstone, 298-9. Waldron CA, Gnepp DR (1998). Tumors of the intraoral minor salivary glands: a demographic and histologic study of 426 cases. Oral Surg. Oral Med. Oral Pathol., 66: 323– 222 [12]. 333
- [13]. Daryani D, Gopakumar R, Ajila V. Pleomorphic adenoma of soft palate: myoepithelial cell predominant. Indian J Dent Res. 2011; 22:853-856.
- Daryani D, Gopakumar R, Ajila V. Pleomorphic adenoma of soft palate: myoepithelial cell predominant. Indian J Dent Res. 2011; 22:853–856.
 Su A, Apple SK, Moatamed NA. Pleomorphic adenoma of the vulva, clinical reminder of a rare occurrence. Rare Tumours2012; 4:e16.
 Lingam RK, Daghir AA, Nigar E, Abbas SA, Kumar M. Pleomorphic adenoma (benign mixed tumour) of the salivary glands: its diverse clinical, radiological, and histopathological presentation. Br J Oral Maxillofac Surg. 2011; 49:14–20.
 Byakodi S, Charanthimath S, Hiremath S, Kashalikar JJ. Pleomorphic adenoma of palate: a case report. Int J Dent Case Rep. 2011; 1:36–40.
 Shetty KC, Bhat V, Bhat SP, Hegde KS. Pleomorphic adenoma of the soft palate. World Artic Ear Nose Throat 2012; 5(1).
 Dalati T, Hussein MR. Juvenile pleomorphic adenoma of the palate in a child: a case report. Med Oral Patol Oral Cir Bucal, 2009; 14:E73-E75.
 Ogata H, Ebihara S, Mukai K. Salivary gland neoplasms in children. Jpn J Clin Oncol. 1994 Apr; 24(2):88–93.
 Spiro RH. Salivary neoplasms: overview of a 35-year experience with 2,807 patients. Head Neck Surg. 1986 Jan-Feb; 8(3):177–84. [14]. [15].
- [16]. [17].
- [17]. [18]. [19].
- [20]. [21].

Dr. Avinassh Tippani, et. al. "Intra Oral Beningn Mixed Tumor of Hard Palate: A Case Report." IOSR Journal of Dental and Medical Sciences (IOSR-JDMS), 20(09), 2021, pp. 53-56.