"Clinical Study on Platelet Rich Plasma in Wound Healing"

Dr.Duvvuru Anvesh¹, Dr.Biju Ravindran²

^{1,2}(Department Of Orthopaedics , Narayana Medical College , Nellore , Andhra Pradesh , India)
Corresponding Author: Dr.Duvvuru Anvesh

Abstract: Introduction: wound management is a challenging task to the surgeon and a debilitating issue to the patients. The general treatment including the expert care in dressings, meticulous use of antibiotics, Negative pressure vacuum therapy dressings, surgical interventions and reconstructions using a lot of resources, expenses and expert hands. But the results are still unpredictable and unassured. Platelet-rich plasma (PRP) has a numerous number of growth factors, chemokines, cytokines and many other proteins which have a numerous number of properties out of which one is its role in wound healing. Materials and Methods: The PRP therapy consists of self-activated autologous platelet-rich plasma derived from centrifugation of whole blood by Double centrifugation method. It is given as a local subcutaneous infiltrate along the wound margins on every fourth day till the wound is completely healed with regeneration of skin or red healthy granulation tissue. The study consisted of 30 patients, ages ranging from 20 to 60, both males and femaleswho were studied from January 2017 to december 2018.Hb per cent below 9 was a contraindication. The wounds consisted of both acute and chronic, including compound fractures, infected wounds, non-healing ulcers. Results: 28 wounds were healed by this technique which did not require any further procedures and two of them required split skin grafting. The average number of sittings required were seven. Antibiotic cultures showed no bacterial growth during the course of treatment. Conclusion: platelet-rich therapy is a novel mode of treating wounds by their growth factor properties and antibacterial properties giving satisfying results without wasting resources nor need of any other complex and expert techniques in wound

Date of Submission: 01-02-2019 Date of acceptance:18-02-2019

I. Introduction

Wound management in orthopaedics as in compound fractures, degloving injuries, lacerations and non-healing postoperative wounds ,bedsores is a challenging task to surgeon and a debilitating issue to the patients. The treatment of which includes the expert care in dressings ,meticulous use of antibiotics ,Negative pressure vacuum therapy dressings ,surgical debridement's and reconstructions using a lot of resources, expenses and expertise hands^[1]. The above mentioned treatment needs facilities that are only present at a higher centres ,But the results are still unpredictable and unassured .Platelet rich plasma has a numerous number of growth factors (FGF-B , PDGF, TGF-B , IGF , KGF , EGF , VEGF) , chemokines , cytokines and many other proteins which have a numerous number of properties out of which one is its role in wound healing^[2-4]. Platelet rich plasma has come into use for many orthopaedic problems of tendons and bones^[5,6]. Apart from autologous platelet rich plasma , gel forms of PRP are also available which is used as a topical applicant apart from the regular wound management techniques^[6-11]. The results as cited in the literature are encouraging.

II. Aims and objectives

This is a prospective study which is taken up to evaluate the effectiveness of platelet rich plasma (PRP) in the wound healing in both acute and chronic nonhealing wounds.

III. Materials and Methods

The platelet rich plasma therapy consists of self-activated autologous platelet rich plasma derived from centrifugation of whole blood by Double centrifugation method $^{[12]}$.

3.1Preparation of PRP:

20 ml of autologous venous blood is taken and is transferred to 4 EDTA tubes equally .First spin called as hard spin is at a 2000 rpm, at room temperature, for 15 minutes. Then the upper buffy layer is transferred to a plain tubes and is then recentrifuged at 1200rpm for 10 minuteswhich separates the Platelet rich Plasma and Platelet poor plasma, as PRP settles down . 2-4 ml of PRP is extracted and istransferred it into a 5 ml syringe with a 21G needle. It is given as a local subcutaneous infiltrate along the wound margins on every fourth day till the wound is completely healed with regeneration of skin or red healthy granulation tissue is formed for larger

DOI: 10.9790/0853-1802105356 www.iosrjournals.org 53 | Page

wounds which could be treated by split skin grafts. The wounds are cleaned daily with normal saline and chlorhexidine if the wounds were dirty only .No antibiotics were given during the course of study. Serial assessment ofhaemoglobin, wound measurements were taken after every sitting, culture swabs were sent during the study.

IV. Inclusion criteria

The study consisted of 30 patients, ages ranging from 20 to 60, both males and females, diabetics and non-diabetics, the wounds consisted of both acute and chronic, including compound fractures, infected wounds, non-healing ulcers, who were studied from January 2017 to December 2018.

V. Exclusion criteria

Haemoglobin percent below 9% was a contra-indication.

VI. Observations and Results

The study consisted of 22 males and 8 females .Most of the wounds being acute posttraumatic and commonest site being the lower limb.28 wounds were completely healed by this technique which did not require any further procedures and two of them required split skin grafting .None of the cases had wound dehiscence. The average number of sittings required were seven .12 wounds were infected at the beginning of the treatment with culture showing Staph Aureus being the most isolated organism.Antibiotic cultures showed no bacterial growth during the course of treatment .Infection and pain control was observed in all the cases.Mean haemoglobin was 11.6 at the initiation of the treatment and 11.2 by the end of the treatment.5 cases which had Haemoglobin% less than 10% had underwent packed cell transfusion to attain Haemoglobin above 10%.The average wound size was 32.6cmsq and 28 of them had near normal skin closures.None of the complications were noted.

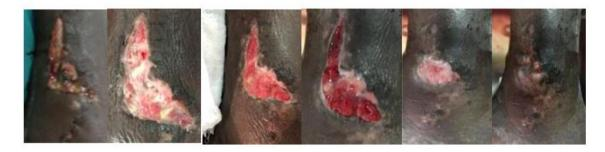

Figure 1a Figure 1b Figure1c Figure 1dFigure 1e Figure 1f

Figure 1a-1f: post-surgical nonhealing wound over Rt ankle measuring 6x6 cm treated with 6 sittings of PRP

Figure 1a-1f: post-surgical nonhealing wound over Rt ankle measuring 6x6 cm treated with 6 sittings of PRF injection

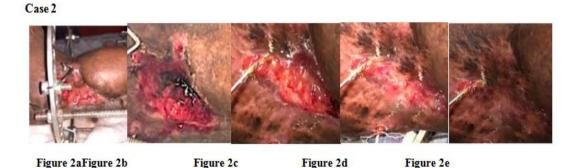

Figure 2a-2e: non-healing wound after flap put for a compound fracture Lt both bone distal leg measuring 11x8 cms treated with 9 sittings of PRP injection

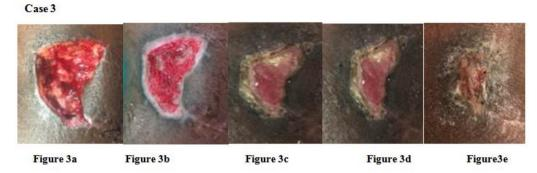

Figure 3a-3e: acute lacerated wound following an RTA measuring about 5x3 cms on the medial aspect of the proximal leg treated with 5 sittings of PRP injection

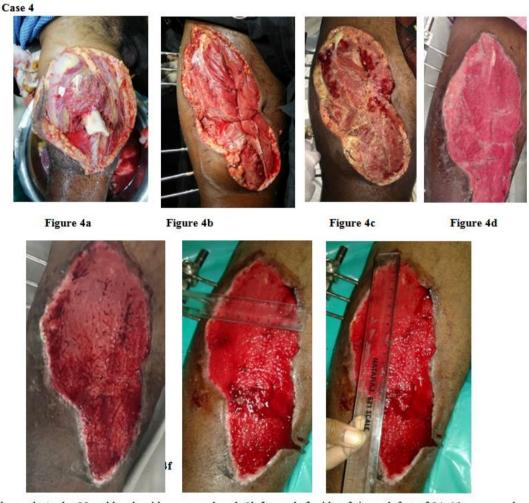

Figure 4a to 4g:38 y old male with compound grade 3b femur shaft with soft tissue defect of 24x12 cm wound over anterior aspect of proximal thigh treated with 4 sittings of PRP and taken up for split skin grafting.

VII. Discussion

PRP infiltration therapy is a very effective, efficient, biologically safe and easily producible modality in treatment of simple and complex wounds. PRP is a product of regenerative medicine utilizing the growth factors present in the platelets that leads to a series of cascade of steps involving the phagocytic activity followed by neo angiogenesis and epithelization on multiple infiltrations^[13]. The healing by PRP is as follows 1) control of infection 2) suppress the formation of unhealthy tissue 3) Formation of granulation tissue 4) Epithelization &Remodeling ^[12] This pattern of healing by PRP infiltration is observed as wound undergoes the above four but overlapping stages, during healing process and mimic the normal healing process. Phase of granulation is faster than that of epithelization and remodeling phase, and after granulation the progression of wound closure was

about 0.5 to 0.7 cm per day. With this technique many acute and non-healing wounds which were tried treating with advanced techniques but failed have been successfully healed. During the course of treatment, the wound cultures progressed from positive culture to negative cultures showing the antibiotic property of PRP thus having the advantage of preventing misuse of antibiotics and resistance^[16]. Improvement in the VAS of pain has subsequently improved from the initial phases of treatment hence proving the analgesic property of PRP and thus limiting the usage of NSAIDS in the patients. Since being autologous, has no risk of disease transmission. This technique needs no expert training and can be administered with ease. It has absolutely no side-effects and can be administered to patient with any co-morbid condition except any hematological disorder.

VIII. conclusion

The regenerative medicine, which is being developed in the present era is key to many diseases, stem cells, mesenchymal cells and platelets being the key biologic products of the regenerative medicine. Platelet rich therapy is a novel mode of treating wounds by their growth factor properties and antibacterial properties giving satisfying results without wasting resources nor need of any other complex and expert techniques in wound the wound management. This technique is exclusive of drugs, meticulous dressings and major surgical interventions. Platelet as blood product is being used as platelet rich plasma (PRP) and also have very promising results for the treatment of various impairments including of tendons and bones.

References

- [1]. Sarvajnamurthy S, Suryanarayan S, Budamakuntala L, Suresh DH. Autologous platelet rich plasma in chronic venous ulcers: Study of 17 cases. J CutanAesthetSurg 2013;6:97-9.
- [2]. Platelet rich plasma in musculo skeletal practice by Nicola Mauffuli Platelet- Rich Plasma- Regenerative Medicine: Sports Medicine, Orthopedic, and Recovery of Musculos keletal Injuries by Lana, J.F.S.D., Andrade Santana, M.H., Dias Belangero, W., MalheirosLuzo, A.C. (Eds.)
- [3]. Platelet Rich Plasma in Orthopaedics and Sports Medicine By Anitua, Eduardo, Cugat, Ramón, Sánchez, Mikel (Eds.)
- [4]. Ross R, Glomset J, Kariya B, Harker L. A platelet-dependent serum factor that stimulates the proliferation of arterial smooth muscle cells in vitro. Proc Natl Acad Sci U S A 1974;71:1207-10.
- [5]. Anitua E, Andia I, Ardanza B, Nurden P, Nurden AT. Autologous platelets as a source of proteins for healing and tissue regeneration. ThrombHaemost 2004:91:4-15.
- [6]. Gosens T, Peerbooms JC, van Laar W, den Oudsten BL. Ongoing positive effect of platelet-rich plasma versus corticosteroid injection in lateral epicondylitis: A double-blind randomized controlled trial with 2-year follow-up. Am J Sports Med 2011;39:1200-8.
- [7]. de Leon JM, Driver VR, Fylling CP, Carter MJ, Anderson C, Wilson J, et al. The clinical relevance of treating chronic wounds with an enhanced near-physiological concentration of platelet-rich plasma gel. Adv Skin Wound Care 2011;24:357-68.
- [8]. Kazakos K, Lyras DN, Verettas D, Tilkeridis K, Tryfonidis M. The use of autologous PRP gel as an aid in the management of acute trauma wounds. Injury 2009;40:801-5.
- [9]. Mazzucco L, Medici D, Serra M, Panizza R, Rivara G, Orecchia S, et al. The use of autologous platelet gel to treat difficult-to-
- [10]. heal wounds: A pilot study. Transfusion 2004;44:1013-8.
- [11]. Villela DL, Santos VL. Evidence on the use of platelet-rich plasma for diabetic ulcer: A systematic review. Growth Factors 2010;28:111-6.
- [12]. Sandeep Shrivastava, Pradeep K. Singh, ShounakTaywade, et al.STARS therapy: "Sandeep's technique for assisted regeneration of skin"
- [13]. Roy S, Driggs J, Elgharably H, Biswas S, Findley M, Khanna S, et al. Platelet-rich fibrin matrix improves wound angiogenesis via inducing endothelial cell proliferation. Wound Repair Regen 2011;19:753-66.
- [14]. Knighton DR, Ciresi KF, Fiegel VD, Austin LL, Butler EL. Classification and treatment of chronic nonhealing wounds. Successful treatment with autologous platelet-derived wound healing factors (PDWHF). Ann Surg 1986;204:322-30.
- [15]. Singh RP, Marwaha N, Malhotra P, Dash S. Quality assessment of platelet concentrates prepared by platelet rich plasma-platelet concentrate, buffy coat poor-platelet concentrate (BC-PC) and apheresis-PC methods. Asian J Transfus Sci 2009;3:86-94.
- [16]. Li H, Hamza T, Tidwell JE, Clovis N, Li B. Unique antimicrobial effects of platelet-rich plasma and its efficacy as a prophylaxis to prevent implant-associated spinal infection. Adv Healthc Mater 2013;2:1277-84.

Dr.Duvvuru Anvesh "Clinical Study on Platelet Rich Plasma in Wound Healing" IOSR Journal of Dental and Medical Sciences (IOSR-JDMS), vol. 18, no. 2, 2019, pp 53-56