Fetiform Sacrococcygeal Teratoma- In A Newborn A Case Report

Dr. Neeru Singhal¹, Dr. Neelu Gupta², Dr. Sunita Kulhari³

¹(Resident In Pathology, Sardar Patel Medical College Bikaner/RUHS, India) ²(Professor And Head Of Pathology Department, Sardar Patel Medical College Bikaner/RUHS, India) ³(Assistant Professor In Pathology,Sardar Patel Medical College Bikaner/RUHS,India) *Corresponding author: Dr. Neeru Singhal¹

Abstract: Teratoma comprised of mixed elements derived from the three germ cell layers. Sacrococcygeal teratoma is the most common congenital neoplasm in neonates. Fetiform teratoma is a rare but distinct entity characterized by presence of more organoid differentiation than the classical teratoma but not enough to classify as fetus in fetu. We report here in a case of 37 weeks old newborn baby girl delivered by normal vaginal route. The baby presented with a large soft cystic mass over sacrococcygeal region. Radiological examination show an extrapelvic soft tissue mass with variegated appearance. Complete excision of mass was done. On gross examination cut section show variegated appearance with presence of a rudimentary limb. Microscopic examination revealed the mass to be a mature sacrococcygeal teratoma. Mature sacrococcygeal teratoma appears to be entirely benign during neonatal period. Complete surgical excision remains the mainstay of treatment.

Keywords - *Fetiform teratoma, Germ cell layer,Mature sacrococcygeal teratoma, Organoid differentiation, surgical excision.*

Date of Submission: 07-08-2018

Date of acceptance: 24-08-2018

I. Introduction:

Teratoma derived from the greek word "teratos" which literally means "monster". The ending "oma" denotes a neoplasm. Teratoma comprised of mixed elements derived from three germ cell layers. They attract attention because of their gross appearance and bizarre histology. Sacrococcygeal region is the most common location, less common sites are mediastinum, gonads, retroperitoneum, vagina, brain ,stomach[1]. Sacrococcygeal teratoma is the most common congenital tumor in newborn reported in approximate 1/35,000 to 1/40,000 live births and have female predominance 4:1 [2]. They are believed to arise early in gestation from totipotential cells of hensen's node, remnant of the primitive streak in coccygeal region [3]. Sacrococcygeal teratoma can be highly differentiated , fetiform teratoma showing organoid arrangement of tissues. A fetiform teratoma is a rare variant of mature teratoma that include one or more component resembling malformed fetus. It should be differentiated from fetus in fetu whose diagnosis require presence of spine and bilateral symmetry [4]. These lesions forms a spectrum of anomalies with no clear cut distinguishing feature. Here, we have the opportunity to report a case of mature sacrococcygeal fetiform teratoma in a baby girl.

II. Case Report:

A newborn girl, weighing 3600gm was delivered at 37 weeks by vaginal route to a 28 years old mother and she was not a booked case as no antenatal investigations was done and this is her second child. First child was normal. The newborn girl had a large mass in sacrococcygeal region (as shown in fig 4.1). Routine pre operated radiological examination was done which show presence of a well defined lobulated variegated solid cystic mass approximated in size 174*79*119mm³, noted in perineal region, extrapelvic location. No other associated malformation was present. Complete excision of mass was done. She developed post operated wound infection which was treated by antibiotics and dressings. Grossly, the mass measured 22cm*12cm covered with skin which on cutting show variegated solid cystic areas and a rudimentary foot with toes identified, also a large cystic space with tuft of hair present. Also seen adipose tissue and areas of haemmorhage and necrosis(as shown in fig4.2,4.3). On cutting gritty sensation felt. Multiple cuts not reveal any axial skeleton or cephalic differentiation. Microscopically, the section show presence of skin with adnexa, git mucosa, islands of cartilage, adipose tissue and rare pancreatic tissue identified(fig 4.4, 4.5, 4.6, 4.7). Based on these histopathological findings, a diagnosis of mature sacrococcygeal fetiform teratoma was made.

III. Discussion:

Sacrococcygeal teratoma, although rare, are the most common neoplasm in newborn. Earliest description of these tumors in Chaldean cuneiform tablets dates back to 2000 BC [5]. The predliction of sacrococcygeal site is probably due to occurrence of large number of pluripotent cells in caudal region [6]. Fetiform is a rare variant of a well formed teratoma, very few cases reported in english literature. In new born period majority of sacrococcygeal teratoma are mature. Sometimes the degree of organization can be so advanced as to take a fetiform appearance as in our case. It is important to differentiate fetiform teratoma from fetus in fetu as the former may be malignant while the latter is generally considered to be benign [7]. The main difference between a fetiform teratoma and a fetus in fetu is that a fetus in fetu has a separate spinal cord and symmetrically developed organs. Although it is difficult to make the proper diagnosis, preoperated proceedings with a complete resection of mass is appropriate [8]. Sacrococcygeal teratoma is a component of a continum with other tumor including fetiform teratoma and fetus in fetu. Fetiform teratoma must also be distinguished from ectopic pregnancies. All reported cases of fetiform teratoma are composed of mature tissue and present without placental or trophoblastic tissue. The newborn with sacrococcygeal teratoma has an excellent prognosis depending on the timing of diagnosis, malignant potential of tumor and the ease of surgical resection [9]. Prenatal diagnosis with planned cessarian section and immediate excision is the usual management [10]. But in our case, mother socioeconomic condition is poor, so she had not taken proper antenatal care. Thorough histopathological examination require to exclude any immature/malignant component which was not present in our case.

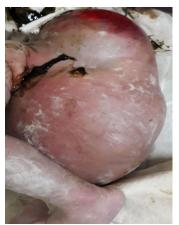

Fig 4.1 show gross appearance Sacrococcygeal mass.

IV. Gross and microscopic figures:

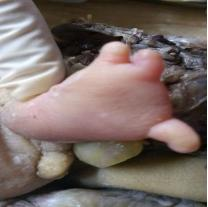

Fig 4.2 show rudimentary foot with Toes seen on cutting teratoma

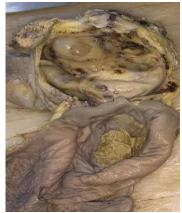

Fig 4.3 show variegated appearance of cystic mass

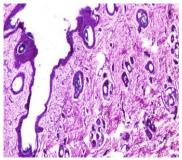

Fig 4.4 show microscopic skin Lining with adnexa

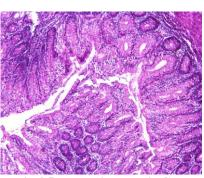

Fig 4.5 show microscopic GIT mucosa

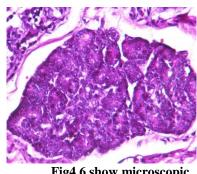

Fig4.6 show microscopic pancreatic tissue

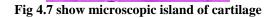

V. Conclusion:

Primary treatment for mature sacrococcygeal teratoma consists of complete surgical excision along with coccyx, as it may contain totipotent cellular remnant and cause recurrence. Close follow up always needed to detect recurrence or progression to malignancy. This case report highlights the feature of mature sacrococcygeal teratoma with fetiform differentiation.

References:

- [1]. Keslar PJ. Buck JL, Suarez ES. Germ cell tumors of sacrococcygeal region:radiographic-pathologic correlation.Radiographics.1994;14:607-620.
- [2]. Winderl LM, Silverman RK. Prenatal identification of a completely cystic internal sacrococcygeal teratoma(type iv).Ultrasound Obstet Gynecol 1997;9:425-8.
- Mandal B, Chatterjeee G, Bhattacharya K, Roy D, Das RN, Chatterjee U.Sacrococcygeal teratoma with complete adrenal gland J [3]. Can Res Ther 2015;11:1040.
- [4]. Gonzalez-Crussi F, Extragonadal teratomas atlas of tumor pathology second series fascicle 18 (Armed Forces Institute Of Pathology, Washington D.C ,1982).
- [5].
- Tuladhar R, Patole SK, Whitehall JS. Sacrococcygeal teratoma in the perinatal period.Postgrad Med J 2000;76:754-9. Faheem M,Syed HH, Kardam D, Maheshwari V, Khan R, Sharma A. Teratoma of lumbosacral region: A case report. J Med Case [6]. Rep 2011;5:370.
- [7]. Federici S, Prestipino M, Domenichelli V, et al. Fetus in fetu: report of an additional, well developed case. Pediatr Surg Int 2001;17:483-5.
- [8]. Y.H. Chen et al. Malingnant transformation of a well organized sacrococcygeal fetiform teratoma in a newborn male.J Formos Med Assoc 2007;106(5):400-402.
- J.N. Legbo, W.EK. Opara, J.F. Legbo. Mature sacrococcygeal teratoma: case report .African Health Sciences 2008;8(1):54-57. [9].
- Okada T, Sasaki F, Cho K, Honda S, Naito S, Hirokata G, et al. Management and outcome in prenatally diagnosed sacrococcygeal [10]. teratoma.Pediatr Int 2008;50:576-80.

Dr. Neeru Singhal1" Fetiform Sacrococcygeal Teratoma- In A Newborn A Case Report."IOSR Journal of Dental and Medical Sciences (IOSR-JDMS), vol. 17, no. 8, 2018, pp 14-16.

DOI: 10.9790/0853-1708101416