The Study of Sciatic Nerve Based on Its Morphometric Measurements And It's Variations In Rayalaseema Region.

Dr. Bangarayya¹, Dr. I. Vinayaka Naik², Dr. T. Jayachandra Pillai³.

1 Assistant professor, S.V. Medical college, Tirupati, A.P;
2 Senior Resident, S.V. Medical college, Tirupati, A.P;
3 Professor, S.V. Medical college, Tirupati, A.P.
*Corresponding Author:Dr. Vinayaka Naik2

Abstract

Introduction: Sciatic nerve is the thickest and longest nerve in the human body, consists mostly of lumbosacral fibres consisting L4, L5, S1, S2, S3, they are both sensory and motor. Sciatica has been torturing mankind for hundred if not thousands of years. Sciatica refers to a burning, stinging and numbing pain that is felt in the buttock, thigh, leg and foot which not be associated with low back pain. The sciatic nerve is frequently involved in daily medical practice of neurology, orthopedics, rehabilitation of anesthesia. Sciatic nerve present significant variability concerning its topography and division into terminal branches (common peroneal nerve and tibial nerve).

Methods: In the present study, 100 lower limbs of 50 embalmed adult cadavers which were formalin fixed from the Department of Anatomy of Sri Venkateswara Medical College, Tirupati, and Rajiv Gandhi Institute of Medical Sciences, Kadapa, Rayalaseema region, A.P., were dissected and the width, length, exit, course, relations and level of division of sciatic nerve were studied and compared with the previous studies.

Observations: The length, width, level of division of sciatic nerve and it's variations below the piriformis muscle in both right & left lower limbs were observed.

Results: The length of the sciatic nerve on the right side from the lower border of the piriformis muscle to its division into Tibial & Common Peroneal Nerves is about 2 cms. to 39.1 cms. with an average of 29 cms. While the left sciatic nerves is about 3 cms. to 39 cms. with an average of 29 cms. Width on right side is as 1.2 cms to 2.4 with an average 1.88 cms and on left side it is 1.2 cms. to 2.4 cms. with an average 1.9 cms.78% had typical division at the Superior angle of popliteal fossa, 12% are had high level division in the gluteal region with 50% on the right side and 50% on the left side and two cadavers showed bilateral variations one in male and another in the female cadaver, 6% are having intermediate division in the back of the thigh above the popliteal fossa, 4% are having low level division below the superior angle of the popliteal fossa (in the middle of the popliteal fossa) both on the right side and on the left side.

Key Words: Sciatic nerve, piriformis muscle, tibial nerve, common peronial nerve, division.

Date of Submission: 01-03-2018 Date of acceptance: 19-03-2018

I. Introduction

The Sciatic nerve (Ischiadic nerve or n.ishciadicus) is the thickest, widest and largest amongst all peripheral nerves in the human body. "Sciatic" is derived from the Greek word 'ischiadikos' which means pertaining to ischium and is the chief nerve of the lower limb.

The sciatic nerve is 2 cm wide at its origin and is the thickest nerve in the body. It leaves the pelvis via the greater sciatic foramen below piriformis and descends between the greater trochanter and ischial tuberosity, along the back of the thigh, dividing into the tibial and common fibular nerves at a varying level proximal to the knee. Superiorly, it lies deep to gluteus maximus, resting first on the posterior ischial surface with the nerve to quadratus femoris between them. It then crosses posterior to obturator internus, the gemelli and quadratus femoris, separated by the latter from obturator externus and the hip joint. It is accompanied medially by the posterior femoral cutaneous nerve and the inferior gluteal artery. More distally, it lies behind adductor magnus and is crossed posteriorly by the long head of biceps femoris. Its course corresponds to a line drawn from just medial to the midpoint between the ischial tuberosity and greater trochanter to the apex of the popliteal fossa. Articular branches arise proximally to supply the hip joint through its posterior capsule; these are sometimes derived directly from the sacral plexus. Muscular branches are distributed to biceps femoris, semitendinosus, semimembranosus and the ischial part of adductor magnus. The point of division of the sciatic nerve into its tibial and common fibular components is very variable. The common site is at the junction of the middle and lower thirds of the thigh, near the apex of the popliteal fossa, but the division may occur at any level

above this point and, rarely, may occur below it. The nerve is vulnerable in posterior dislocation of the hip. As it leaves the pelvis, it passes either behind piriformis or sometimes through the muscle, and at that point it may very rarely become entrapped or tethered; the piriformis syndrome is a controversial condition in which an anomalous relationship between piriformis and the sciatic nerve is thought to cause pain in the buttocks and along the course of the sciatic nerve. External compression over the buttock, e.g. in patients who lie immobile on a hard surface for a considerablelength of time, can injure the nerve. The nerve may be damaged in misplaced therapeutic injections into gluteus maximus. Sciatic nerve palsy occurs after total hip replacement or similar surgery in 1% of cases, and may be caused by sharp injury, burning from bonecement, traction from instruments, manipulation of the hip, inadvertent lengthening of the femur, or haematoma surrounding the nerve. For some reason, possibly anatomical, the common fibular component of the sciatic nerve is more usually affected; the patient has a foot drop and a high-stepping gait.⁽¹⁾

II. Materials & Methods

In the present study, 100 lower limbs of 50 embalmed adult cadavers which were formalin fixed from the Department of Anatomy of Sri Venkateswara Medical College, Tirupati, and Rajiv Gandhi Institute of Medical Sciences, Kadapa, Rayalaseema region, A.P were dissected, thewidth of sciatic nerve were measured using a sliding vernier calipers and the length is measured by using a twine thread, measuring tape and the exit, course, relations, level of division of sciatic nerve below the piriformis muscle were observed and compared with the previous studies.

III. Observations & Results

The length of the sciatic nerve on the right side from the lower border of the piriformis muscle to its division into Tibial & Common Peroneal Nerves is about 2 cms. to 39.1 cms. with an average of 29 cms. While the left sciatic nerves is about 3 cms. to 39 cms. with an average of 29 cms. Width on right side is as 1.2 cms to 2.4 with an average 1.88 cms and on left side it is 1.2 cms. to 2.4 cms. with an average 1.9 cm.

TABLE NO. 1:Showing Width & Length of Sciatic Nerves on both sides at lower border of Piriformis muscle														
S.NO	SEX	W		Ι	D	Т	Η	L	E	N	(j	Т	Н
S.NO S E X		RIGHT		L	E F	Т		I G		L	Е	F	Т	
1	Male	2		1	2		4	3		2	3			2
2	Male	2		0	1		8	3		1	3			4
3	Female	2		2	2		1	2		7	2			9
4	Male	2		2	2		0	2		9	2			6
5	Male	2		1	1		9	2	7	. 5	2	8		5
6	Male	1		9	2		1	3		1	3	1		5
7	Male	1		8	1		6	3		0	2			8
8	Male	1		4	1		3	2		9	2			7
9	Male	1		7	1		3	3		5	3			3
1 0	Female	1	•	9	1		7	3			3	1	. 2	5
1 1	Male	1		6	1		8	3	0	. 5	3			3
1 2	Male	2		2	2		3	2		8	2	6		5
1 3	Male	2		2	2		4	2		9	2	9		5
1 4	Male	2		1	2		3	2	7	. 5	2	6		5
1 5	Male	1		9	1		7	2		3	3	0		5
1 6	Male	1		8	1		9	3		3	3	2	•	5
1 7	Male	1		8	2		0	3		4	3	3	. 7	5
1 8	Male	1		6	2		4	2		8	2			5
1 9	Male	1		9	1		7	3		1	2	9		5
2 0	Male	1		5	1		7	3		0	3			2
2 1	Male	2		2	2		1	3		4	3			6
2 2	Male	2		4	2		1	3		0	3			1
2 3	Male	1		6	1		5	2		9	2	7		5
2 4	Male	2		3	2		0	3		0	2	8		5
2 5	Female	1		7	2		1	3		4	3	2		5
2 6	Male	2		1	2		3	3	7	. 5	3			9
2 7	Male	2		3	2		0	2	8	. 5	3			0
2 8	Male	2		0	2		2	2		7	2			9
2 9	Male	2		1	2		3	3	1	. 5	3			3
3 0	Male	1		8	1		7	2		9	3			5
3 1	Male	1		8	1		6	1		5	1	7		5
3 2	Male	1		6	1	Ē	9	2		6	2			8
3 3	Male	1		5	1		5	2		5	3			3
3 4	Male	1		8	1		7	1		8	1	5		5

3	5	Male	2	0	1	8	3 2	. 5	3	4		5
3	6	Female	2	3	2		2		3			5
3	7	Male	1	4	1	5	39	. 1	3	8		5
3	8	Male	1	7	1	6	3	1	3	2		5
3	9	Male	2	0	1	8	3	2	3	1		5
4	0	Male	2	1	2	1	2 9	. 1	2	9		5
4	1	Male	2	2	2		2 8	. 2	2	8		5
4	2	Male	2	4	2	1	3	. 5	3			1
4	3	Male	1	8	1	5	3 1	. 5	3	0		5
4	4	Male	1	9	1	7	3 1	. 5	3			1
4	5	Male	1	7	1	2	3	. 5	2	8		5
4	6	Female	1	8	1	5	3 0	.75	3	0.	3	5
4	7	Male	2	4	2	2	3 1	. 5	3			1
4	8	Male	2		2	1	2 9	. 5	4			5
4	9	Male	1	5	1	7	1 6	. 5	1			8
5	0	Female	1	6	1	5	3 0	. 5	2	9		5

FIGURE 1:Shows Measuring The Width Of Sciatic Nerve:



FIGURES 2 &3: SHOWS MEASURING THE LENGTH OF SCIATIC NERVE



FIGURE 4: Showing Course Of S.N Below Piriformis And It's Typical Divisionat Superior Angle Of Popliteal Fossa.



FIGURE 5: Showing High Level Of Division Of S.N In Gluteal Region Below Piriformis.

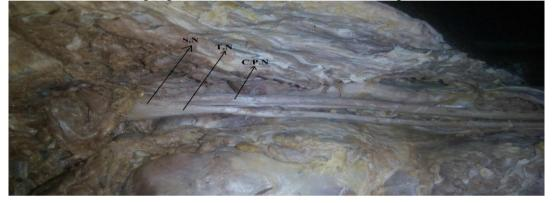

FIGURE 6: Showing Intermediate Level Of Division In Back Of Thigh

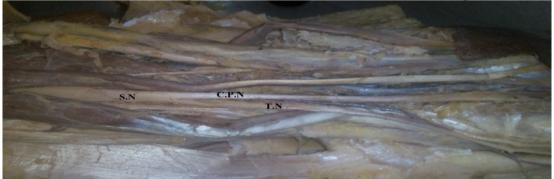

FIGURE 7: Showing Lowel Level Division Of Sciatic Nerve In Middle Of Popliteal Fossa



~	~		~		
S.NO	Sex	Division - Righ		Division - Lef	
		L e v e l	Туре	L e v e l	Туре
1	Male	Proximal angle of popliteal fossa	Typical	Proximal angle of popliteal fossa	Typical
2	Male	Proximal angle of popliteal fossa	Typical	Proximal angle of popliteal fossa	Typical
3	Female	Proximal angle of popliteal fossa	Typical	Proximal angle of popliteal fossa	Typical
4	Male	Proximal angle of popliteal fossa	Typical	Proximal angle of popliteal fossa	Typical
5	Male	Proximal angle of popliteal fossa	Typical Typical	Proximal angle of popliteal fossa	Typical
6 7	Male Male	Proximal angle of popliteal fossa	Typical Typical	Proximal angle of popliteal fossa	Typical
8	Male	Proximal angle of popliteal fossa Proximal angle of popliteal fossa	Typical Typical	Proximal angle of popliteal fossa Proximal angle of popliteal fossa	Typical
8 9	Male	Proximal angle of popliteal fossa	Typical Typical	Proximal angle of popliteal fossa	Typical Typical
9 1 0	Female	In gluteal region	High level	Proximal angle of popliteal fossa	Typical
1 0 1 1	Male	Proximal angle of popliteal fossa	Typical	In gluteal region	High level
1 1 1 1 1 1 1 1 1 1 1 1 1 1 1 1 1 1 1	Male	Proximal angle of popliteal fossa	Typical	Proximal angle of popliteal fossa	Typical
1 2 1 3	Male	Proximal angle of popliteal fossa	Typical	Proximal angle of popliteal fossa	Typical
$1 \ 3 \ 1 \ 4$	Male	Proximal angle of popliteal fossa	Typical	Proximal angle of popliteal fossa	Typical
1 5	Male	Proximal angle of popliteal fossa	Typical	In gluteal region	High level
$1 \ 5 \ 1 \ 6 \ 1 \ 6 \ 1 \ 6 \ 1 \ 6 \ 1 \ 6 \ 1 \ 6 \ 1 \ 1$	Male	Proximal angle of popliteal fossa	Typical	Proximal angle of popliteal fossa	Typical
1 7	Male	Proximal angle of popliteal fossa	Typical	Proximal angle of popliteal fossa	Typical
$\frac{1}{1}$ $\frac{7}{8}$	Male	In gluteal region	High level	Proximal angle of popliteal fossa	Typical
1 9	Male	Proximal angle of popliteal fossa	Typical	Proximal angle of poplical fossa	Typical
$\frac{1}{2}$ 0	Male	Proximal angle of popliteal fossa	Typical	Proximal angle of popliteal fossa	Typical
$\frac{2}{2}$ $\frac{0}{1}$	Male	Proximal angle of popliteal fossa	Typical	Proximal angle of popliteal fossa	Typical
2 2	Male	Proximal angle of popliteal fossa	Typical	Proximal angle of popliteal fossa	Typical
2 3	Male	Proximal angle of popliteal fossa	Typical	Proximal angle of popliteal fossa	Typical
2 4	Male	Proximal angle of popliteal fossa	Typical	Proximal angle of popliteal fossa	Typical
2 5	Female	Proximal angle of popliteal fossa	Typical	Proximal angle of popliteal fossa	Typical
2 6	Male	Middle of the popliteal fossa	Low Level	Middle of the popliteal fossa	Low Level
2 7	Male	Proximal angle of popliteal fossa	Typical	Proximal angle of popliteal fossa	Typical
2 8	Male	Proximal angle of popliteal fossa	Typical	Proximal angle of popliteal fossa	Typical
2 9	Male	Proximal angle of popliteal fossa	Typical	Proximal angle of popliteal fossa	Typical
3 0	Male	Proximal angle of popliteal fossa	Typical	In gluteal region	High level
3 1	Male	Back of thigh above the proximal angle of popliteal fossa	Intermediate level	Back of thigh above the proximal angle of the popliteal fossa	Intermediate level
3 2	Male	Proximal angle of popliteal fossa	Typical	Proximal angle of popliteal fossa	Typical
3 3	Male	In gluteal region	High level	Proximal angle of popliteal fossa	Typical
3 4	Male	Back of thigh above the proximal angle of popliteal fossa	Intermediate level	Back of thigh above the proximal angle of popliteal fossa	Intermediate level
3 5	Male	Proximal angle of popliteal fossa	Typical	Proximal angle of popliteal fossa	Typical
3 6	Female	In gluteal region	High level	In gluteal region	High level
3 7	Male	Middle of the popliteal fossa	Low Level	Middle of the popliteal fossa	Low Level
3 8	Male	Proximal angle of popliteal fossa	Typical	Proximal angle of popliteal fossa	Typical
39	Male	Proximal angle of popliteal fossa	Typical	Proximal angle of popliteal fossa	Typical
4 0	Male	Proximal angle of popliteal fossa	Typical	Proximal angle of popliteal fossa	Typical
4 1	Male	Proximal angle of popliteal fossa	Typical	Proximal angle of popliteal fossa	Typical
4 2	Male	In gluteal region	High level	In gluteal region	High level
4 3	Male	Proximal angle of popliteal fossa	Typical	Proximal angle of popliteal fossa	Typical
4 4	Male	Proximal angle of popliteal fossa	Typical	Proximal angle of popliteal fossa	Typical
4 5	Male	In gluteal region	High level	Proximal angle of popliteal fossa	Typical
4 6	Female	Proximal angle of popliteal fossa	Typical	Proximal angle of popliteal fossa	Typical
4 7	Male	Proximal angle of popliteal fossa	Typical	Proximal angle of popliteal fossa	Typical
4 8	Male	Proximal angle of popliteal fossa	Typical	In gluteal region	High level
4 9	Male	Back of thigh above the proximal angle of popliteal fossa	Intermediate level	Back of thigh above the proximal angle of popliteal fossa	Intermediate level
5 0	Female	Proximal angle of popliteal fossa	Typical	Proximal angle of popliteal fossa	Typical
					~ 1

TABLE NO. 2 SHOWING LEVEL OF DIVISION OF SN INTO TN & CPN IN BOTH SIDES.

Out of 100 limbs, 78% had typical division at the proximal (Superior) angle of popliteal fossa, 12% are had high level division in the gluteal region with 50% on the right side and 50% on the left side and two cadavers showed bilateral variations one in male and another in the female cadaver, 6% are having intermediate division in the back of the thigh above the popliteal fossa, 4% are having low level division below the superior angle of the popliteal fossa (in the middle of the popliteal fossa) on both the right side and on the left side.

 $\begin{array}{ccc} IV. & Discussion \\ \text{According to W.Henry Hollinshead} & {}^{(2)} & \text{the sciatic or ischiadic nerve in relation with the piriform is} \end{array}$ muscle holds in approximately 85 percent of cases, while in the remainder part or all of the sciatic nerve courses through, or a part courses into the buttock, and that the piriformis muscle may be divided into two parts by one or both components of the sciatic nerve. Since the nerve may be divided or undivided, and either one of the two parts or both may conceivably course below, through, or above the piriformis muscles. The variations from the

normal usually reported are only three: passage of the entire nerve through the muscle; passage of a part of it through and the other part below the muscle; and passage of the part below and the other above the muscle.

P Diogo et al⁽³⁾ stated there are numerous reports in the literature of terminal division of the sciatic nerve that, it can be divided at any point from its origin to termination. According to Brooks JBB et.al⁽⁴⁾ the level of division of nerve can be classified into different groups. Group A consists of sciatic nerve division proximally to its exit in the gluteal region. In Group B, it divides in the gluteal region. In Group C, D and E it divides in the upper, middle and lower region of the thigh respectively. In Group F the nerve divides in the popliteal fossa. BeatonandAnson⁽⁵⁾ classified variations of the piriformis muscle and the sciatic nerve in 240 specimens in 1938 into different types. The classification is known as Beaton and Anson classification, is as follows.

Type 1: Undivided nerve below undivided muscle

Type 2: Division of nerve between and below undivided muscle

Type 3: Division above and below undivided muscle

Type 4: Undivided nerve between heads

Type 5: Division between and above heads

Type 6: Undivided nerve above undivided muscle.

Sanjay Kumar Yadav ⁽⁶⁾ observed that in 33 specimens the sciatic nerve emerged through the greater sciatic foramen below the piriformis muscle as a single nerve without division (78.57 %), in 2.38 % both the components ofsciatic nerve were separated below piriformis (E3) - Separate tibial and common peroneal nerve components below piriformis and also observed that most common site of division of sciatic nerve is in the popliteal fossa in both sexes (D5); 2nd most common site of division was observed near the superior angle of popliteal fossa in both sexes (D4).; In six specimens showed division of the sciatic nerve was at the upper part of the thigh; In eight specimens sciatic nerve was divided in the gluteal region; In six specimens sciatic nerve divided in the middle of the thigh (D3);It shows that more common length (35 - 42.5 cm) in males whereas (35 - 38.5 cm) in females from lower margin of piriformis to the popliteal fossa. 2nd common length (32 - 34.5 cm) in males whereas (29.5 - 34.5 cm) in female up to near the superior angle of popliteal fossa. Mallikarjun adibatti et.al ⁽⁷⁾, studied 50 lower limbs and observed sciatic nerve emerged as a single trunk below the piriformis in 46 specimens (92%). High division of Sciatic Nerve in the back of thigh was noted in one specimen (2%).

Mustafa Guvencer et.al ⁽⁸⁾Sciatic Nerve exited the pelvis through the infrapiriform portion of greater sciatic foramen (IP) with no variation in 38 of the 50 gluteal regions (76%). The SN exited the pelvis as an undivided nerve in 26 gluteal regions (52%). There was evidence of high division of the SN in 24 gluteal regions (48%). The TN and the CPN leave the pelvis through the infrapiriform portion of greater sciatic foramen (IP) together within the different sheath in 12 out of 24 gluteal regions with high division in 24%.

Prakash et.al ⁽⁹⁾ in a study observed two (one male and female each) out of 86 (2.3%) extremities, the sciatic nerve made tibial and common peroneal divisions in the gluteal region (Group B). In three (two male and 1 female) out of 86 (3.5%) extremities, it divided at the upper part of the posterior compartment of the thigh (Group C). 2.3% of the extremities (one male and one female) showed a division of the sciatic nerve at the middle part of the back of the thigh (Group D). Group E reported the highest incidence of sciatic nerve division; in 35 (24 male and 11 female) out of 86 extremities (40.7%), the sciatic nerve divided at the lower part of the posterior compartment of the thigh. 30 (21 male and nine female) out of 86 extremities (34.9%) were classified under Group F, as they showed division of the sciatic nerve into tibial and common peroneal nerves in the popliteal fossa.

Sabnis A.S ⁽¹⁰⁾ observed majority (90.7%) of lower limbs (LL) show bifurcation of sciatic nerve at lower level and 9.28% of LL show at higher level. In only one cadaver bilateral higher bifurcation was seen, one side shows division below piriformis and other side shows piriformis in between CPN &TN and also found bifurcation in popliteal fossa in 24% of lower extremities unilaterally, 34% bilaterally & in upper 1/3rd of thigh in 16% unilaterally &, 15% bilaterally. Saritha S et.al ⁽¹¹⁾, observed a male cadaver showed bilateral variation in which Sciatic nerve on the

Saritha S et.al ⁽¹¹⁾, observed a male cadaver showed bilateral variation in which Sciatic nerve on the right side divided about 50 mm above the popliteal crease (0-150 mm) but below the superior angle of popliteal fossa. On the left side Sciatic nerve divided at the level of the popliteal crease. Shivaji B Sukre ⁽¹²⁾ observed the sciatic nerve exited the pelvis below the piriformis and divided at the superior angle of popliteal fossa in 25 cadavers (83.33%).In four out of the 30 cadavers (13.33%), the sciatic nerve was seen to leave the pelvis below the undivided piriformis with its two components together but in separate sheaths.

Ugrenovic et al ⁽¹³⁾ found high division of the sciatic nerve either in the posterior femoral region or in the gluteal region in 27.5% of the specimens in a cadaveric study in 2005 performed on 100 foetuses. They have also highlighted that high division of sciatic nerve may cause an incomplete sciatic nerve block during the popliteal block anaesthesia.R. R. Karambelkar et al⁽¹⁴⁾ observed the sciatic nerve exited the pelvis through the greater sciatic foramen below piriformis as a single nerve without division in 66 of the 90

gluteal regions (73.33%). In 2 specimens (2.22%) both the nerves were separate and the tibial nerve was in separate rootlet form. In 10 specimens (11.11%) both the components were in the infrapiriform compartment but separately emerging and found level of division was 11.11% at gluteal region (D1), 6.67% at upper part of thigh (D2), 4.44% at middle part of thigh (D3), 70.00% at lower part of thigh near superior angle of popliteal fossa (D4), 7.78% at lowermost, in the popliteal fossa posterior to knee joint (D5).

In the present study, all the lower limbs showed course of sciatic nerve below the piriformis muscle and the level of divisions of sciatic nerve below the piriformis were considered in the present study. Out of 100 limbs, 78% had typical division at the proximal (Superior) angle of popliteal fossa, 12% are had high level division in the gluteal region with 50% on the right side and 50% on the left side and two cadavers showed bilateral variations one in male and another in the female cadaver, 6% are having intermediate division in the back of the thigh above the popliteal fossa, 4% are having low level division below the superior angle of the popliteal fossa (in the middle of the popliteal fossa) on both the right side and on the left side. The present study is nearly in correlation with the studies of Sanjay Kumar Yadav ⁽⁶⁾, Prakash et.al ⁽⁹⁾, Sabnis A.S ⁽¹⁰⁾, with Shivaji B Sukre ⁽¹⁴⁾, Ugrenovic et al ⁽¹⁵⁾, R. R. Karambelkar et al⁽¹⁶⁾.

V. Summary & Conclusion

The present study has been carried out in 100 lower limbs of 50 cadavers which were dissected and observed for morphometry and variations of sciatic nerve and found 78% of limbs had typical course and division into tibial nerve and common peronel nerve at the superior angle of popliteal fossa, 12% had high level of division in the gluteal region below the piriformis muscle and 6% had intermediate level of division in the back of thigh above the popliteal fossa and 4% were dividing within the popliteal fossa as low level division. The observations made in the study is useful for enlightening the knowledge of morphometry and variations of sciatic nerve which prevents the complications during interventions made by anaesthetics and surgeons and to prevent the iatrogenic causes related to sciatic nerve damage.

References

- [1]. Standring S: Gray's Anatomy. The anatomical basis of clinical practice. 40th edition. New York: Elsevier Churchill Livingstone; 2008 (p: 1337-1384).
- [2]. W.Henry Hollinshead, Anatomy for Surgeons volume 3 in 1937, Page No. 692 to 694.
- [3]. P Diogo et al. Sciatic nerve high division: Two different anatomical variants, Acta Med Port, 2013; 26(3): 208-211.
- [4]. Brooks JBB, Silva CAC, Soares SA, Kai MR, Cabral RH, Fragosa YD. Anatomical variations of the sciatic nerve in a group of Brazilian cadaver. Rev dor, 2011;12(4):332-336.
- [5]. Beaton LE, Anson BJ. The relation of the sciatic nerve and its subdivisions to the piriformis muscle. Anat Rec 1937;70(1):1-5.
- [6]. Sanjay Kumar Yadav et.al, Anatomical study of sciatic nerve and its variations a cadaveric study in north karnataka region, Int J Biol Med Res.2015;6(4):5267-5271.
- [7]. Mallikarjun adibatti et.al, Study on Variant Anatomy of Sciatic Nerve Journal of Clinical and Diagnostic Research. 2014 Aug, Vol-8(8): AC07-AC09.
- [8]. Mustafa Guvencer et.al: Variations in the High Division of the Sciatic Nerve Turkish Neurosurgery 2009, Vol: 19, No: 2, 139-144.
- [9]. Prakash et.al, Sciatic nerve division: a cadaver study in the Indian population and review of the literature, Singapore Med J 2010; 51(9): 721.
- [10]. Sabnis A.S. (2012) Anatomical Variations of Sciatic Nerve Bifurcation in Human Cadavers. Journal of Clinical Research Letters, ISSN: 0976-7061 & E-ISSN: 0976-707X, Volume 3, Issue 2, pp.-46-48.
- Saritha S, Praveen Kumar M, Supriya G (2012) Anatomical Variations in the Bifurcation of the Sciatic Nerve, A Cadaveric Study and its Clinical Implications. Anat Physiol 2:111. doi:10.4172/2161-0940.1000111.
 Shivaji B Sukre ⁽¹⁴⁾ High Division of Sciatic Nerve: A Cadaveric Study, International Journal of Anatomy, Radiology and Surgery.
- [12]. Shivaji B Sukre⁽¹⁴⁾ High Division of Sciatic Nerve: A Cadaveric Study, International Journal of Anatomy, Radiology and Surgery. 2016 Oct, Vol-5(4): AO18-AO20.
- [13]. Ugrenovic S, Jovanovic I, Krstic V, Stojanovic V, Vasovic L et al. The level of the sciatic nerve division and its relations to the piriform muscle. *Vojnosanit Pregl.* 2005; 62(1): 45–49.
- [14]. R. R. Karambelkar et al, Study of Variations in the Divisions, Course and Termination of the Sciatic NerveJKIMSU, Vol. 2, No. 1, Jan-June 2013.

Dr. Bangarayya1. "The Study of Sciatic Nerve Based on Its Morphometric Measurements And It's Variations In Rayalaseema Region.." IOSR Journal of Dental and Medical Sciences (IOSR-JDMS), vol. 17, no. 3, 2018, pp. 56-62