# Clinical and Functional Outcome between Proximal Femoral Nailing and Cemented Hemiarthroplasty in the Management of Elderly Patients with Intertrochanteric Fractures – A Comparative Study

Dr. Ganta Varaprasad<sup>1</sup>, Dr. Sandesh Reddy Yaratapalli<sup>2</sup>

<sup>1</sup>(Department of Orthopaedics, Guntur Medical College and General Hospital, India) <sup>2</sup>(Department of Orthopaedics, Guntur Medical College and General Hospital, India)

Keywords: Proximal Femoral Nailing(PFN), Bipolar Hemiarthroplasty, Harris Hip Score(HHS)

-----

Date of Submission: 06-03-2018 Date of acceptance: 26-03-2018

## I. Introduction

Inter-trochanteric fractures are a major cause of morbidity and mortality in elderly population. They contribute upto 45% of all hip fractures<sup>1</sup>. Unstable inter-trochanteric fractures in elderly age group are associated with high rates of morbidity and mortality<sup>2</sup>. Lately the results have improved with internal fixation and early mobilisation. However fracture comminution, osteoporosis and instability often prevent full weight bearing early<sup>3</sup>. Both direct and indirect forces result in these fractures following fall. Koval<sup>4</sup> and Zukerman postulated that Intertrochanteric fractures constitute almost 50% of fractures of the proximal femur. Direct forces act along the axis of the femur or directly over greater trochanter. Indirect forces include pull of the Iliopsoas muscle on the lesser trochanter and pull of the abductor muscle on the greater trochanter region. Intertrochanteric fractures is often seen in patients over 60 years of age. They are three times more frequent in women than men due to postmenopausal osteoporosis. Before the development of internal fixation devices, treatment was nonoperative, consisting of prolonged bed rest with traction until fracture healed (usually 10 to 12 weeks), followed by lengthy rehabilitation. In elderly patients, this was associated with high complication rates which include decubitus ulcer, urinary tract infection, joint contractures, pneumonia, atelectasis, malunion and thromboembolic complications. In addition, fracture healing was generally accompanied by varus deformity and shortening because of the inability of traction to effectively counteract the deforming muscular forces. Surgery is important in elderly intertrochanteric fractures to prevent these complications.

## II. Aim Of The Study

To compare the clinical and functional outcome of intertrochanteric fractures in elderly patients treated with proximal femoral nail and cemented hemiarthroplasty

### **III. Materials And Methods**

- A prospective comparative study
- 40 elderly patients were included in the study
- Patients operated with PFN were alloted Group A and Bipolar prosthesis Group B
- 20 patients were allotted in each group randomly

### **INCLUSION CRITERIA**

- 1. Patients more than 60 years of age
- 2. Comminuted intertrochanteric fractures
- 3. Type3 and type 4 fractures under Boyd and Griffith classification
- 4. Closed fractures
- 5. Fracture within 3 weeks of injury

### **EXCLUSION CRITERIA:**

- 1. Patients less than 60 years of age
- 2. Seriously ill patients and patients not fit for surgery
- 3. Pathological fractures

- 4. Compound fractures and polytrauma
- 5. Previous implant failure
- 6. Associated Neurovascular injuries

## **Preoperative Assessment:**

- Detailed history after admission
- Mode of injury and associated medical illness
- Clinical evaluation and assessment
- X ray involved hip AP and Traction internal rotation view

#### **Anaesthetic Assessment:**

The American society of Anesthesiologists(ASA)score was calculated as under

- I. A normal healthy patient
- II. Patient with mild systemic disease
- III. Patient with severe systemic disease
- IV. Patient with severe systemic disease that is a constant threat to life
- V. Moribund patient who is not expected to survive without operation

**OUTCOME:** Fair-Harris hip score between 70 and 80 Good-Harris hip score between 80 and 90 Excellent-Harris hip score 90 and above

# HARRISHIPSCORE APPENDIX 1

Harris Hip assessment tool	2. Shoes and socks
I. Pain (44 possible)	a) With ease 4
A) None or ignores it 44	b) With difficulty 2
B) Slight, occasional, no compromise in activities 40	c) Unable 0
C) Mild pain, no effect on common activities, rarely moderate	
pain with unusual activity, may take simple pain medication 30	3. Sitting
Moderate pain, tolerable, accepts limitations caused by pain.	a) Comfortably in ordinary chair one hour 5
Some limitation of common activities or work. Occasionally takes	b) On a high chair for one half hour 3
pain medication stronger than aspirin 20	c) Unable to sit comfortably in any chair 0
E) Pronounced, serious limitation of activities 10	
F) Totally disabled, crippled, pain in bed, bedridden 0	Enter public transportation 1
, istany areasist, empired, pair in 200, elements	
II. Function (47 possible)	III Absence of deformity points (4) are given if the patien
A. Gait (33possible)	demonstrates:
1. Limp	A) Less than 30° fixed flexion contracture
a) None11	B) Less than 10° fixed adduction
b) Slight 8	C) Less than 10° fixed internal rotation in extension
c) Moderate 5	D) Limb length discrepancy less than 3.2 centimeters
d) Severe 0	IV Denne of motion (index values are determined by more
d) Severe 0	IV. Range of motion (index values are determined by multiplying the degrees of motion possible in each arc by the
2. Support	appropriate index)
a) None 11	A. Flexion
b) Cane for long walks 7	0—45 degrees X 1.0
c) Cane most of the time 5	45—90° X 0.6
d) One crutch 3	90—110° X 0.3
e) Two canes 2	
f) Two crutches 0	B. Abduction
g) Not able to walk 0	0—15° X 0.8
(specify reason:	15—20° X 0.3
(specify reason)	over 20° X 0
3. Distance walked	
a. Unlimited 11	C. External rotation in extension
b. 6 blocks 8	0—15 X 0.4
c. 2-3 blocks 5	over 15° X 0
d. Indoors only 2	D. Internal rotation in extension
e. Bed and chair 0	any X 0
B. Activities (14 possible)	
1. Stairs	E. Adduction
a) Normally without using a railing 4	0—15° X 0.2
ar inclinate without using a familia 4	
	To determine the guerall rating for range of motion and the state of
b) Normally using a railing 2	
	To determine the overall rating for range of motion, multiply the sum of the index values X 0.05. Record Trendelenburg test as positive, level or neutral.

IV. Results **TABLE - 4.1:** AGE DISTRIBUTION

	THE STATE OF THE S				
AGE(YEARS)	PFN	BIPOLAR	TOTAL		
60-65YEARS	9	10	19		
66-70	5	5	9		
71-75	1	2	3		
76-80	3	1	4		
81-85	2	2	4		
TOTAL	20	20	40		

**GRAPH 1:** AGE DISTRIBUTION

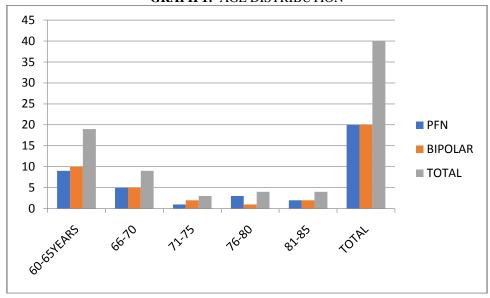

TABLE - 4.2: SEX DISTRIBUTION

SEX	PFN	BIPOLAR	TOTAL
MALE	12	9	21
FEMALE	8	11	19
TOTAL	20	20	40

**GRAPH-2**: SEX DISTRIBUTION

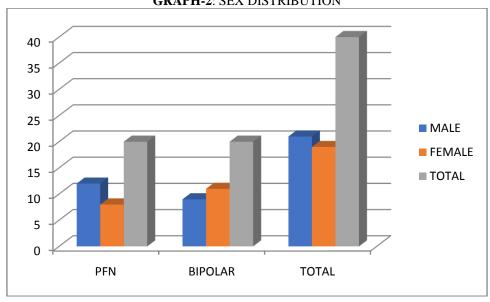

**TABLE – 4.3:** MODE OF INJURY

MODE	PFN	BIPOLAR	TOTAL
RTA	6	3	9
TF	14	17	31
TOTAL	20	20	40

**GRAPH 3**: MODE OF INJURY

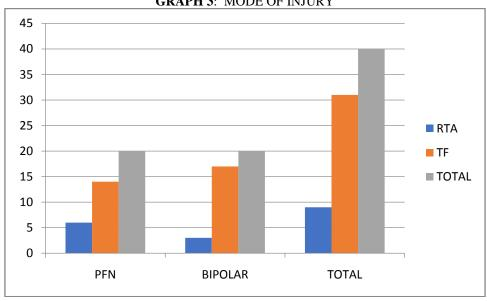

**TABLE – 4.4**: TYPE OF FRACTURE WITH METHOD OF FIXATION

TYPE	PFN	BIPOLAR	TOTAL
T3	11(55%)	12(60%)	23(58%)
T4	9(45%)	8(40%)	17(42%)
TOTAL	20(100%)	20(100%)	40(100%)

**GRAPH 4:** TYPE OF FRACTURE WITH METHOD OF FIXATION

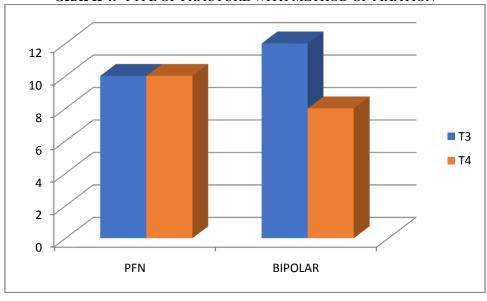

**TABLE – 4.5**: POST-OPERATIVE COMPLICATIONS

POST OPERATIVE	PFN	BIPOLAR	TOTAL
COMPLICATIONS			
WOUND INFECTION	2	3	5
SCREW BACKOUT	2	0	2

**GRAPH - 5: POST OPERATIVE COMPLICATIONS** 

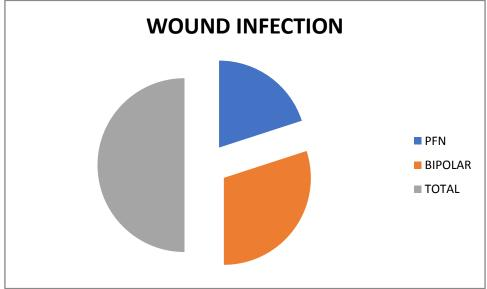

**TABLE** – 4.6: POSTOPERATIVE PAIN

POST OPERATIVE	PFN	BIPOLAR	TOTAL
PAIN			
1	4(20%)	4(20%)	8(20%)
2	10(50%)	10(50%)	20(50%)
3	6(30%)	6(30%)	12(30%)
TOTAL	20(100%)	20(100%)	40(100%)

#### 1-NO PAIN

- 2-MILD PAIN NOT AFFECTING AMBULATION
- 3-MODERATE PAIN AFFECTING AMBULATION REQUIRES ANALGESICS
- 4-SEVERE PAIN, EVEN AT REST, REQUIRES STRONGER ANALGESICS

**GRAPH - 6: POST OPERATIVE PAIN** 

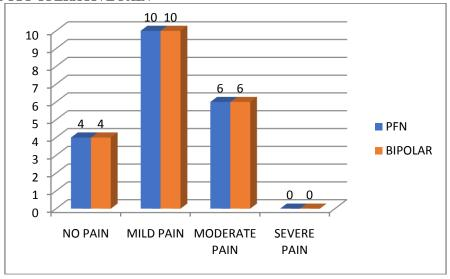

**TABLE – 4**.7: POST OPERATIVE MOBILITY SCORE

METHOD		MEAN+SD	TOTAL
PFN	PRE-OPERATIVE	1.26+/-0.31	20
	POST OPERATIVE	1.63+/-0.65	
BIPOLAR	PRE OPERATIVE	1.05+/-0.23	20
	POST OPERATIVE	2.38+/-0.70	

**GRAPH 7 - POSTOPERATIVE MOBILITY SCORE** 

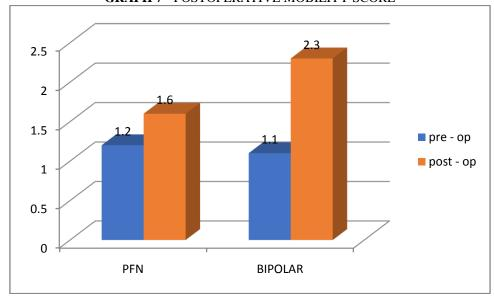

TABLE - 4.8: POST-OPERATIVE SHORTENING

METHOD	MEAN+SD	TOTAL
PFN	1.23+/-0.67	20
BIPOLAR	0.5+/-0.43	20

**GRAPH - 8:** POST-OPERATIVE SHORTENING

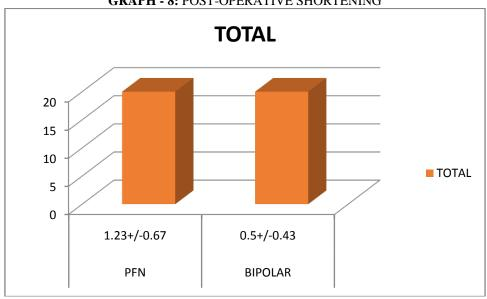

**TABLE – 4.9**: POST OPERATIVE ROM

METHOD	ROM MEAN+SD	TOTAL
PFN	110+/-8.74	20
BIPOLAR	90+/-4.51	20

TOTAL

20
15
10
5
0
110+/-8.74
PFN
BIPOLAR

**GRAPH - 9**: POST-OPERATIVE ROM

TABLE - 4.10: FUNCTIONAL OUTCOME VS TYPE OF FRACTURE: PFN

OUTCOME	TYPE OF FRACTURE		TOTAL
	Т3	T4	
EXCELLENT	3	1	4
GOOD	4	3	8
FAIR	4	4	8
TOTAL	10	10	20

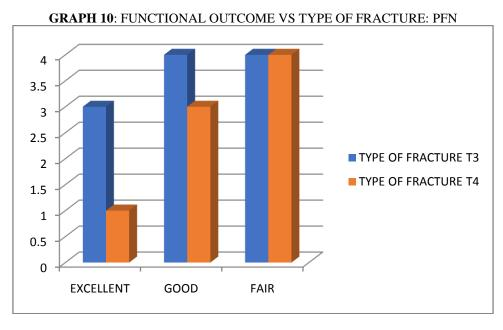

TABLE 4.11: FUNCTIONAL OUTCOME VS METHOD OF FIXATION: BIPOLAR

RESULTS		TYPE	OF	
		FRACTURE		
	T3	T4		
EXCELLENT	4	2		6(30%)
GOOD	6	2		8(40%)
FAIR	2	4		6(30%)
TOTAL	12	8		20(100%)

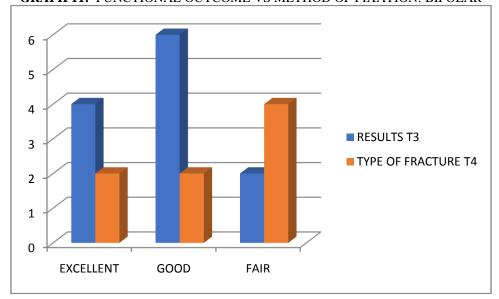

**GRAPH 11:** FUNCTIONAL OUTCOME VS METHOD OF FIXATION: BIPOLAR

## V. Discussion

All our cases were assessed using harris hip score. They were graded as excellent, good, fair, poor and failure. 70% excellent and good results was seen in bipolar group and 60% with PFN group. The mean HHS score was 85.4 in Bipolar group and 83.6 in PFN group.

HARRIS HI	P SCORES in	n various studies
-----------	-------------	-------------------

SERIES	YEAR	BIPOLAR%
Carl johan Hedbeck	2010	79.3
Cadler	1996	72
Nottage	1990	85
Meyer	1981	77
Drinker and Murray	1979	77.5

Yamagata et al reviewed 1001 cases of hip hemiarthroplasty. 682 unipolar and 319 bipolar cases were studied. Patients undergoing Bipolar exhibited higher hip score and lower acetabular erosion rates compared to unipolar prosthesis.<sup>69</sup>

Bochner et al reported their experience with Bipolar hemi-arthroplasties in a consecutive series of 120 hemiarthroplasties. In this group 90 patients were followed for atleast 2 years with 91% being pain free and 92% demonstrating satisfactory power and motion.<sup>70</sup>

Lestrange reviewed 496 patients with Bipolar hemi-arthroplasties for displaced femoral neck fractures and compared them with patients having fixed head prosthesis. He found that the Bipolar prosthesis offered advantages over one-piece designs in terms of stability, decreased acetabular erosion and improved function.<sup>71</sup>

In 1988, cornell et al reported no difference in the functional outcome in a small study including 48 patients with a six month follow up. $^{72}$ 

Calder et al published the results of a study including 250 patients aged 80 years and above with a 2 year follow-up. A higher proportion of patients were found to return to their pre-injury state was found in the unipolar HA group, but no other differences was found with regard to bipolar group. <sup>73</sup>

According to Ong BC, there was no significant difference between the unipolar and bipolar groups <sup>74</sup> Finally in 2003, Raia et al reported the results of a study including 115 patients randomized to a more modern cemented unipolar HA or Bipolar HA with identical stems. At the one-year assessment there were no significant difference between the groups in terms of surgical complications and functional outcome.

# VI. Examples

PROXIMAL FEMORAL NAILING CASE 1: PRE AND POST OP XRAYS

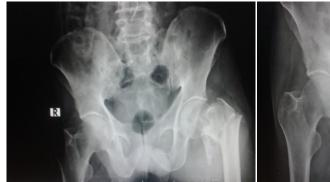

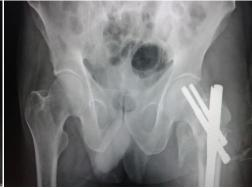

**CASE 2: PRE AND POSTOP XRAYS** 

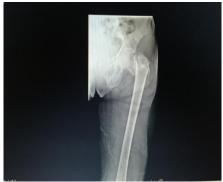

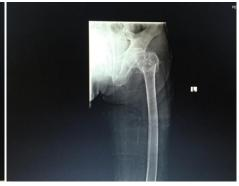

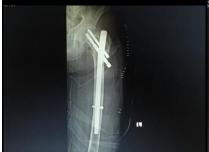

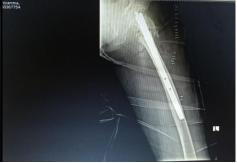

**BIPOLAR HEMIARTHROPLASTY** 

Case 1: Pre and Post-op

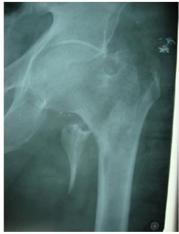

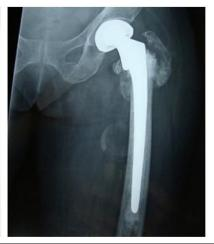

Case 2: Pre and Post-op

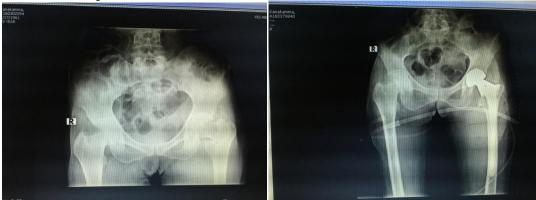

# **COMPLICATION:**

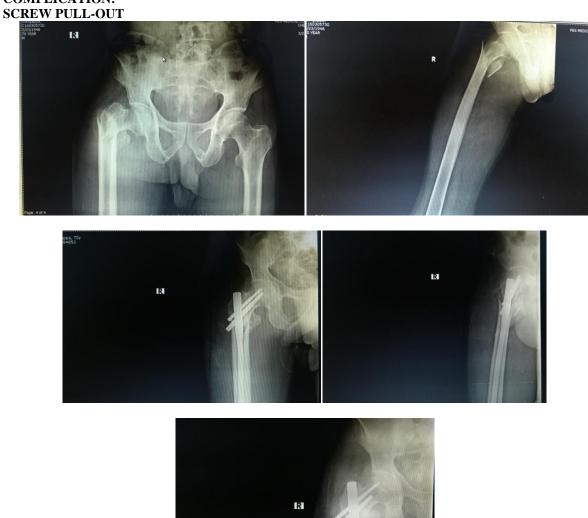

### VII. Conclusion

- Both modalities PFN and Bipolar Hemi-arthroplasty have shown good functional outcome
- Patients treated with PFN(internal fixation) started full weight bearing late compared to hemiarthroplasty, hence functional recovery was delayed in internal fixation group
- Early postoperative HHS was good in patients treated with hemiarthroplasty as compared to internal fixation group but at the end of 1 year scores were comparable
- All inter-trochanteric fractures treated with PFN showed union by 12-16 weeks
- 2 cases showed implant failure due to screw back-out
- Fractures treated with hemi-arthroplasty with bipolar prosthesis showed minimal and acceptable shortening of 1cm
- In Patients treated with hemi-arthroplasty early mobilization was achieved thus avoiding complications of prolonged immobilization and recumbency
- Patients treated with PFN showed better range of mobility, thus proving the fact that biological union and retaining original head of the femur gives better results. However quality of the bone in the form of density and texture dictates the treatment
- Activities of daily living involving squatting and sitting cross-legged are better achieved by biological union
- In patients with higher co-morbidities, poor bone quality, less functional activity and household ambulants, hemiarthroplasty is preferred than PFN.
- Most of the fractures above 60 years were due to trivial trauma
- Small sample size is one of the limitations of our study
- Thus in our study, primary hemiarthroplasty provides stable, pain free and mobile joint with acceptable complication rate as seen in our study. However larger prospective randomized study comparing the use of PFN against primary hemiarthroplasty for unstable intertrochanteric fractures is needed

#### References

- [1] Joseph D.Zuckerman, M.D Hip fracture N Engl J Med 1996;334:1519-1525
- [2] Jenson,J s:Trochanteric fractures.An epidemiological,clinical and biomechanical study,Acta orthop.Scandinavica.supplimentum 188.1981
- [3] Bergman, G. D; winquist, R.A; Mayo, K.A. and Henson, S., JR: subtrochanteric fracture J.A.A.O.S, 194;2:150-156.
- [4] Kovali K.J and Zuckerman J.D:hip fractures, evaluation and treatment of intertrochanteric fractures, J.A.A.O.S, 194;2:150-156.
- [5] Norton.P.L:Intertrochanteric fractures.Clin ortho 1969;66:77-81
- [6] Singh M.Mainj.P.S:Changes in trabecular apttern of the upper end of femur as an index to osteoporosis JBJS 52A:1976:457-467
- [7] Volangenbeck,konig,heygroves,smithpeterson,Johanson,gerhadlungtsher,corpnerneufeld.Nailing of IT fracture.Kyle fractures and dislocations,chapter 23,Gustilo ramon B,Kyle Richard F and Templeman David (eds)Mo Sby,1993;vol 2,783-784.
- [8] Lawsonthorn thomtomplate to nail jesse C Delee Rockwood and Green's fractures in adults. Chapter 18,3<sup>rd</sup> edition 1991, Charles A.Rockwood, David P.Green and Robert W.Bucholz(eds), Lippincott company, vol 2,1481-1651.
- [9] Jewett E L.One piece angle nail for trochanteric fractures. Journal of bone and joint surgery 1941;23;803-810.
- [10] Brittain Lownail. Watson-jones, fractures Journal of bone and joint surgery 1941;23:803-810.
- [11] Murray RC and Frew JFM. Trochanteric fractures of the femur. Journal of bone and joint surgery 1949;31 B:204-219.
- [12] Evans EM.The treatment of trochanteric fractures of the femur journal of bone and surgery 1949;31B:190-203
- [13] Eamestroll-slidegdevice srivastava KP.Textbook pf orthopaedics and trauma kulkarni GS(eds), Jaypee brother medical publishers(P)Ltd, 1999, Vol 3, 2052-2072.
- [14] Pugh WL.A self-adjusting nail-plate for fractures about the hip joint, journal of bone and joint surgery1955;37A:1085-1093.
- [15] Massie WK.functional fixation of femoral neck fractures. Telescoping nail technique. Clinical orthopaedics and related research. 1958;12:230-255
- [16] Dimon JH and hughston JC.Unstable intertrochanteric fracture of the hip.Journal of bone and joint surgery1967;49A:440-450
- [17] Kuntscher G a new method of treatment of pertrochanteric fractures. Proceedings of the royal society of medicine. 1970;63:1120
- [18] Heinman M L.Leicnbach & plunder prosthesis in unstable intertrochanteric fractures.contemp.orthop.5:37:1982.
- [19] Gilberty RP.Bipolar end prosthesis minimizes protrusion acetabuli, loose stems. Ortho review 14:27,1985.
- [20] Dr,Rahul P Mehta comparative study of Treatment of Proximal Femoral Freatures in Elderly Osteoporortic Patients with PFN Vs Cemented Hemiarthroplasty based on pre-operative Treation Reduction and Grade of Osteoporosis-50 cases.
- [21] Metin UZUN,Erden ERTÜRER,Irfan OZTÜRK,senol AKMAN,Faik SECKIN,Ismail Bulent OZCELIK1,Long tern radiographic complications following treatment of unstable intertrochanteric femoral fractures with the proximal femoral nail and effects on functional results(Acta Orthop Traumatol Ture 2009;43(6):457-463.doi:10.3944/AOTT.2099.457)
- [22] Khaldoum sinno,MD.1,Mazen Sakr,MD.2,Julien Girard,MD.,MSc.2,Hassan Khatib,MD.The effectiveness of primary Bipolar arthroplasty in treatment of unstable intertrochanteric fractures in elderly patients(North American Journal of Medical Sciences 2010December,volume 2.No.12)
- [23] KH Sancheti,PK Sancheti,AK Shyam,S Patil,Q Dhariwal,R Joshi,Primary hemiarthroplasty for unstable osteoporotic intertrochanteric fractures in the elderly:A retrospective case series(Indian J Orthop/October 2010/Vol.44/Issue 4)
- [24] F Fogagnolo, MK Furi, C A J Paccola, Intramedullary fixation of pertrochanteric hip surg(2004)124:31-37
- [25] Shin-Yoon Kim, Yong-Goo Kim and Jun-kyung Hwang, cementless calcar-Replacement Hemiarthroplasty compared with intramedullary fixation of unstable intertrochanteric fractures. A prospective, Randomized study (J Bone Joint surg Am 87:2186-2192, 2005. doi:10.2106/JBJS.D.02768)
- [26] Chan K.Casey MD;Gill et al.cemented hemiarthroplasties for elderly patients with intertrochanteric fractures. Clinical orthopaedics and related research. Feb 2000;371:206-215.

- [27] Sohn jm, Jahng JH, HA NK et al primary Bipolar hemiarthroplasty for treatment of unstable intertrochanteric fractures of the femur in elderly patients. Korean fracture soc.jan 2003;16(1):37-44
- Henentjens, P.Casteleyn.et al Treatment of unstable intertrochanteric fractures in elderly patients. Primary Bipolar hemiarthroplasty [28] compared with internal fixation.JBJS-Am-vol.71-A.No.8PP.1214-1225;sept 1989.
- [29] P.Haenjtjens,G.Lamraski et al End prosthetic replacement of unstable comminuted intertrochanteric fracture of the femur in the elderly osteoporotic patients. Clin orthop vol 207, Dec 2005;18&19:1167-1180.
- C Kayali, H. Agus, S Ozluk, C Sanli Treatment for unstable intertrochanteric fractures in elderly patients: internal fixation versus cone [30] hemiarthroplasty(Journal of Orthopaedic Surgery 2006;14(3):240-244)
- [31] Springer berlin,heidel berg et al. Primary bipolar hemiarthroplasty for unstable intertrochanteric fractures in elderly patients international orthop Aug 2002;vol26,No 4(233-237).
- Kiran Kumar G N,Sanjay Meena,Vijaya kumar.N,Manjunath.S,Vinaya Raj.M.K,Bipolar Hemiarthroplasty in Unstable [32] Intertrochanteric Fractures in Elderly: A Prospective Study Clin Diagn Res. Aug 2013; 7(8): 1669-1671. Published online Aug 1, 2013. doi: 10.7860/JCDR/2013/5486.322
- [33] Standring S: Gray's Anatomy: The Anatomical Basis of Clinical Practice, 40th edn. Edinburgh, Churchill Livingstone 2008
- De Lee JC: Fractures and dislocations of the hip. In Rockwood CA Jr, Green DP, eds: Fractures in adults, ed 2, Philadelphia, [34] 1984, JB Lippincott.
- Muller ME, Allgower M, Schneider R, Willenegger I: Manual of internal fixation: techniques recommended by the AO-ASIF [35] group, ed 3, Berlin, 1991, Springer-Verlag.

  Trueta J, Harrison MHM. The normal vascular anatomy of the femoral head in adult man. J Bone Joint Surg (Br ). 1953; 35:442-
- [36]
- [37] Crook HV. An atlas of the arterial supply of the head and neck of the femur in man.ClinOrthop. 1980; 152:17-27.
- Syndes mologia sive Historia Ligamentorum Corporis Humanigua in See undum.[38] WeithrechtJ. ObservationesAnatomicasConcinnavitetFigurisadObjectaReentiaAdumbratisIllustravit. PetropoliTypogrAcad Sci. 1742; 139-141.
- Chung SMK. The arterial supply of the developing proximal end of the human femur. J Bone Joint Surg(Am).1976; 58:961-965
- JWW, Lacey IT, Schwartz RP. A study of the gross anatomy of the arteries supplying the proximal portion of the femur and the [40] acetabulum.J Bone Joint Surg (Am).1950; 32:856-865.
- [41] Kenneth J.Koval, Robert V.Cantu. Intertrochanteric Fractures In: Robert W. Bucholz, James D. Heckman, Charles M.Court-Brown eds.Fractures in Adults, vol 2,7th ed. Philadelphia; Lippincott Williams &ilkins, 2010.p. 1597-1640.
- [42] Hopkinson- Woolley JA, Parker MJ. Fractures of the hip: does the type of fall really affect the site of fracture. Injury. 1998; 29(8):585-587.
- Iraqi AA. "External fixation in Trochanteric fractures in the Elderly". Indian Journal of Orthopaedics 2001, 35(2): 31-33 [43]
- [44] Watson Jones. "Injuries of the thigh", chapter 30 in Watson-Jones Fractures - and Joint Injuries, 6th Edition; vol 2; 999-1003
- 45 Harold. B, Boyd M.D, Lawernce. L, Griffin M.D. Classification and Treatment of Trochanteric fractures. Arch surgery.1949; [45] 58(6): 853-866
- Michael R. Baumgartner and Thomas F. Higgins. Chapter 38 in Rockwood and Green's "Fractures in Adults" 5th' Edition; vol 2; [46] 1579-1594
- [47] David G, Lavelle. Fractures and dislocations chapter-52 in Campbell's Operative Orthopaedics, 11th edition.vol-3 pages; 3237-
- [48] Singh M, Nagrath AR, Maini PS. Changes in trabecular pattern of the upper end of the femur as an index of osteoporosis. J Bone Joint Surg.1970; 52(A):457-467.
- [49] Koval KJ, Aharonoff GB, Rokito AS, Lyon T, Zuckerman JD. Patients with femoral neck and intertrochanteric fractures: Are they the same? Clinc Orthop.1996; 330:166-172.
- [50] Sudhir S Babhulkar. Management of trochanteric fractures. Indian Journal of Orthopaedics. 2006; 40(4):210-218.
- Ranjeetesh Kumar, R.N.Singh, B.N.Singh. Comparitive prospective study of proximal femoral nail and dynamic hip screw in [51] treatment of intertrochanteric fracture femur. Journal of Clinical Orthopaedic and Trauma. 2012; 3:28-36.
- Baumgaertner MR, Curtin SL, Lindskog DM, Keggi JM. The value of Tip- Apex distance in predicting failure of fixation of [52] peritrochanteric fracture of the hip.J Bone Joint Surg (Am).1995; 77:1058-1064.
- [53] Pelet S, Arlcttaz Y, Chevalley F. Osteosynthesis of pertrochanteric and subtrochanteric fractures with 900 blade plate versus Gamma nail-A randomized prospective study. SWISS-SURG 2001; 7(3); 126-33.\
- Halder SC: The gamma nail for peritrochanteric fractures. J Bone Joint Surg (Br). 1992; 74-B:340-344.
- Mohamed M N, Harrington J, Heam TC. Biochemical analysis of Medoffs sliding plate. J Trauma. 2000; 48(I); 93-100. [55]
- [56] Reynders PA, Stuyck J, Rogers RL, Broos PL. Subtrochanteric fractures of the femur treated with Zickel nail. Actaorthop Be1g. 1994; 60(1):129-33.
- [57] K.S. Leung, W. S. SO, W. Y. Shen, P. W. Hui. Gamma Nails and Dynamic Hip Screws for Peritrochanteric Fractures. A Randomised Prospective Study in Elderly Patients. J Bone Joint Surg (Br). 1992 May; 74 (3):345-351.
- McKibbin B. The Biology of fracture healing in long bones. J Bone Joint Surg (Br).1978; 60 (2):150-62.
- [59] Valverde J A, Alonso M G, Porro J G, Rueda D, Larrauri P M, Soler J J. Use of the Gamma nail in the treatment of fractures of the proximal femur. ClinOrthop 1998; 350:56-61.
- Simmermacher RKJ, Bosch AM, Van der Werken C. The AO/ASIF proximal femoral nail (PFN): A new device for the treatment of [60] unstable proximal femoral fractures. Injury.1999; 30:327-332.
- [61] Domingo LJ, Cecilia D, Herrera A, Resines C. Trochanteric fractures treated with a proximal femoral nail. Intorthop.2001; 25:298-
- [62] Baumgaetner MR, chrostowski JH, Levy RN. Intertrochanteric hip fractures. In: Browner BD, Levine AM, Jupiter TB, Trafton PG,eds.skeletal trauma vol 2.Philadephia:WB saunders,1992:1833-1881
- [63] Hunter GA. The results of operative treatment of trochanteric fractures of the femur. Injury 1975;6:202-205.
- [64] Koot VCM, Kesselaer SMMJ, Clevers GJ, Hooge P, Weits TW, Evaluation of singh index for measuring osteoporosis. JBJS 1996;78B:831-834.
- White BL, Fisher WD, Laurin CA. Rate of mortality for elderly patients after fracture of the hip in the 1980's JBJS 1987;69A:1335-[65]
- [66] .Dahl E.Mortality and life expectancy after hip fractures.Acta Orthop scand.1980;51:163-70
- Saudan M, Lubbeke A, Sadowski C, Riand N, Stern R, Hoffmeyer P. Pertrochanteric fractures: is there an advantage to an intramedullary nail? A randomized, prospective study of 206 patients comparing the dynamic hip screw and proximal femoral nail. J Orthop Trauma.2002;16:3 86-3 93

- [68] Menezes, Daniel FA, Gramulin A, Bruno. Is the proximal femoral nail a suitable implant for treatment of all trochanteric fractures? Clin Orthop. 2005;439:221-7
- [69] Yamagata M,Chao EY,Ilstruo DM,et al,Fixed head and Bipolar head endoprosthesis. A Retrospective clinical and roentgenographic study J.Arthroplasty,1987;2:327-41.
- [70] Bochner RM,Pellicci PM,Lyden JP.Bipolar hemiarthroplasty for fracture of the femoral neck.Clinical review with special emphasis on prosthetic motion.JBJS Am 1988;70:1001-10
- [71] LestrangeNR.Bipolar arthroplasty for 496 hip fractures.Clin Orthop 1990;251:7-19
- [72] cornell CN,Levine D,O'Doherty J,Lyden J.Unipolar versus Bipolar hemiarthroplasty for the treatment of femoral neck fractures in the elderly.Clin Orthop Relat Res 1998;348:67-71
- [73] Calder SJ,Anderson ĜH,Jagger C,Harper WM,Gregg PJ.Unipolar or bipolar prosthesis for displaced intracapsular hip fracture in Octogenarians:a randomized prospective study JBone joint surg Br 1996;78:391-394
- [74] Ong BC,Maurer SG,Aharonoff GB,Zukerman JD,Koval KJ.Unipolar versus Bipolar hemiarthroplasty:functional outcome after femoral neck fracture at a minimum of thirty-six months of follow up.J Orthop Trauma.2002;16(5):317-322
- [75] Raia FJ,Chapman CB,Herrera MF,Schweppe MW,Michelsen CB,Rosenwasser MP.Unipolar or bipolar hemiarthroplasty for femoral neck fractures in elderly clin Orthop Related Res 2003;259-265

Dr. Ganta Varaprasad1. "Clinical And Functional Outcome Between Proximal Femoral Nailing And Cemented Hemiarthroplasty In The Management of Elderly Patients With Intertrochanteric Fractures – A Comparative Study." IOSR Journal of Dental and Medical Sciences (IOSR-JDMS), vol. 17, no. 3, 2018, pp 85-97

DOI: 10.9790/0853-1703118597 www.iosrjournals.org 97 | Page