# Calcified Cephalohematoma 02 cases report

K. Janati Idrissi, A. Lahlou Mimi, Y. EL Hassani, M. Haloua, B. Alami, Y. Lamrani Alaoui, M. Maaroufi, M. Boubbou

Pediatric Radiology department Hassan II University Hospital Fez- MOROCCO

#### Abstract:

Cephalohematoma is a collection of blood between the skull and the periosteum, this diagnosis remains rare compared to other collections and cranial masses in the new-born. This report describes two cases of 02 new-borns presenting with cephalohematoma since birth which was initially soft firm to palpation but later became hard and calcified after few months. The CT confirms the diagnosis and accurate type of cephalhematoma. While the exact incidence is not known, large calcified cephalohematoma is rarely reported in the literature. We discuss here the definition of cephalhematoma, the classifications describe in the literature and certainty's diagnosis of cepalhematoma.

Date of Submission: 13-12-2018

Date of acceptance: 28-12-2018

# I. Introduction

Cephalohematoma is a collection of bloodbetween the skull and the periosteum. Unlike as caput succedaneumin the seat is subcutaneous and extraperiosteal. These hematomas known astumorcraniisanguineus[1] are caused bytrauma associated with instrument assisted vaginalbirth and are usually apparent within one to three days after birth. The majority of cephalohematomasspontaneously resorbed within one month of life [2].Beyond this time, the calcification of the hematomaoccurs as bone is deposited under the lifted pericranium[3]. While the exact incidence is not known, largecalcified cephalohematoma is rarely reported in theliterature[2, 4, 5].

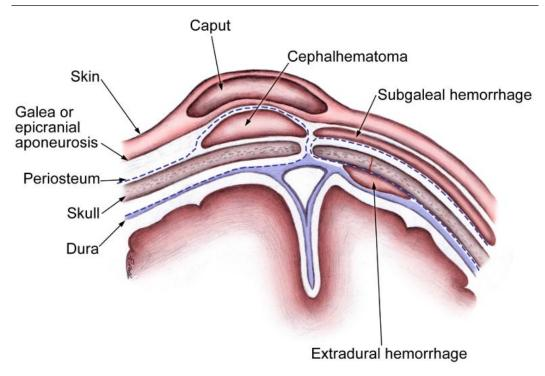

Figure 1: This schemas shows the different between cephalhematoma, caput succedaneum and other cerebral sanguineous collection

# II. Results

# Case 1:

New-born of 02 months, antecedents with a dystocicdelivery, presented with a hard-globular swelling over the left parietal region at the birth, the clinical examination finds a left parietal mass fixed and soft firm to palpation, measuring 05 cm, and therefore a caput succedaneumwas initially mentioned.

A few weeks later, this tumefaction remained stable and becoming hard, a CT scan of brainso as to precise the nature of this mass.

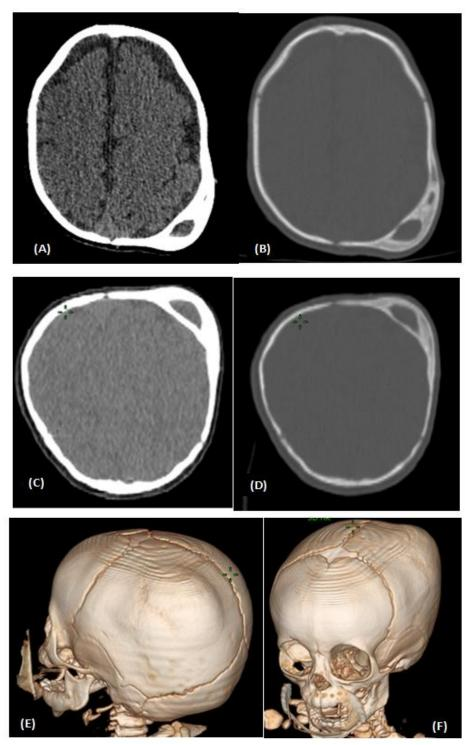

**Figure 2:**CT scan of brain: Axial (A, B) coronal (C, D) and 3D reconstruction (E, F): showing a left parietal tumefaction, hypodense, non-enhancing encased by bone measuring 40x18 mm compatible with calcified caphalhematoma

#### Case 2:

05 months without a particular history, presenting a cranial tumefaction evolving since birth, the clinical examination finds a mass subgaleal right parietal, hard on palpation Cerebral CT has been indicated to characterize the mass

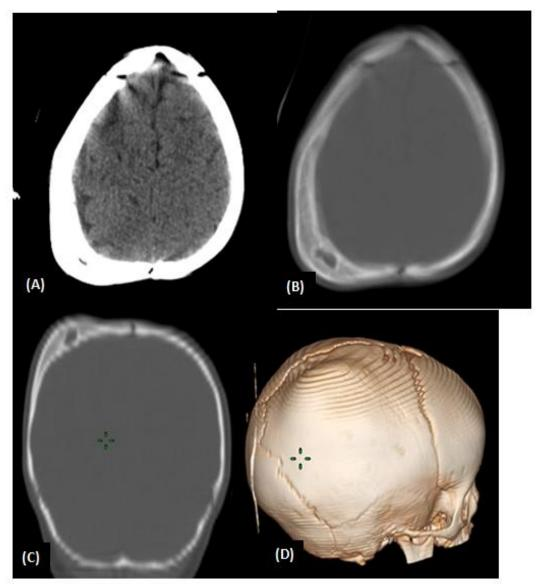

**Figure 3:** CT scan of brain: axial (A, B) coronal (C) and 3D recontruction (D): showing the Presence of a thickening of the right parietal cranial vault arriving at 15 mm of maximum thickness siege of a central gap surrounded by calcification measuring 12x6,5 mm

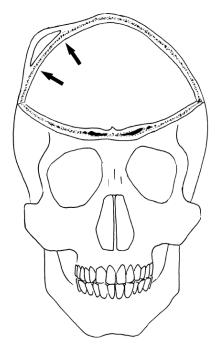

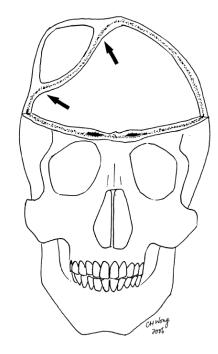

Type 1 Calcified Cephalohematoma

Type 2 Calcified Cephalohematoma

**Figure 4**; Calcified cephalohematomas were classified as Type 1 or Type 2; Type 1 calcifiedcephalohematoma has a non-depressed inner lamella with no encroachment into the cranial vault space (arrows). Type 2 has an inner lamella that is depressed into the cranial vault space (arrows).

#### **III. Discussion**

Cephalohematoma results from a obstertical trauma duringchild birth which lifts the scalp including the pericranium of the skull bone, tearing delicate vesselsthat traverse through the bone into the scalp.

Theincidence of cephalohematomas has been reported to range from 0.2 - 3% of all birth [3,8,9] In a series of 126patients, **Ingram and Hamilton [8]** noted the mostcommon site of involvement was the **parietal bone (88%).** The remaining 12% involved the occipitalbone.

The majority of cephalohematomas spontaneously resorb by one month of age[1,2,3,10].

In caseswhere the hematoma failed to resorb, progressive subpericranial osteogenesis results in a calcified cephalohematoma.

The incidence of calcification of cephalohematoma has been reported to occur in 3-5% of all cephalohematomas [11] sufficiently large, the hematoma can depress the pliable neonatal skull, causing it to encroach into the cranial vaultspace as the cephalohematoma expands.

We classified calcified cephalohematoma according to "Wong et al" into two types: Types 1 and 2, with the distinguishing feature being the contour of the inner lamella in relation to the surrounding normal cranial vault

In our series, case 01 compatible with type 2 of calcified cephalhematoma and case 2 compatible with type 1.

CT imaging is necessary for the positive diagnosis of calcifying cephalohematoma, and also to exclude other differential diagnoses [12-14] as well as foroperative planning in the selection of appropriate reconstructive technique.

Theremay be a variable thinning of the underlying calvarium. CT is the definitive standard for assessment of calcified cephalohematomas. CT features include a uniformly homogenous, hypodense, non-enhancing core encased by bone. CT scanfeatures that should be noted in the selection of technique for reconstruction include: the type of calcified cephalohematoma (Type 1 versus Type 2), the thickness of the inner and outer lamellas compared with the normal calvarium and the contour of the inner lamella.

If performed, magnetic resonance imaging(MRI) will show a bright (high) signal on the T1 weighted image and on the T2 images demonstrate apredominantly high signal with mild heterogeneity. This is characteristic for the presence of methemoglobinand indicates that the lesion was secondary tohemorrhage rather than an intra-osseus tumor [12-14]. The diagnosis will be evident at operation when thelesion is opened, revealing an organized hematomawithin its core. Histological examination should bedone as the final confirmation.

When considering surgical correction, the appropriate technique depends on the type of calcified cephalohematoma as described above. In general, Type 1 lesions tend to be smaller calcified lesions with minimal elevation above the skull. [11.15].

Larger cephalohematomas, as those cases reported here, tend to protrude higher above the skull and at the same time push the pliable inner lamella into the cranial vault and are thus Type 2 lesions. For Type 1 calcified cephalohematoma, the pericranium is opened on the outer lamella is separated from the inner lamella either with a drill bit or an osteotome.

The organized hematoma within its core is removed. The inner lamella is smoothed with a burr and bleeding is stopped with bone wax. It is not necessary to enter the cranial cavity. For Type 2 calcific cephalohematoma however, a craniectomy and cranioplasty is necessary to elevate the inner lamella to restore normal skull contour and intracranial volume.

Two techniques are available to achieve this and these were described above. The selection of surgical technique for calvarial reconstruction between the flip-over bull's-eye technique and the cap radial craniectomy technique depends on the preoperative evaluation of CT scans and intraoperative findings. CT scan serves as a useful guide.

The ultimate decision should be made intraoperatively after confirming the thickness, robustness and contour of the inner and outer lamellas. If the thickness and convexity of the inner lamella is satisfactory, the flip-over bull's-eye technique is an excellent reconstructive option. The cap radial craniectomy technique can be used with excellent result in cases that do not fulfill these criteria.

#### **IV. Conclusion**

Calcification is not an infrequent complication of cephalohematomas, Awareness and a cleartreatment protocol are important for an optimaloutcome. Surgical options depend on the type of calcified cephalohematoma and an excellent outcome can be achieved with appropriately selected technique.

# References

- [1]. Petersen JD, Becker DB, Fundakowski CE, Marsh JL, Kane AA (2004) A novelManagement for calcifying cephalohematoma. PlastReconstrSurg 113: 1404-1409.
- [2]. Bruce DA (2000) Cephalohematoma and subgaleal hematoma. In: Wilkins RH,Rengachary SS (Eds) Neurosurgery.
- [3]. Firlik KS, Adelson PD. Large chronic cephalohematomawithout calcification. PediatrNeurosurg 1999; 30:39Y42
- [4] Dammers R, ter Laak-Poort MP, Maas AI: Neurologicalpicture. Armouredbrain: Case report of asymptomaticcalcifiedchronicsubduralhaematoma. J NeurolNeurosurgPsychiatry 78:542-543, 2007
- [5]. Daglioglu E, Okay O, Hatipoglu HG, Dalgic A, Ergungor F:Spontaneous resolution of calcified cephalhematomas ofinfancy: Report of two cases. Turk Neurosurg 20:96-99, 2010
- [6]. Kaufman HH, Hochberg J, Anderson RP, et al. Treatment of calcified cephalohematoma. Neurosurgery 1993; 32:1037Y1039
- [7]. Chung HY, Chung JY, Lee DG, et al. Surgical treatment of ossified cephalohematoma. J Craniofacial Surg 2004; 15:774Y779
- [8]. Mobbs RJ, Gollapudi PR, Fuller JW, Dahlstrom JE, ChandranNK. Intradiploic hematoma after skull fracture: case reportand literature review. SurgNeurol 54:87-91, 2000
- [9]. Silverman FN, Byrd CR, Fitz CR. The Skull: Traumatic Lesions, 9th ed. St. Louis, Mo: Mosby, 1993
- [10]. 6. Martinez-Lage JF, Lopez F, Piqueras C, Poza M: Iatrogenicintradiploicmeningoencephalocele. Case report. J Neurosurg87:468-471, 1997
- [11]. Bruce DA. Cephalohematoma and subgaleal hematoma. In: Wilkins RH, Rengachary SS, eds. Neurosurgery, 2nd edition, vol 2. New York: McGraw-Hill, 2739Y2740
- [12]. Huvos AG. Bone Tumors: Diagnosis, Treatment and Prognosis. Philadelphia, Pa: WB Saunders Company, 1979
- [13]. Chung HY, Chung JY, Lee DG, et al. Surgical treatment of ossified cephalohematoma. J Craniofacial Surg 2004;15:774Y779
- [14]. Panchal J, Uttchin V. Management of craniosynostosis. PlastReconstrSurg2003;111:2032Y2048
- [15]. Fuch HE. Benign tumors of the skull, including fibrous dysplasia. In: Winn HR, ed. Youmans neurological surgery, 5th ed, vol 3. Philadelphia: WB Saunders, 3717Y3718

K. Janati Idrissi. "Calcified Cephalohematoma 02 cases report."." IOSR Journal of Dental and Medical Sciences (IOSR-JDMS), vol. 17, no. 12, 2018, pp 09-13.

\_\_\_\_\_