A Prospective Study on Efficacy of Various Dressings in the Management of Diabetic Foot Ulcers

Govind Jayan

Corresponding Author: Govind Jayan

Abstract: Diabetic foot ulcer is a historically important disease which has been managed in myriad ways over the ages. Dressings form an important aspect of the treatment protocol. Here efficacy some of the newer dressings-namely collagen, alginate, topical hydrogel were compared with that of the conventional saline dressing. The study was done over a period of 6 months from March to October 2016 among 100 consenting diabetic foot ulcer patients admitted to Govt.Rajaji Hospital, Madurai. It was found out that patients in the collagen group had faster development of granulation tissue, shorter hospital stay and overall better healing. Even though the search for the ideal dressing material continues, among the materials studied here collagen appears superior.

Date of Submission: 02-01-2018 Date of acceptance: 22-01-2018

I. Introduction

Chronic Ulcers pose significant and challenging health as well as economic problems, as it needs long term surgical and nursing care whether it is á Burn wound, Diabetic ulcer, Decubitus ulcer, or even otherwise. Ulcers are also susceptible to complications like infection and thus sepsis and limb loss. Management of chronic ulcers require dressing, many times a day. The aim of dressing is to protect from contamination, infection and injury, absorption of drainage from the ulcer, and immobilization of the wound. Many agents have been used according to interest like saline, Betadine, Dakin's Solution, Acriflavin, Bactatin and various antibiotic solutions.

II. Aims And Objectives

To compare efficacy of following dressings in management of diabetic foot ulcer:

- 1. collagen dressing
- 2. alginate dressing
- 3. topical hydrogels
- 4. conventional saline dressing

2.1 Inclusion Criteria

- 1)All the patients admitted in general surgical ward, aged more than 18 years with diabetic foot ulcer.
- 2) Patients consented for inclusion in the study according to the designated proforma
- 3)Size of the ulcer: 2-50 cm2,upto wagner grade 2

2.2 Exclusion Criteria

1)patients having severe infection(wagner grade 3 and above)

2)size of ulcer>50 cm2

3) patients not consented for inclusion in the study

4)patients with peripheral vascular disease as identified by abi(ankle-brachial index) measured using hand held doppler

III. Materials And Methods

3.1 Design Of The Study

This study is a prospective parallel group and comparative trial among patients admitted with foot ulcer in General Surgery wards in Madurai Medical College, Madurai. The number of patients included in the study was 100, Out of which 25 where in each group. Study duration was 6 months. (March 2016 – October 2016)

3.2 Materials Used

Normal Saline, Collagen sheet, Alginate, Topical Hydrogel

IV. Observation And Results

Duration of Diabetes MellitusIt is observed in our study most of the patients presented with Diabetes Mellitus of duration with Mean \pm SD of collagen group 7.52 \pm 6.734,alginate group 8.80 \pm 5.635,hydrogel group 7.64 \pm 6.291,saline group 10.28 \pm 5.41, thus showing long duration of diabetes mellitus patients are prone for diabetic Foot Ulcers.

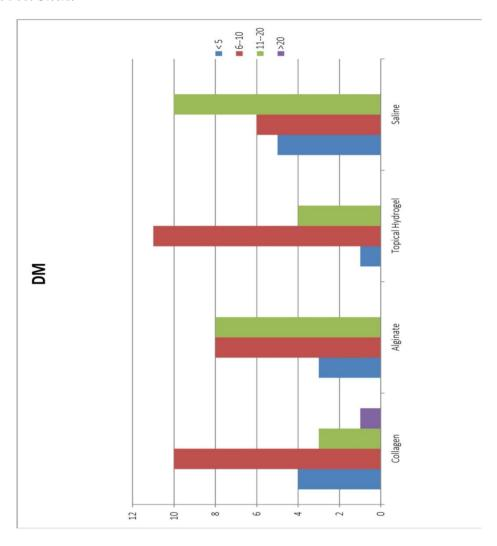

3.3 MPresence of Necrotic Tissue Or Slough

The number of patients with no necrotic tissue are significantly higher in the test group at 3rd week follow up (P < 0.001), at 4th week (P < 0.001), at 5th week (P < 0.001), at 6th week (P < 0.001) and at the 7th week (P < 0.001) when compared to control group as per the Chi-square/ Fisher Exact test.

	COI	LAG	ALGINATE						TOPICAL HYDROGEL						SALINE									
study period	1	2	3	4	5	6	1	2	3	4	5	6	1	2	3	4	5	6	1	2	3	4	5	6
Base line	13	6	6				11	9	5				14	6	5				14	7	4			
lst week	12	2	4	3	4		9	10	4	2			15	6	4				11	10	2	2		
2nd week	2	10	2	3	3	5	3	8	8	3	1	2	2	11	3	2	2	5	5	8	8	2		2
3rd week	2	7	3	2	3	8	1	5	5	4	6	4	1	8	4	3	2	7	2	4	7	6	3	3
4th week			10	2	2	11		1	4	6	4	10			11	2	3	9		2	2	9	6	6
5th week			4	6	2	13				5	8	12			3	8	2	12				4	11	10
6th week				4	6	15				1	6	18				3	8	14				2	8	15
7th week					4	21				1	4	20					3	22				2	2	21

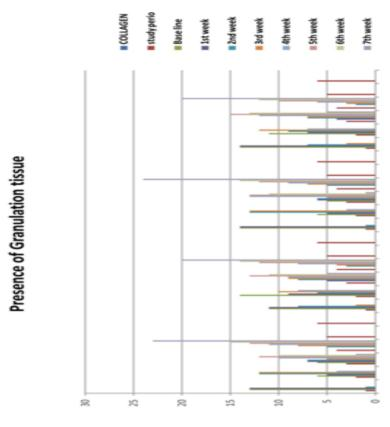

V. Conclusion

- 1. The study was done to give an insight to the depth of ulcer foot management, as it has become a foremost problem in recent era.
- 2. The goal of this study was to enhance the wound / ulcers to be devoid of necrotic tissue and debris and to remove the senescent cells from the wound bed using various dressings and preparing the wound for a healthy bed of granulation tissue to promote a rapid healing.
- 3. This is achieved best in our study by using collagen dressing for ulcers which is proved to be highly effective in reduction of slough, promoting granulation tissue formation and re epithelisation
- 4. Collagen dressing proved to be significantly effective in wound bed preparation in comparison with conventional treatment with normal saline.

References

- [1]. Gibbons GW. The diabetic foot: amputations and drainage of infection. JVasc Surg.1987;6(5):791-793
- [2]. Schmidt RJ (1986) "Alginate dressings". Pharmaceutical Journal 236: 36-37
- [3]. Jones V (1999) "Alginate Dressings and Diabetic Foot Lesions". The Diabetic Foot 2(1): 8-14
- [4]. SarkarPK.Ballantyne S.Management ofLeg Ulcer.Postgrad Med Journal 2000;76: 674-682
- [5]. Higgins KR, Ashry HR. Wound dressing and Topical Agents.ClinPodiatr Med Surgery 1995; Jan; 12 (1): 31-40.
- [6]. Martindale. The complete drug reference. Published by Pharmaceutical Press. Thirty three edition 2002; Page 597.
- [7]. Moore OA, Smith LA, Campbell F, Seers K, McQuay HJ, Moore RA. Systematic Review of the use of collagen as a Wound Dressing.BMC Complement Altern. Med. 2001;1:2.
- [8]. Molan PC, Betts JA. Clinical usage of Biatain Alginate as a wound dressing: An update. J Wound Care. 2004; 13:353–6.
- [9]. Efem SEE. Clinical observations on the wound healing Properties of hydrogel. Br J Surg 1988; 75:679-681
- [10]. Subrahmanyam M. Topical application of hydrogel in Treatment of Burns. Br J Surg 1991; 78(4):497-498
- [11]. Subrahmanyam M. A prospective Randomised Clinical and Histological Study of Superficial Burn Wound healing with collagen and Silver Sulfadiazine. Burns 1998; 24(2):157-161
- [12]. Peter LW, Roger W, Mary D, Lawrence HB. Grays Anatomy. 39th Ed. London: Churchill Livingstone; 2005.
- [13]. Richard S Snell. The foot. In clinical anatomy for medical Students. 7th Ed. NewYork: Lippincott Williams and Wilkins 2004.
- [14]. www.emedicine.com. Skin Anatomy: April, 12, 2005
- [15]. Young B, Heath J.W. Wheather's 'Functional Histology'. 4th Edition Churchil Livingstone (London). 2000

Govind Jayan" A Prospective Study on Efficacy of Various Dressings in The Management of Diabetic Foot Ulcers." IOSR Journal of Dental and Medical Sciences (IOSR-JDMS), vol. 17, no. 1, 2018, pp. 53-55