Morphological Variations in Right Human Lungs in Rajasthan: A Cadaveric Study

Dr. Pratima Jaiswal¹,Dr. Tasneem Koser²,Dr. William Masih³,Dr. Kunj Bihari Rathore⁴

> ¹Professor & Head, Department of Anatomy, Govt. Medical College, Kota (Raj.) ²P.G. Resident, Department of Anatomy, Govt. Medical College, Kota (Raj.) ³Associate Professor, Department of Anatomy, Govt. Medical College, Kota (Raj.) ⁴Senior Demonstrator, Department of Anatomy, Govt. Medical College, Kota (Raj.)

Abstract:

Introduction: The fissures in lung enhance uniform expansion. These fissures may be complete, incomplete or absent. A detailed knowledge of variation of classical and accessory fissures is neccessary for cardiothoracic surgeons and radiologist.

Aims of study: There were few studies done on gross anatomical specimens so the cadaveric study was done to know every morphological details and variation in fissures, lobes & hilar structures of Right lung. Material and Methods: Formalin fixed adult cadaveric lungs of right side (55) were studied in Department of Anatomy Government Medical College Kota. The specimens having any pathological lesion or damage during removal were excluded from the study. Details of morphology of right lung were recorded and variations were noted and photographs taken. The anatomical classification proposed by Craig & Walker was followed to determine completeness of fissures.

Results: Classically complete oblique fissure was found in 40% (22) of lung specimens. 58%(32) were incomplete either at its beginning or at its end or both. Accessory fissure was found in 5.45%(3) lungs ,out of which 3.63%(2) were superior fissure and 1.81% (one) inferior accessory fissure. Variations of hilar structures were observed.

Conclusion: Results and comparison with previous studies shows wide range of variations in morphological pattern of lungs among different populations. Knowledge of such variation and frequency of occurrence in a regional population might help to clinician and radiologist to exactly diagnose, plan and modify a surgical procedure.

Keywords: Lung, Lobe, Fissures, Accessory Fissure, Variations

I. Introduction

The lungs are essential organs of respiration situated in thoracic cavity on either side of heart and other mediastinal contents¹. Each lung developed from lung bud arising from distal end of laryngotracheal tube. The tube bifurcates into two bronchi, surrounded by splanchopleuric mesoderm, subsequently it developed into three lobes on right side and two lobes on left side divided by fissure². The Right lungs is broad and heavier than left lung. The two fissures oblique and horizontal divide it into three lobes namely upper, middle, lower¹. The oblique fissure cross obliquely on costal surface and reaches inferior border then turns upward on medial surface below the hilum. It cuts the vertebral border at the level of fourth or fifth thoracic spine.¹ The horizontal fissure starts from oblique fissure and runs horizontally crossing costal surface to anterior border and then reaches to hilum. Thus separates a wedge shaped middle lobe from upper lobe. The fissures may vary in the degree of completeness. Complete fissures show continuity of lobes at their bottom by the parts of bronchial tree and blood vessels. In the region of incomplete fissures the adjacent lobes are connected by pulmonary tissue as the fissure fails to reach the hilum.³ Lungs expand uniformly due to presence of fissures therefore used as landmarks in identifying lesions and performing segmental lung resections.⁴ Although the fissures & their pattern has been studied in few population but ,hilar structure variations have not been studied.⁵ Accessory fissures of varying depth may be present which limits abnormal lobes or bronchopulmonary segment.³The position of lobes and fissures is useful in locating the bronchopulmonary segments which is significant both anatomically and clinically. A good knowledge of the variations in the lobes and fissures of the lungs is required for radiologists for accurate radiological interpretation and so for cardiothoracic surgeons for the appreciation of lobar anatomy and thus locating the bronchopulmonary segments while performing segmental resections or pulmonary lobectomy.⁶ Therefore this cadaveric study was undertaken to report the prevalence of variations in lung fissure, lobes and hilar structures in Rajasthan population.

II. Material And Methods

With prior permission from Institutional ethical committee and HOD of the Department of Anatomy and Forensic medicine, Government Medical College, Kota. This cadaveric study was carried out in Department of Anatomy Government Medical College, Kota and other medical colleges of Rajasthan. Formalin fixed adult cadaveric lungs of right side (55) were studied. The specimens having any pathological lesion or damage during removal were excluded from the study. Details of morphology of right lung were recorded and variations were noted and photographs taken. The anatomical classification proposed by Craig & Walker⁷ was followed to determine completeness of fissures. The depth of oblique fissure was noted by introducing a rigid probe perpendicular to the surface of the lung and then measuring it to the nearest millimeter, at three sites. Maximum depth obtained either at upper end, lower end or in the floor of the fissure throughout its length was recorded. In the specimens where the oblique fissure was found incomplete, the obliterated distances were measured from the nearest point of the hilum.Data thus obtained were analyzed by Microsoft excel software.

III. Results

Classically complete oblique fissure was found in 40% (22) of lung specimens (55 right sided).Only 30.91%(17) belonged to Grade I variety. In 1.81%(1) of lungs specimen, no oblique fissure was found, rest 58%(32) were incomplete either at its beginning or at its end or both .The mean length of oblique fissures were 24.21 ± 6.57 cm when all the lungs with oblique fissure were considered. Average depth of oblique fissure was 4.99 ± 2.07 cm. In one right lung both oblique & horizontal fissure were completely absent belonging to Grade IV variety (Fig-2). Horizontal fissure was completely absent in 12.72% (7). In specimens where horizontal fissure was present, 40% (22) were incomplete. Accessory fissures were found in 5.45%(3) lungs ,out of which 3.63%(2) were superior fissure and 1.81% (one) inferior accessory fissure .Only one right lung specimen had accessory fissure. It was transversely placed above the horizontal fissure, around 2.8 cm in length, was of incomplete Grade III variety (Fig 3). Oblique fissure was found to be deepest near the middle on the costal surface in majority of cases; in very few specimens it was deepest at either ends. The depth of the fissure was not uniform even in a single specimen. This pattern shows that the fusion of prenatal fissure starts from its either ends and then meet in the middle. Only one right lung showed lobe of azygos vein.

		1		υ	U
Side of lung	Lung fissure	Grade I	Grade II	Grade III	Grade IV
Right (n=55)	Oblique	17(30.91%)	05(9.09%)	32(58.18%)	01(1.81%)
	Horizontal	20(36.6%)	6(10.9%)	22(40%)	07(12.72%)

Table1: Incidence of Oblique and Horizontal Fissures of Right Lung

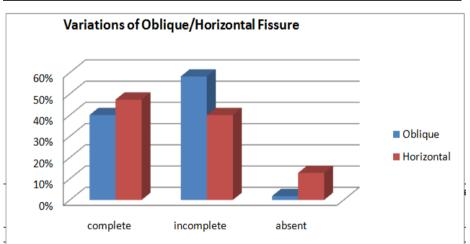

Fig 1: Shows variation of Oblique/Horizontal Fissure of Right lung

Right lung (n=55)	Number of specimens (%)
Complete oblique fissure with complete horizontal fissure	10 (18.18)
Complete oblique fissure with incomplete horizontal fissure	09 (16.36)
Complete oblique fissure with no horizontal fissure	03 (05.45)
Incomplete oblique fissure with incomplete horizontal fissure	13 (23.63)
Incomplete oblique fissure with complete horizontal fissure	16 (29.09)
Incomplete oblique fissure with no horizontal fissure	03 (05.45)
Absent oblique fissure and absent horizontal fissure	01 (01.81)

Table 2.	Relationshins	between OF a	nd HF of Right L	inos
I abic 4.	Relationships	Detween OF a		unes

Highest percentage of incomplete OF with complete HF was found in our study (29.09%) while lowest incidence of absent OF with absent HF was found 1.81%(single lobe) in right lung specimens. Only 5.45%(3) specimens showed complete OF with absent HF. 18.18%(10) specimens showed complete OF and complete HF resulting into complete separation of all the three lobes of right lungs.

Variations of hilar structures were observed in Right lung specimen. 9.09% (5) of right lungs had three arteries, 70.90% (39) had two arteries, and 20% (11) had only one artery in hilum. 70.90% (39) had two veins in hilum, (20%(11) had three veins in the hilum and 1.81%(1) had more than three veins in hilum. 76.36%(42) showed two bronchi in hilum, and 9.09%(5) showed three bronchi in hilum.None of the lung showed artery passing across the oblique fissure.



Fig 2: Showing absence of oblique and horizontal fissure (single lobe)



Fig 3: Showing accessory fissure above horizontal fissure Right lung

IV. Discussion

Lungs are composite of endodermal and mesoderm tissues. The endoderm of the endotracheal bud gives rise to the mucosal lining of the bronchi and lungs The vasculature of the lung, muscles and cartilage supporting the bronchi are derived from splanchnopleuric mesoderm. Except, along the line of division of principal bronchi where deep complete fissures divides the right lung into three lobes and left lung into two lobes, all the spaces between bronchopulmonary segment oblitrated.⁸ Defective pulmonary development will result into variable fissures and lobes of lungs.⁹ Defect in the obliteration of these fissures either completely or in completely give rise to Incomplete or Absent fissures ¹⁰.

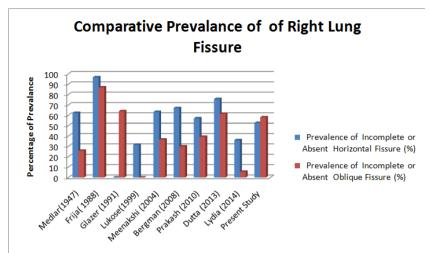

Fig 4 : Showing comparative Prevalence of Right Lung Fissure

In present study prevalence of incomplete Oblique Fissure of right lung was 58.18% which was higher than Medlar¹⁰ (25.30%), Bergman⁹ (30%), Meenakshi¹⁴ (36.6%), Prakash¹⁵ (39.3%), whereas it was less than Glazer¹² (64%), Dutta¹⁶ (61.54%), Frija¹¹ (87%). Thus incidence of incomplete oblique fissure in right lung varied from 5.5% to as high as 87%. Increased incidences of incomplete oblique fissures indicates early commencement of fusion of the fissures before birth leading to fusion along floor of the oblique fissure. The position of the lung fissure used as reliable landmarks in identifying lesions of lungs¹⁸. The identification of the completeness of the fissures is necessary for surgeons for performing pulmonary resections, as incomplete fissures are more prone to develop postoperative complications, and may require further procedures to manage the patients such as stapling and pericardial sleeves. Comparative cadaveric data's of incomplete horizontal fissure shows that previous works had higher prevalence than present study except Lukose (21%), Medlar¹⁰ (17.1%), Lydia¹⁷ (36.1%). Comparison of data reveals that absent or incomplete oblique and transverse fissure was more prevalent in radiographic studies (including CT scan) than in cadaveric lungs studies.

The length of Oblique Fissure found comparable with other Indian studies done by Bhimai devi²⁰ and Dutta¹⁶. Dutta also studied depth of oblique fissure, Average Depth of Oblique Fissure was found to be more $(5.73 \pm 1.41 \text{ cm})$ as compared to present study $(4.992 \pm 2.077 \text{ cm})$, ranging from 0.5 to 9 cm. Likewise average length of Horizontal Fissure ($6.719 \pm 3.207 \text{ cm}$) is also comparable with Bhima Devi²⁰ and Dutta¹⁶. The surgeon approaches through the depth of the fissure to ligate the structures therefore gradation is important. During surgical pulmonary resection Grade I oblique fissure facilitates the approach²¹.

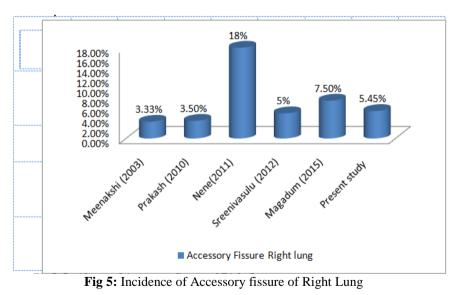

Accessory Fissure was found in 6% (3) right lungs in present study while 18% by Nene⁶. Meenakshi et al¹⁴ found, 3.33% of right lung accessory fissure while Prakash et al¹⁵ observed in 3.5% and 5% by Sreenivasulu et al²³. In patients with any pulmonary lesion, an accessory fissure might alter the usual pattern of collapse of

lungs resulting into difficulty in diagnosing the lesion and its extent. The accessory fissures hampers spread of infection resulting into a marginated pneumonic patch, thus misdiagnosed as atelectasis or consolidation²⁵. Variations of the lung fissures and normal lung anatomy is essential for assessment of disease and for analysis of various radiological appearance and related abnormalities of lungs ²⁶. As variable fissures resemble pleural effusion in radiographs, while even not detected in CT scan²⁷.

V. Conclusion

Proper anatomical knowledge, recognition of anomalies & variations in morphometry of lungs is essential for clinicians, surgeons and radiologist. The Comparison of results of present study with previous works shows a wide range of variation in fissures and hilar structures, among different populations. Thus present study add to the database although sample size is too small so author suggest a large scale study to establish any definitive conclusion about morphology of lungs in this particular region.

Bibliography

- Shah P, Johnson D, Standring S. Thorax. In: Standring S, editor. Gray's Anatomy: The Anatomical Basis of Clinical Practice. 39th ed. Edinburgh: Churchill Livingstone; 2005. p.1068-9.
- [2]. Sadler TW. Langman's medical embryology. Lippincott Williams and Wilkins, Baltimox Maryland; 9th ed. 2004:223-284
- [3]. Rosse C, Gaddum- Rosse P. Hollinshead's textbook of anatomy. Philadelphia: Lipincott Williams & Wilkins; 1997:441-61.
- [4]. Yamashita, s H.Roentgenologic Anatomy of lung. Tokyo: lgaku Shoin, 1978. p. 49-53.
- [5]. Brahmbhatt RJ, Chauhan KB, Bansal M, Brahmbhatt JN.Cadaveric study of azygous lobe of lung. Int J Basic Appl Med Sci 2013;3:30-3.
- [6]. Nene AR, Gajendra KS, Sarma MVR. Lung lobes and fissures: a morphological study. Anatomy 2011; 5:30-38.
- [7]. Craig SR, Walker WS. A proposed anatomical classification of the pulmonary fissures. J R CollSurg (Edin) 1997; 42: 233-34.
- [8]. Larsen WJ,Sherman LS, Potter SS, Scott WJ. Development of respiratory system (ch-11) Human Embryology.3th Edn.2001.Elesvier.New York;125-7
- [9]. Bergman R.A., Afifi A.K., Miyauchi R.Variations of the Lobes and Fissures of the Lungs. In: Illustrated Encyclopedia Human Anatomic Variation:Opus IV:Organ Systems: Respiratorys System. July 2010.
- [10]. Medlar EM. Variations in interlobar fissures. AJR 1947; 57 : 723-25.
- [11]. Frija J., Naazib J., David M., Hacein-Bey L., Yana C., Laval-Jeantet M. Incomplete and accessory pulmonary fissures studied by high resolution x ray computed tomography. J. Radiol. 1988; 69: 163-170.
- [12]. Glazer H.S., Anderson D.J., DiCroce J.J., Solomon S.L., Wilson B.S., Molina P.L., Sagel S.S. Anatomy of the major fissure: evaluation with standard and thin-section CT. Radiology 1991;180: 839-844.
- [13]. Lukose R., Paul S., Sunitha, Daniel M., Abraham S.M., Abraham, Alex M.E., Thomas R., Nair V., Shirley M.A., Manju E.A. Morphology of the lungs: Variations in the lobes and fissures. Biomedicine .1999; 19: 227-232.
- [14]. Meenakshi S, Manjunath KY, Balasubramanyam V. Morphological variations of the lung fissures and lobes. Indian J. Chest. Dis. Allied Sci.2004; 46: 179-182.
- [15]. Prakash, Bhardwaj AK, Shashirekha M, Suma HY, Krishna GG, Singh G. Lung morphology: a cadaveric study in Indian population.Ital J Anat Embryol 2010;115(3):235-40.
- [16]. Dutta S, Mandal L, Mandal SK, Biswas J, Ray A, Bandopadhyay M. Natural fissures of lung- anatomical basis of surgical techniques and imaging. Nat J Med Res. 2013; 3(2): 117-21.
- [17]. Lydia S. Quadros, Ramesh Palanichamy and Antony S. D'souza ;Variations in the lobes and fissures of lungs, Eur. J. Anat. 2014 ;18 (1): p.16-20.
- [18]. Kent EM, Blades B. The surgical anatomy of the pulmonary lobes.J Thoracic. 1942;12:18-30.
- [19]. Venuta F, Rendina EA, De Giacoma T et al .Technique to reduce air leaks after pulmonary lobectomy.Eur J Cardiothoracic Surg. 1998;13:361-4.
- [20]. Bhimai Devi N,Narasinga Rao B,Sunita V.Morphological variations of lungs-A cadaveric study in north coastal Andra Pradesh.Int J Bio Med Res.2011;2(4):1149-1152.
- [21]. Jennifer M.J. Richards, Joel Dunning, Jonathan Oparka, Fiona M. Carnochan, William S. Walker. Video–assisted thoracoscopic lobectomy: The Edinburg posterior approach. Annals of Cardiothoracic Surgery.2012;1(1).
- [22]. JohnA.Waldhausen,William S.Pierce,David B.Campbell.Thoracic Surgery.In:Surgery of the Chest.6th edn. Mosby,St Louis,Missouri. 1996,p.134.
- [23]. Sreenivasulu K,Anilkumar P,Gaiqwad MR.Morphological anatomy of accessory fissures in lungs. The Indian J of Tuberculosis. 2012; 59(1):28-31.
- [24]. Amit Magadum,Daksha Dixit,Shilpa Bhimalli.Fissures and lobes of lungs –A anatomical study and its clinical significance.Int J Cur Rev 2015;7:8-12.
- [25]. Godwin JD, Tarver RD. Accessory fissures of the lung. Am J Roentgenol 1985;144:39-47.
- [26]. Hayashi K, Aziz A, Ashizawa K, Hayashi H, Nagaoki K, Otsuji Radiographic and CT appearances of the major fissures. Radiographics 2001; 21(4):861 874.
- [27]. Ariyurek OM,Gulsun M,Demirkazik FB.Accessory fissure of lung:evaluation by high-resolution computed tomography.Eur radiol. 2001;11(12):2449-53