# Histopathological Evaluation of Skin Lesions with Special Reference to Skin Adnexal Tumors in a Tertiary Centre of North-Eastern India—A Three Year Study.

Dr. Sunita Singh<sup>1</sup>, Dr. Aniruddha Debnath<sup>2</sup>, Dr. D.Datta<sup>3</sup>, Dr. S.Chakravarty<sup>4</sup>, Dr. R.N.Chaubey<sup>5</sup>.

Department Of Pathology, SILCHAR MEDICAL COLLEGE AND HOSPITAL, INDIA

Abstract: Dermatological disorders are common in all countries but the spectrum varies greatly with wide

Abstract: Dermatological disorders are common in all countries but the spectrum varies greatly with wide histological variation including both benign and malignant forms. Study of histopathological spectrum of skin diseases becomes very important as no such previous study was conducted in this region. AIMS AND OBJECTIVE:To study the histopathological spectrum of skin lesions with special reference to skin adnexal tumor in a tertiary centre of southern Assam, India .MATERIALS AND METHODS: In the period of 3 years, a hospital based retrospective study was conducted in the department of pathology, SMCH comprising of 245 cases. RESULTs: Out of 245 cases, 60.82% cases were males, 39.18% were females. Lupus vulgaris was the most common skin disease in this study. 85.31% cases were benign and 14.64% cases were malignant of which Squamous cell carcinoma was most common. Skin adnexal tumors comprised of 19 cases (7.76%). Benign SATS were 84.21% and malignant SATS were 13.78%. There were 36.84% males and 63.16% females. Most common SAT was of eccrine differentiation having 8 cases (42.11%). CONCLUSION: Skin diseases are more common in males than in females. Lupus vulgaris is the most common skin disease seen in this study population. SATS are more common in females.

Keywords: Skin Adnexal Tumor, Basal Cell Carcinoma, Squamous cell Carcinoma, Lupus Vulgaris, Eccrine.

#### I. Introduction

Dermatologic disorders are common in all countries but the spectrum varies greatly. While skin diseases are very common in many developing countries, they have not been regarded as a significant problem, which could benefit from public health measures.(1) . This attitude is due to the assumption that skin diseases are a benign, not life-threatening minor nuisance, and that they do not merit measures, which may appear out of proportion to their low priority.<sup>[1]</sup>

Cutaneous disorders are extremely common and range from irritating acne to life-threatening melanoma. Many cutaneous disorders are intrinsic to the skin, but some are manifestations of systemic disease. Thus, skin provides a uniquely accessible window for the recognition of numerous and varied disorders.

Only few statistical studies are carried out in Indian sub continent really stating the diseases that requires histological examination to aid in clinical diagnosis. Majority of skin lesions are diagnosed on the basis of clinical presentation & history. The histological diagnosis in turn is used by clinicians to aid in the management of patients & most appropriate clinical interventions. Not all the skin lesions require skin biopsy but some of them require it for proper diagnosis & identification of etiological agent. However, skin problems are generally among the most common diseases seen in primary care settings in tropical areas, and in some regions where transmissible diseases are endemic, they become the dominant presentation. [2]

However not much is known about the spectrum of skin lesions in North Eastern India specially southern Assam, thus it is the need of time to conduct a pioneer study in this region consisting of a mix of different indigenous population. We have also included in our study the spectrum of skin adnexal tumor in this region.

# II. Aims and Objective

To study the histopathological spectrum of skin lesions with special reference to skin adnexal tumor in Silchar medical college and hospital, situated in the southernmost part of Assam, India.

#### III. Materials and Methods

From the period of oct 2011 to oct 2014, a hospital based retrospective study was conducted in the department of pathology, Silchar Medical college and hospital, a tertiary care centre situated in southernmost part of Assam, India comprising of 245 cases.

Silchar is located in the southern part of Assam Situated on the banks of the Barak River where tropical climate prevails. Its coordinate are 24.82 \*N and 92.8\* E.

DOI: 10.9790/0853-15223439 www.iosrjournals.org 34 | Page

### **Inclusion Criteria:**

All biopsies that showed definite signs of any specific pathology attending Silchar Medical College and hospital during the study period were included

#### **Exclusion Criteria:**

All skin biopsies that didn't showed definite signs of any specific pathology or inadequate samples were excluded.

Medical records and paraffin blocks were retrieved from the archives of the department considering the above mentioned inclusion and exclusion criteria. The retrieved blocks were recut and fresh sections were reviewed. After proper processing the formalin fixed paraffin embedded tissue section was stained in haematoxyline and eosin. Special stains like pas stain, Ziehl Neelsen stain, fitefaraco stain and Immunohistochemistry was performed in selected cases. All histopathology slides were examined by expert histopathologists.

Statistical evaluation was done SPSS version 15.0 and tabulation made on Microsoft excel 2013. Chi Square test and logistic regression analysis were applied.

#### **IV. Results**

The retrospective study of medical records showed that a total of 245 skin biopsies were performed in our institute in the study period of 3 years. Out of these 245 cases, Male were 149 cases (60.82%) & Females were 96 cases (39.18%). The male-female ratio was 1.55:1. Granulomatous lesion formed the major component of our study consisting of 43 cases (17.55%) with lupus vulgaris comprising of 32 cases (13.06%) followed by inflammatory dermatosis consisting of 38 cases (15.51%) with psoriasis forming the main bulk ie 27 cases (11.02%). Inflammatory dermatosis was found to be more common in males whereas granulomatous lesions were found more common in females. Although overall skin diseases were more common in males according to our study, but skin adnexal tumors and lesions of melanocytic origin were found to be more common in females than in males. Skin lesions appeared to be more in patients above 50 years of age comprising 116 cases ie forming 47.35% of total cases.

SL.NO DISEASES PERCENTAGE MALE FEMALE NO **CASES** INFLAMMATORY DERMATOSIS 15.51% 01 28 10 38 02 INFECTIOUS DERMATOSIS 27 11.02% 21 06 03 **BULLOUS LESIONS** 21 08.56% 11 10 04 GRANULOMATOUS LESIONS 43 17.55% 26 17 LESIONS OF MELANOCYTE 18 07.35% 08 05 10 06 BENIGN EPITHELIAL TUMOR & 06 02.45% 02 04 PRE-MALIGNANT LESIONS 13.88% 07 MALIGNANT LESIONS 20 34 14 08 SKIN ADNEXAL TUMOR 19 07.76% 07 12 09 VENERAL DISEASE 02 0.82% 02 00 10 MISCELLENOUS 37 15.10% 24 13 TOTAL 245 100% 149 96

**Table no-1: Distribution of skin lesions** 

Table no 2: A	Age wise	distributi	on of re	lative risk	of skir	ı disease

AGE	Total	Skin Disease	Rate	Risk Factor	95 % CI		P value
0-9	245	10	4.08	Referent	Lower	Upper	
10-19	245	11	4.48	1.09	0.0253	0.0786	0.4118
20-29	245	35	14.28	3.5	0.1046	0.1922	< 0.001
30-39	245	40	16.32	4	0.1223	0.2147	< 0.001
40-49	245	33	13.46	3.29	0.0975	0.1831	0.001
50-59	245	45	18.36	4.5	0.1402	0.2369	< 0.001
>60	245	71	28.97	7.1	0.2366	0.3495	< 0.001

Out of 245 cases, benign cases are 209 cases (85.31%) & Malignant cases 36 cases (14.69%). Among malignant cases SCC comprises 50% of malignant cases followed by melanoma forming 25%. According to our study malignant and pre malignant lesions are most common in >60 years of age group.

DOI: 10.9790/0853-15223439 www.iosrjournals.org 35 | Page

Table no 3: Distribution of malignant skin lesions

MALIGNANCY	CASES	PERCENTAGE
Squmaous cell carcinoma	18	50%
Malignant melanoma	09	25%
Basal cell carcinoma	07	19.4%
Sebaceous cell carcinoma	02	5.6%

In the present study Skin adnexal tumors comprised of 19 cases forming 7.76% of total cases. Benign SATS were seen in 16 cases (84.21%) and malignant SATS in 3 cases (13.78%). There were 7 males (36.84%) and 12 females (63.16%) with a female to male ratio of 1.71:1. Most common SATs were of eccrine differentiation comprising of 8 cases (42.11%), followed by tumors of hair follicle differentiation (36.84%) and lastly tumors of sebacceous differentiation (21.05%). The highest incidence was observed in the age group of > 50 years having 8 cases (42.11% of SATs). Male predisposition was seen in tumors of eccrine differentiation whereas female predisposition was seen in tumors of sebaceous and hair follicle differentiation. Pilomatrixoma and eccrine poroma were the two most common benign skin adnexal tumor and both showing a female preponderance, whereas the sebaceous carcinoma was the only malignant tumor of this group.

Table no 4: Distribution of SATs based on tumor differentiation

SL.NO	DIRECTION OF	NO.OF CASES	PERCENTAGE
	DIFFERENTIATION		
01	SWEAT GLAND TUMORS	08	42.11%
02	SEBACEOUS GLAND	04	21.05%
	TUMOR		
03	HAIR FOLLICLE TUMOR	07	36.84%
TOTAL		19 CASES	100%

Table no 5: Distribution of SATs

	Table no 5: Distribution of SA 18									
SL	TUMOR		NO.OF	MALE	FEMALE	PERCENTAGE				
NO	DIFFERENTIATION	TUMOR	CASES			OF CASES				
	ECCRINE ORIGIN = 08									
	cases									
01		Syringoma	02	02	00	10.53%				
02		Eccrine spiradenoma	01	01	00	05.26%				
03		Eccrine poroma	03	00	03	15.79%				
04		Cylindroma	01	01	00	05.26%				
05		Eccrine cystadenoma	01	01	00	05.26%				
	HAIR FOLLICLE ORIGIN=07 cases									
06		Trichoepithelioma	01	00	01	05.26%				
07		Pilomatrixoma	03	01	02	15.79%				
08		Trichilemmal cyst	01	00	01	05.26%				
09		Sporotrichosis	02	00	02	10.53%				
	SEBACEOUS ORIGIN = 04 cases									
10		Sebaceous adenoma	01	00	01	05.26%				
11		Sebaceous carcinoma	03	01	02	15.79%				
	TOTAL		19 CASES	07	12 (63.15%)	100%				
				(36.84%)						

#### V. Discussion

There are many occasions in which a clinician is challenged by a difficult diagnostic problem where Skin biopsy becomes a simple and inexpensive procedure which facilitates clinical diagnosis and treatment. According to several studies histological confirmation is the standard for the correct diagnosis in dermatology as compared to the clinical evaluation which ultimately aids in determining the epidemiological characteristics and patterns of skin diseases.

In the present study, male showed a clear predominance constituting 60.82% cases whereas only 39.18% cases were female. This finding is comparable to R. Thamilselvi et al <sup>4</sup> which showed 64.6% cases of male and rest are females. In the present study most common age group of presentation was in patients above 50 yrs of age which is again comparable to R. Thamilselvi et al <sup>4</sup> and R.singh et al <sup>8</sup>.

DOI: 10.9790/0853-15223439 www.iosrjournals.org 36 | Page

PP 1			_
Tab	n	no	<b>6</b> .
1 41)	ıc	ш	v.

SL NO	NAME	MALE	FEMALE	M.C AGE	M.C DISEASE/ GROUP	% M.C DISEASE	BENIGN CASES %	MALIG- NANT
NO				GRP	GROOT	DISEASE	CASES 70	CASES %
01	Sandhya panjeta gulia et al (2014)	8.75%	91.25%	≤50 yrs	Non- infectious erythematous papulosquamous disease	24%		
02	R.Thamilselvi et al (2014) <sup>4</sup>	64.6%	35.4%	51-60 yrs	Cystic lesion (keratinous cyst)	26%	87%	13%
03	Das et al (2007) <sup>5</sup>	All male		21-30 yrs	Infective dermatitis	36.41%	99.06%	0.94%
04	Sabir et al (2010) <sup>6</sup>	52.94%	47.06%		Vesico-bullous lesion	48.23%	78.83%	21.17%
05	Rakesh mehar et al (2014) <sup>7</sup>	56%	44%	11-30 yrs	Granulomatous lesions	42.85%	94.65%	5.35%
06	R.singh et al (2012) <sup>8</sup>	54.5%	45.5%	41-60 yrs	Non-specific dermatosis	25%		
07	Present study	60.82%	39.18%	≥50 yrs	Lupus vulgaris	13.06%	85.31%	14.69%

85.31% cases in the present cases were benign cases and 14.69% cases were malignant. This finding is comrable to Sabir et al <sup>6</sup>, Thamilselvi et al <sup>4</sup> and Rakesh mehar et al <sup>7</sup> with 78.83%, 87% and 94.65% cases of benign lesions respectively. Granulomatous lesion formed the major component of our study consisting of 43 cases (17.55%) with lupus vulgaris comprising of 32 cases (13.06%) comparable to Rakesh mehar et al <sup>7</sup>, followed by inflammatory dermatosis consisting of 38 cases (15.51%) with psoriasis forming the main bulk ie 27 cases (11.02%).

#### **SATS:**

SATs are a large and varied group of neoplasms which differentiate towards pilosebaceous apparatus, apocrine and eccrine sweat glands. Most SATs are benign. However, diagnosing them may have important implications as they might be the markers for syndromes associated with internal malignancies, such as trichelemmomas in Cowdens disease and sebaceous tumours in Muir –Torre syndrome These tumors are derived from multipotential undifferentiated cells present within the epidermis or its appendageal structures and the histologic features of a tumor are related to the activation of molecular pathways responsible for forming the mature adnexal structure [4].

Although malignant tumours are rare they are aggressive, have the potential for nodal involvement and distant metastasis with a poor clinical outcome. Therefore, establishing the diagnosis of malignancy in SATs is important for therapeutic and prognostic purposes.

Table no 7:

Sl.no	Name	Male	Female	Benign	Malignant	M.C age	M.C tumor origin
						group	
01	Ankit Sharma et al (2014) 9	51.79%	48.21%	80.36%	19.64%	51-60 yrs	Eccrine origin (42.86%)
02	Radhika et al (2013) <sup>10</sup>	-	-	77.14%	29.63%	30-40 yrs	Eccrine origin
03	Samaila et al (2008) <sup>11</sup>	50%	50%	88.5%	11.5%	30-40 yrs	Eccrine origin (41%)
04	V.Rajalakshmi et al (2014) <sup>12</sup>	52.38%	47.61%	90.48%	9.52%	30-40 yrs	Eccrine origin (52.38%)
05	Saha et al (2011) <sup>13</sup>	65.21%	34.78%	100%	0	30-40 yrs	Eccrine origin (56.52%)
06	Nair et al (2008) <sup>14</sup>	30.31%	69.69%	100%	0	11-20 yrs	Eccrine origin (51.5%)
07	Present study	36.84%	63.15%	84.21%	15.79%	>50 yrs	Eccrine origin (42.10%)

## Malignant Skin Tumors:

Malignant skin lesions constitute small proportion of cases but are considered very significant. The underlying table shows the distribution of different malignant tumours of skin in India in various studies and their comparision with the present study.

DOI: 10.9790/0853-15223439 www.iosrjournals.org 37 | Page

# Table no 8:

Sl.no	Type of tumour	Bhudraja SN et al(1972) (n=102) <sup>15</sup>	Chakravarthy RC et al (1968) (n=115) <sup>16</sup>	Deo SV et al (2005) (n=77) 17	Shivanand Gundalli et al (2011) (n=80) <sup>18</sup>	Present study (2015) (n=36)
01	Squamous cell carcinoma	49.02%	64.4%	55.8%	46.25%	50%
02	Verrucous carcinoma	-	-	-	5%	-
03	Basal cell carcinoma	17.65%	16.5%	18.1%	26.25%	19.4%
04	Malignant melanoma	29.41%	8.7%	26.1%	11.25%	25%
05	Adnexal carcinomas	0.98%	2.6%	-	7.5%	5.6%
06	Dermatofibrosarcoma	2.94%	_	_	-	_
07	Dermatofibrosarcoma protuberaence	-	5.2%	-	_	_
08	Rhabdomyosarcoma	_	1.8%	_	-	-
09	Kaposi sarcoma	-	0.8%	_	_	_
10	Secondaries	_	_	_	3.75%	_

## VI. Conclusion

Skin diseases are more common in males than females although SATs and Melonocytic lesions show a female preponderance. Lupas Vulgaris remains a single entity in the North-eastern India which contributes to maximum number of cases. Much more study is needed to be conducted on a wider scale, i.e., state or all India level, to study changes in spectrum & presentation of dermatological lesions.

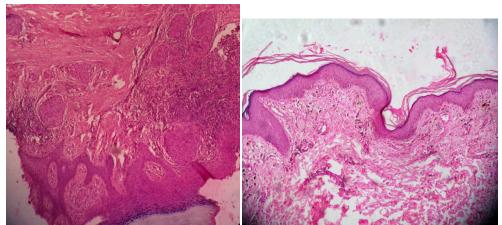

Figure 1: Lupus Vulgaris H&E (10X 4x)

Figure 2: Pemphigus Foliaceus (10X 4x)

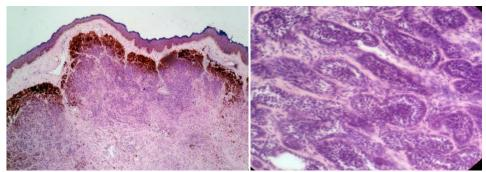

Figure 3: Intradermal Nevus H&E (10 X 4x)

Figure 4: Basal cell carcinoma H&E (10 X 10x)

DOI: 10.9790/0853-15223439 www.iosrjournals.org 38 | Page

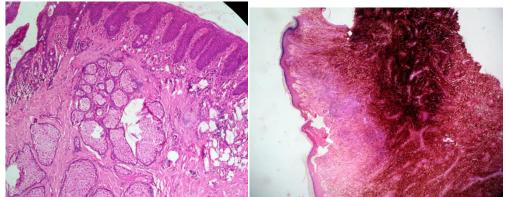

Figure 5: Sebaceous Adenoma H&E (10 X 10x)

Figure 6: Malignant Melanoma H&E (10X 4x)

#### References

- [1]. Epidemiology and Management of Common Skin Diseases in Children in Developing Countries. World Health Organization. 2005. Available from: URL: http://whqlibdoc.who.int/hq/2005/WHO\_FCH\_CAH\_05.12\_eng.pdf?ua=1
- [2]. Stantaylor R, Perone JB, Kaddu S, Kerl H. "Appendage Tumors and Hamartomas of the Skin". In: Wolff K, Goldsmith L, Katz S, Gilchrest BA, Paller AS, Leffell DJ, edi. Fitzpatrick's Dermatology in General Medicine, 7th ed. New York: McGraw Hill; 2008. p. 1068–87.
- [3]. Gulia S.P,Wadhai S.A, Lavanya M, Menon R, Chaudhary M, Kumar S.P. "Histopathological Pattern of Skin Diseases in Teaching Hospital Puducherry" in International Journal of Recent Trends in Science And Technology, ISSN 2277-2812 E-ISSN 2249-8109, Volume 11, Issue 1, 2014 pp 45-50
- [4]. Thamilselvi R, Sivakami K, Subramaniam P.M., "clinico-morphological study of skin diseases" in international journal of current research and review .july 2014,/vol 06, page 57
- [5]. Das S, Chatterjee T "patternof skin diseases in a peripheral hospital's skin opd: a study of 2550 patients" in Indian Journal of Dermatoogyl 2007; 52(2)
- [6]. Sabir F, Aziz M, Afroz N, Amin S.S "Clinical and cyto-histopathological evaluation of skin lesions with special reference to bullous lesions" in Indian journal of pathology and microbiology 5 3 (1), j a n u a r y m a r c h 2 0 1 0
- [7]. Mehar R, Jain R, Kulkami CV, Narang S, Mittal M, Patidar H. "Histopathological study of dermatological lesions A retrospective approach" in. Int J Med Sci Public Health 2014;3:1082-1085.
- [8]. Singh R, Bharathi K, Bhat R, Udayashankar C "The Histopathological Profile Of Non-Neoplastic Dermatological Disorders With Special Reference To Granulomatous Lesions Study At A Tertiary Care Centre In Pondicherry" in The Internet Journal of Pathology, 2012 Volume 13 Number 3.
- [9]. Radhika K, Phaneendra BV, Rukmangadha N, Reddy MK. "A studyof biopsy Confirmed skin adnexal tumours: experience at a tertiary care teaching hospital" in J Clin Sci Res. 2013;2:132-8.
- [10]. Saha A, Das NK, Gharami RC, et al. "A clinico-Histopathological Study Of Appendageal Skin Tumours, affecting Head and Neck Region in Patients Attending the Dermatology OPD Of a tertiary care centre in Eastern India" in Ind J Dermatol. 2011;56(1):33-36
- [11]. Nair P. S, "A clinico-histopathological study of skin appendageal tumors," in Indian Journal of Dermatology, Venereology and Leprology, vol. 74, article 550, 2008.
- [12]. Samaila M.O.A, "Adnexal skin tumors in Zaria, Nigeria," Annals of African Medicine, vol. 7, no. 1, pp. 6–10, 2008.
- [13]. Sharma A, Paricharak D.G, Nigam J.S et al "Histopathological Study of Skin Adnexal Tumours—Institutional Study in South India" in Journal of Skin Cancer Volume 2014, Article ID 543756, 4 pages
- [14]. Rajalakshmi V, Selvakumar S,Rajeswar K, Meenakshisundaram K, RamachandranP "Case Series of Skin Adnexal Tumours" in Journal of Clinical and Diagnostic Research. 2014 Sep, Vol-8(9): FC07-FC10
- [15]. Budharaja SN, Pillai VCV, Periyanagam WJ, Kaushik SP and Bedi BMS, "Malignant neoplasms of skin in Pondicherry- a study of 102 cases" in The Indian Journal of Cancer, 1972; 284-295.
- [16]. Charkravorthy RC and Choudhuri DR, "Malignant neoplasms of the skin in Eastern India" in The Indian Journal of Cancer, vol 5,1968:133-144.
- [17]. Deo SV. "Surgical management of skin cancers: Experience from a regional cancer centre in North India" in Indian Journal of Cancer 2005; 42:145-50.
- [18]. Gundalli S, Kolekar R, Pai K, Kolekar A "Histopathological Study of Skin Tumours" in International Journal of Healthcare Sciences ISSN 2348-5728 (Online)volume 2, issue 2,pp:(155-163), month: October 2014-march 2015,

DOI: 10.9790/0853-15223439 www.iosrjournals.org 39 | Page