# Role of Diagnostic Laparoscopy in the Management of Gastro Oesophageal, Pancreatic and Colorectal Cancers

## <sup>1</sup>Theja S, <sup>2</sup>Pai Manohar V, <sup>3</sup>Bhat R

<sup>1,2,3</sup>Department Of General Surgery, Kasturba Medical College, Mangalore, Manipal University.

### Abstract:

**Background:** Most of the abdominal malignancies on explorationwere—found to be unresectable or inoperable. Despite advances in radiology, pre-operative imaging studies are far less—accuratein staging. Staging of the malignancy is very important that each patient receives necessary treatment with less morbidity. This study evaluates peritoneal and liver tumour deposits, which were not detected on pre-operative imaging.

Materials and methods: The study was done in 70 patients. Patients with gastro-oesophageal, pancreatic and colorectal malignancies which were found to be operable on pre-operative imaging studies were included. Patients with distant metastasison pre-operative imaging evaluation were excluded. A thorough examination of peritoneal cavity was made and if requiredbiopsy was taken.

**Results:** Out of 70 cases, 54 were operable and 16 were inoperable on diagnostic laparoscopy due to liver and peritoneal metastasis. 54 cases underwent definitive procedures. In 16 inoperable cases, 5 cases underwent palliative proceduresto relieve obstruction. In 11 cases, only biopsies were done for tissue diagnosis without unnecessary laparotomies.

**Conclusion:** Diagnostic laparoscopywas very accurate in detecting peritoneal and hepatic deposits which were not detected on imaging modalities. The procedure is found to be safe and effective. Staging Laparoscopy gives more details about extent of the disease which changed the course of management in significant number of patients.

Key words: Diagnostic laparoscopy, staging of gastro intestinal cancers, operability.

#### I. Introduction:

Gastrointestinal tumours are one of the most common malignancies causing significant morbidity and mortality. Staging of the malignancy is very important that each patient receives necessary treatment with less morbidity. Treatment approach can be curative resection, palliative procedures resection or bypass, neo adjuvant chemotherapy in advanced cases<sup>[1,2,3]</sup>.

Despite advances in radiology, pre-operative imaging studies are far less accurate in staging. Most of the abdominal malignancies on exploration were found to be un-resectable or inoperable. Laparoscopy has been being increasingly used for staging of intra-abdominal malignancies. This technique may reveal generalised peritoneal metastases or surface tumour deposits in the liver, which were not detected on preoperative imaging studies [1-6].

Diagnostic laparoscopy reduces morbidity and mortality and can change the course of management to a morepalliative approach or initiation of other modalities of management and helps in avoidingunnecessary laparotomies.

#### **II.** Materials & Methods:

An observational, prospective and longitudinal study with cases from October 2012 to 2014 was included in the study. A sample size of 70 patients were studied. The cases were taken from patients admitted in hospitals attached with Kasturba Medical College, Mangalore

Patients with gastro-oesophageal, pancreatic and colorectal malignancies which were found to be operable on pre-operative imaging studies were included in the study.

Pre-operative imaging evaluation.showing distant metastasis &those patients who presented with features of obstruction due to abdominal malignancy were excluded from the study.

#### III. Diagnostic Laparoscopy Procedure:

All four quadrants of the peritoneal cavity were examined to look for metastatic disease. Ascitic fluid for cytologic examination was taken before manipulation of the primary or metastatic tumour. The primary tumour was then assessed for any evidence of local extension to adjacent organs. Liver and the mesocolon were inspected for any suspicious nodules . For patients with pancreatic malignancies, the lesser sac was assessed. To facilitate this, liver is elevated and gastro hepatic omentum to be incised. A thorough examination of peritoneal

DOI: 10.9790/0853-14104107113 www.iosrjournals.org 107 | Page

cavity was made and if requiredbiopsies were taken. Subsequently staging was done, if feasible atherapeutic procedure was performed by open/laparoscopic assisted procedure.

#### IV. Results:

During 2 years of study period from October 2012 to October 2014, total of 70 new cases of gastro intestinal malignancies underwent

Stomach malignancies constituted 45 cases(64.3), colon malignancies 17 cases(24.3) followed by pancreatic malignancies 8 cases(11.4).

On staging laparoscopy 14 cases (20%), had liver metastases. Out of 14 cases, 9 cases were from stomach malignancy and 3 from colon & 2 from pancreatic malignancy. Rest 56 cases had no hepatic metastases on staging laparoscopy.

16 cases (22.9%) had peritoneal metastases found on staging laparoscopy. Out of 16 cases, 11 cases were from stomach malignancy and 3 from colon & 2 from pancreatic malignancy. Rest 54 cases had no peritoneal metastases on staging laparoscopy.

In 16 cases (22.9%), ascites was found on staging laparoscopy. Out of 16 cases, 11 cases were from stomach malignancy and 3 from colon & 2 from pancreatic malignancy. Rest 54 cases, no ascites on staging laparoscopy.

Out of 70, 54 were operable and 16 cases were inoperable on diagnostic laparoscopy.

In 45 cases of stomach malignancies, 34 cases found to be operable. There were 11 inoperable cases, out of which 4 cases were in Body, 2 in pyloric antrum, 3 cases in proximal stomach, 2 diffusely located.

Out of total 17 cases of colon malignancies, 14 cases found to be operable. 3 cases were inoperable, 2 cases in ascending colon, one case in hepatic flexure.

Out of 8 cases of pancreatic (head) malignancies, 6 were operable, 2 were inoperable.

In 70 cases, 54 underwent definitive surgeries.

Definitive surgery	Frequency	Percent
no	16	22.9
yes	54	77.1
Total	70	100.0

		Definitive surgery		
		no	yes	Total
GIT	colon	3	14	17
cancer		17.6%	82.4%	100.0%
		18.8%	25.9%	24.3%
	pancreas	2	6	8
		25.0%	75.0%	100.0%
		12.5%	11.1%	11.4%
	stomach	11	34	45
		24.4%	75.6%	100.0%
		68.8%	63.0%	64.3%
Total		16	54	70
		22.9%	77.1%	100.0%
		100.0%	100.0%	100.0%

		Definitive surgery		
		no	yes	Total
location	ascending colon	2	5	7
		28.6%	71.4%	100.0%
		12.5%	9.3%	10.0%
	body	4	10	14
		28.6%	71.4%	100.0%
		25.0%	18.5%	20.0%
	descending colon	0	1	1
		.0%	100.0%	100.0%
		.0%	1.9%	1.4%
	diffuse	2	0	2
		100.0%	.0%	100.0%
		12.5%	.0%	2.9%
	head	2	6	8
		25.0%	75.0%	100.0%
		12.5%	11.1%	11.4%
	hepatic flexure	1	2	3
		33.3%	66.7%	100.0%
		6.3%	3.7%	4.3%
	proximal	3	7	10
		30.0%	70.0%	100.0%
		18.8%	13.0%	14.3%
	pyloric antrum	2	17	19
		10.5%	89.5%	100.0%
		12.5%	31.5%	27.1%
	sigmoid colon	0	3	3
		.0%	100.0%	100.0%
		.0%	5.6%	4.3%
	splenic flexure	0	1	1
		.0%	100.0%	100.0%
		.0%	1.9%	1.4%
	transverse colon	0	2	2
		.0%	100.0%	100.0%
		.0%	3.7%	2.9%
Total		16	54	70
		22.9%	77.1%	100.0%
		100.0%	100.0%	100.0%

In 16 inoperable cases, 5 cases underwent palliative proceduresto relieve obstruction. Anterior gastro-jejunostomy was done in 2 cases of .pyloric antrum growth. Feeding jejunostomy was done in 1 case of proximal stomach growth.Right hemicolectomy was done in 2 cases of ascending colon growth.

Palliative surgery	Frequency	Percent
no	65	92.9
yes	5	7.1
Total	70	100.0

		Palliative surgery		
		no	yes	Total
GIT	colon	15	2	17
cancer		88.2%	11.8%	100.0%
		23.1%	40.0%	24.3%
	pancreas	8	0	8
		100.0%	.0%	100.0%
		12.3%	.0%	11.4%
	stomach	42	3	45
		93.3%	6.7%	100.0%
		64.6%	60.0%	64.3%
Total		65	5	70
		92.9%	7.1%	100.0%
		100.0%	100.0%	100.0%

		Palliative	Palliative surgery	
		no	yes	Total
location	ascending colon	5	2	7
		71.4%	28.6%	100.0%
		7.7%	40.0%	10.0%
	body	14	0	14
		100.0%	.0%	100.0%
		21.5%	.0%	20.0%
	descending colon	1	0	1
		100.0%	.0%	100.0%
		1.5%	.0%	1.4%
	diffuse	2	0	2
		100.0%	.0%	100.0%
		3.1%	.0%	2.9%
	head	8	0	8
		100.0%	.0%	100.0%
		12.3%	.0%	11.4%
	hepatic flexure	3	0	3
		100.0%	.0%	100.0%
		4.6%	.0%	4.3%
	proximal	9	1	10
		90.0%	10.0%	100.0%
		13.8%	20.0%	14.3%
	pyloric antrum	17	2	19
		89.5%	10.5%	100.0%
		26.2%	40.0%	27.1%
	sigmoid colon	3	0	3
		100.0%	.0%	100.0%
		4.6%	.0%	4.3%
	splenic flexure	1	0	1
		100.0%	.0%	100.0%
		1.5%	.0%	1.4%
	transverse colon	2	0	2
		100.0%	.0%	100.0%
		3.1%	.0%	2.9%
Total		65	5	70
		92.9%	7.1%	100.0%
		100.0%	100.0%	100.0%

11 cases underwent only biopsies for tissue diagnosis. No procedure related complications were noted during the study.

Only biopsies	Frequency	Percent
no	59	84.3
yes	11	15.7
Total	70	100.0

		Only B	Only Biopsies	
		no	yes	Total
location	as cending colon	7	0	7
		100.0%	.0%	100.0%
		11.9%	.0%	10.0%
	body	10	4	14
		71.4%	28.6%	100.0%
		16.9%	36.4%	20.0%
	descending colon	1	0	1
		100.0%	.0%	100.0%
		1.7%	.0%	1.4%
	diffuse	0	2	2
		.0%	100.0%	100.0%
		.0%	18.2%	2.9%
	head	6	2	8
		75.0%	25.0%	100.0%
		10.2%	18.2%	11.4%
	hepatic flexure	2	1	3
		66.7%	33.3%	100.0%
		3.4%	9.1%	4.3%
	proximal	8	2	10
		80.0%	20.0%	100.0%
		13.6%	18.2%	14.3%
	pyloric antrum	19	0	19
		100.0%	.0%	100.0%
		32.2%	.0%	27.1%
	sigmoid colon	3	0	3
		100.0%	.0%	100.0%
		5.1%	.0%	4.3%
	splenic flexure	1	0	1
		100.0%	.0%	100.0%
		1.7%	.0%	1.4%
	transverse colon	2	0	2
		100.0%	.0%	100.0%
		3.4%	.0%	2.9%
Total		59	11	70
		84.3%	15.7%	100.0%
		100.0%	100.0%	100.0%

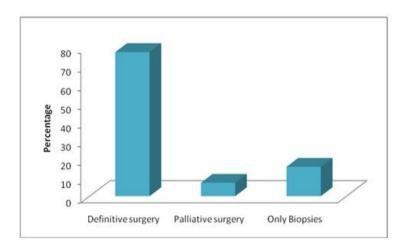

#### V. Discussion:

During recent times, laparoscopy has been replacing open exploration for better surgical staging of tumour. Laparoscopy allows obtaining more data regarding malignant spread of disease in patients withsuspicious abdominal findings. The liver and peritoneum are the most recognised areas for diagnosis of the suspicious metastatic deposits. (7-11)

Laparoscopy was recommended for patients who are having risk factors for metastatic disease like high grade tumors, radiological suspicion of metastasis of primary tumour on CT scanning. (11,12)

The accuracy of CT scan in assessing either lymph node status or T staging varies and therefore not considered as a reliable predictor of the extent of the disease  $^{(13)}$ 

Staging laparoscopy showed lesser complications, shorter hospital stay in patients as compared to those who had a laparotomy.

Burke et al conducted a study in 111 patients of resectable gastric cancer. They identified peritoneal metastasis in 37% of cases and curative surgery was not done (14)

Among the 40 patients studied by Warshaw et al, who were considered to have localized disease, laparoscopy identified hepatic (n = 6), peritoneal (n = 7) metastases which resulted in a change of therapy in these patients.<sup>[15]</sup>

Study by Nakagawa *et al*, found that in 29% of patients, peritoneal cytology showed positive for metastasis. These patients had a poorer survival rates when compared to those with negative peritoneal cytology. [16]

In a studydone by Ajani et.al in 39 patients with localized gastric tumours. On laparoscopy, eight were found to have peritoneal disease and five had ascites, which came positive for metastatic disease. (17)

In a study done by Molloy et.al in 244 patients with proximal gastric tumours.

On laparoscopy metastatic disease was found in 92 patients (37.7%), in which hepatic metastases was the most common cause of inoperability in 75(30%) patients. (18)

Study by Cuschieri et al. described the importance of identifying patients with inoperable disease by diagnostic laparoscopy. It was followed by various studies documenting the role of staging laparoscopy in patients with pancreatic cancer [19]

Malignant tumours of the pancreatic body and tail are known to have more chances for metastases on laparoscopy. And larger tumours are found to have a higher incidence of metastatic disease (20,21)

For the primary treatment of colorectal cancer, laparoscopy usually not been regularly used, as resection is done if feasible to prevent haemorrhage, complete obstruction, and perforation even in cases with advanced disease. Even, patients having metastases to liver from a colon cancer are considered for curative surgery when there is no extra hepatic involvement, and if metastasis to liver is found resectable. [22,23]

However, staging laparoscopy can identify patients withextra hepatic involvement of metastatic disease and it can altertreatment plans.

#### VI. Conclusion:

Diagnostic laparoscopy plays an important role in abdominal malignancies. It is very accurate in detecting peritoneal deposits and hepatic deposits which are not detected on imaging modalities.

Diagnostic laparoscopy, performed before the planned surgical procedure to know the operability is found to be safe and effective.

Laparoscopy is found to be more useful in staging of gastric, pancreatic cancers, when compared to colon cancers. Staging Laparoscopy gives more details about extent of the disease which changed the course of management in significant number of patients.

#### **References:**

- [1]. Hunerbein M, Rau B, Hohenberger P, Schlag PM et al. The role of staging laparoscopy for multimodal therapy of gastrointestinal cancer. Surg Endosc 1998; 12(7):921-5.
- [2]. Bogen GL, Manino AT, Scott-Conner C. Laparoscopy for staging and palliation of gastrointestinal malignancy. Surgical Clinics of North America. 1996; 76(3):557-69.
- [3]. Hemming AW, Nagy AG, Scudamore CH, Edelmann K. Laparoscopic staging of intraabdominal malignancy. Surg Endosc 1995;9:325–8.
- [4]. Brady PG, Pebbles M, Goldshimid S. Role of laparoscopy in the evaluation of patients with suspected hepatic or peritoneal malignancy. Gastrointest Endosc 1991;37(1):27–30.
- [5]. Stellato TA. History of laparoscopic surgery. Surg Clin N Am 1992;72:997-1001.
- [6]. Lehnert T, Rudek B, Kienle P, Buhl K, Herfarth C. Impact of diagnostic laparoscopy on the management of gastric cancer: prospective study of 120 consecutive patients with primary gastric adenocarcinoma. Br J Surg. 2002 Apr;89(4):471-5.
- [7]. Muntean V, Oniu T, Lungoci C, Fabian O, Munteanu D, Molnar G et al. Staging laparoscopy in digestive cancers. J Gastrointestin Liver Dis. 2009 Dec;18(4):461-7.
- [8]. Nord HJ, Boyd WP. Diagnostic laparoscopy. Endoscopy 1992;24:133-137.
- [9]. Jemal A, Murray T, Ward E et al. Cancer statistics, 2005. CA Cancer J Clin 2005;55:10–30.
- [10]. Parker SL, Tong T, Bolden S et al. Cancer statistics, 1996. CA Cancer J Clin 1996;46:5–27.
- [11]. Samee A, Moorthy K, Jaipersad T, Crisp W, Cheruvu C, Elder J, Deakin M. Evaluation of the role of laparoscopic ultrasonography in the staging of oesophagogastric cancers. *Surg Endosc* 2009; 23: 2061-2065
- [12]. O'Brien MG, Fitzgerald EF, Lee G, Crowley M, Shanahan F, O'Sullivan GC. A prospective comparison of laparoscopy and imaging in the staging of esophagogastric cancer before surgery. *Am J Gastroenterol* 1995; 90: 2191-2194
- [13]. Velanovich V, Wollner I, Ajlouni M. Staging laparoscopy promotes increased utilization of postoperative therapy for unresectable intra-abdominal malignancies. J Gastrointest Surg 2000; 4:542-6.
- [14]. Burke EC, Karpeh MS, Conlon KC, et al Laparoscopy in the management of gastric adenocarcinoma. Ann Surg 1997; 225:262-7.
- [15]. Warshaw AL, Tepper JE, Shipley WU. Laparoscopy in the staging and planning of therapy for pancreatic cancer. Am J Surg 1986; 151:76-80.
- [16]. Nakagawa S, Nashimoto A, Yabusaki H. Role of staging laparoscopy with peritoneal lavage cytology in the treatment of locally advanced gastric cancer. Gastric Cancer 2007; 10: 29-34
- [17]. Ajani JA, Mansfield PF, Ota DM. Potentially resectable gastric carcinoma: current approaches to staging and preoperative therapy. World J Surg 1995;19:216-220.
- [18]. Molloy RG, McCourtney JS, Anderson JR. Laparoscopy in the management of patients with cancer of the gastric cardia and

### Role of Diagnostic Laparoscopy in the Management of Gastro Oesophageal, Pancreatic and...

- oesophagus. Br J Surg 1995;82:352–4.
- [19]. Cuschieri A. Laparoscopy for pancreatic cancer: Does it benefit the patient? Eur J SurgOncol 1988; 14:41-44.
- [20]. Conlon KC, Dougherty E, Klimstra DS, Coit DG, Turnbull AD, Brennan MF. The value of minimal access surgery in the staging of patients with potentially resectable peripancreatic malignancy. Ann Surg 1996;223:134–140.
  Stefanidis D, Grove KD, Schwesinger WH, Thomas CR Jr. The current role of staging laparoscopy for adenocarcinoma of the
- [21]. pancreas: a review. Ann Oncol. 2006 Feb;17(2):189-99.
- [22]. Ward BA, Miller DL, Frank JA, Dwyer AJ, Simmons JT, Chang R et al. Prospective evaluation of hepatic imaging studies in detection of colorectal metastases: correlation with surgical findings. Surgery 1989;105:180-7.
- [23]. Thaler K, Kanneganti S, Khajanchee Y, Wilson C, Swanstrom L, Hansen PD. The evolving role of staging laparoscopy in the treatment of colorectal hepatic metastases. Arch Surg. 2005 Aug;140(8):727-34.

DOI: 10.9790/0853-14104107113 www.iosrjournals.org 113 | Page