A new pattern of traumatic cataract: "The grayish brown sun"

Rida El Hadiri :, Department of Ophthalmology A, Mohammed V University of Rabat , Faculty of Medicine and Pharmacy of Rabat.

Rim El Hachimi :, Department of Ophthalmology A, Mohammed V University of Rabat, Faculty of Medicine and Pharmacy of Rabat.

Samira Tachfouti :, Department of Ophthalmology A, Mohammed V University of Rabat, Faculty of Medicine and Pharmacy of Rabat.

Nourdine Boutimzine :, Department of Ophthalmology A, Mohammed V University of Rabat, Faculty of Medicine and Pharmacy of Rabat.

Abdellah Amazouzi :, Department of Ophthalmology A, Mohammed V University of Rabat, Faculty of Medicine and Pharmacy of Rabat.

Lalla Ouafa Cherkaoui :, Department of Ophthalmology A, Mohammed V University of Rabat, Faculty of Medicine and Pharmacy of Rabat.

Date of Submission: 07-04-2023	Date of Acceptance: 20-04-2023

Clinical image:

A 9-year-old boy presented to us for progressive onset of blurred vision in his left eye over a 2-year period. His personal medical history was positive for a blunt trauma in the same eye while playing football three years ago. His best corrected visual acuity was counting fingers OS and 6/6 OD. Upon examination, extraocular movements were full, there was no relative afferent pupillary defect, and intraocular pressures were 12 mm Hg OU. There was no proptosis. Anterior segment examination showed an atypical left anterior dense subcapsular cataract with a grayish brown roundish patch and spikes spreading from his border (figure 1). He was found to have no additional ocular abnormality associated with this lesion at ocular ultrasound examination. Computed tomography scan ruled out the presence of an intraocular foreign body. The fellow eye was unremarkable. The patient underwent cataract surgery followed by management of amblyopia. To our knowledge, this is the first case reporting such pattern for traumatic cataract that may be called "The grayish brown sun".

A new pattern of traumatic cataract: "The grayish brown sun"

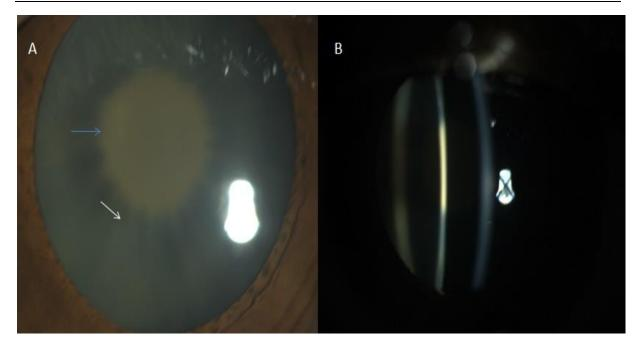

Figure 1: The slit lamp examination using diffuse illumination (magnification *16) showing anterior subcapsular cataract regarding the pupillary area with a grayish brown roundish patch (blue arrow) and spikes spreading from his border (white arrow) (A) highlighted by direct illumination with narrow slit width (B)

Disclosure of interest: The authors declare that they have no conflict of interest.

Rida El Hadiri, et. al. "A new pattern of traumatic cataract: "The grayish brown sun"." *IOSR Journal of Dental and Medical Sciences (IOSR-JDMS)*, 22(4), 2023, pp. 48-49.