## Clinical image unilateral morning glory syndrome

Dr. Elakhdari Meriem, Dr BardiChaimaa, Dr. Akannour Younes, Dr Mrad Khalil, Dr. Hassina Salma, Pr. SerghiniLouai, Pr. El Hassan Abdellah,

## PrBerraho Amina

Corresponding author: Meriem Elakhdari Department of ophthalmology B; hospital of specialties, Rabat. Morocco

Date of Submission: 01-03-2023	Date of Acceptance: 12-03-2023

8 years old child, with no family history of ocular disease or congenital anomalies, who consulted for convergent strabismus in his left eye.

The best corrected visual acuity was 2/10in the left eye and 10/10 in the right eye.

Slit lamp examination, intraocular pressures, and motility were normal in both eyes,

fundus examination of the left eye showed a large excavated discpartially occupied by glial tissue with peripapillary chorioretinalpigmentation. The blood vessels were supernumerary and spread radially from the disc.

The right eye's examination was normal

On general examination, no cranio-encephalic malformation was found, and the neurologic examination was normal.

Refraction was performed as well as rehabilitation of functional amblyopia

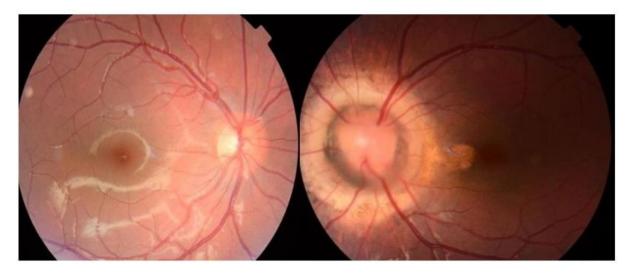

Fundus photographs showingexcavation of the optic disc with peripapillary pigmentation and radiating vessels in the left eye, normal fundus in the right eye.