Accidental ingestion of Gold inlay restoration- A case report

Dr A.P. Tikku¹, Dr Preeti Shukla²

¹[Head of the Department, Professor, MDS in the Department of Conservative Dentistry and Endodontics, King George's Medical College, Chowk, Lucknow (U.P) INDIA]

²[Senior Resident, MDS in the Department of Conservative Dentistry and Endodontics, King George's Medical College, Chowk, Lucknow (U.P) INDIA]

Corresponding author- Dr A.P. Tikku

Abstract: Ingestion of the dental prosthesis seems to be more common than aspiration and is mainly seen in elderly patient causing serious complications. We present a case of 67 years old man who accidentally swallowed a 10 years old gold inlay restoration while eating. The diagnosis was made by radiographic examination revealing the presence of the foreign body in the right oropharynx.

Keywords: Ingestion, Foreign body, Aspiration, Gold Inlay, Gastrointestinal tract.

Date of Submission: 24-06-2018 Date Of Acceptance: 09-07-2018

I. Introduction

Accidental ingestion of dental prosthesis is a common clinical problem. Prosthesis lodged in different parts of gastrointestinal tract lead tovarious surgical complications including perforation, bleeding, penetration toneighbour organs and obstruction. The most common site of impaction is oesophagus¹.

To minimize these complications early diagnosis and adequate management is required. The swallowing of removable prosthesis has greater difficulty in retrieval than fixed. Large size and configuration of the prosthesis prevent smooth glide and cause impaction in the oesophagus².

About 80% of all ingested foreign bodies pass out through entire gastrointestinal tract spontaneously and 20% of them can impact at different levels of the tract³. Aspiration of dental object may shift causing airway obstruction potentially leading to hypoxemia and fatal infections⁴

If significant symptoms developand object fails to progress then endoscopic or surgical intervention is indicated. Prosthesis made of radiolucent materials (removable) on ingestion can make radiographic identification difficult⁵. Therefore,it is suggested that radio opaque material should be placed during fabrication to aid in radiographic identification.

II.Case Report

A 67 years old man accidentally swallowed his10 years gold dental inlay restoration while eating. Patient felt itching at the right side of the neck after half an hour of the ingestion. A head and neck and chest radiograph was done which demonstrated a radio-opaque mass near the rightoropharynx (fig.1). During the first 1hr the patient was asymptomatic and advised to take natural laxatives and wait to pass with the faecal matter⁶.

The inlay was fabricated about 10yrs back which was good in retention but from last 2 months food lodgement and bleeding from the gums in that region was observed. After ingestion of the inlay patient was kept under observation. He didn't observed any pain or discomfort. Patient was comfortable in breathing and swallowing. He was given natural laxatives immediately after ingestion and after 20 minutes again radiographs were done and inlay was not visible (fig.2). Inlay was passed out along with the stools. After 2days of outpatient follow-up the patient was well.

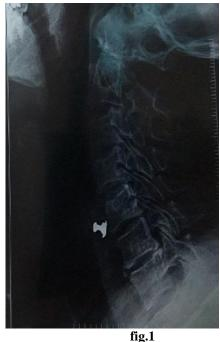

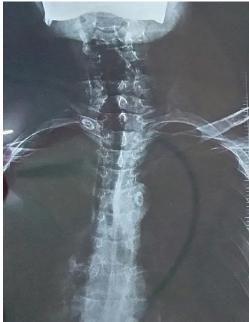

1 fig.2

III. Discussion

Foreign bodies of aero digestive tract is not an uncommonproblem. However, the most common complications is perforation of gastrointestinal tract. Important issue increasing the risk of dental prosthesis ingestion is lack of patient awareness, regular check-ups and denture change or compliance⁷. Aspiration is mostly encountered among patients with psycho-neurological deficit, alcohol intoxication, drug overdose, general anaesthesiaand maxillofacial trauma⁸. In conscious patients aspiration oringestion can occur during fall, eating, drinking and sleep. Dental prosthesis are implemented for the improvement of mastication, occlusion and aesthetics. Dentists should be aware of the potential problems of prosthesis ingestion and its management.

The upper constriction being the narrowest portion of the oesophagus and thus is the commonest site of the impaction of dental prosthesis⁹. Most of the reported cases demonstrate ingestion of removable dentures especially partial ones. However, fixed dentures also become a subject of ingestion in case of spontaneous or traumatic dislodgement¹⁰.

Complications related to denture ingestion are necrosis, perforation, penetration to adjacent organs, bleeding and obstruction. Gastrointestinal bleeding is a result of ulceration and vessel erosion, oesophageal obstruction can occur but rare with inlay ingestion¹¹. The mostfrequently ingested dental objects include teeth, fillings, crowns, bridges, and dental tools.

More than 90 % of the ingested patients had no symptoms. Once ingestion is confirmed, immediate treatment should be done, since the majority of the cases need endoscopy or even surgery. Dental gold inlay is radio-opaque and can be easily localised and identified on a standard chest radiograph. In cases both posterior-anterior and lateral X-ray films should be taken to confirm the location of foreign objects in the gastrointestinal tract¹².

However, once ingestion is confirmed, observation could be performed until the foreign object excreted. If there is no possibility of excretion, endoscopy should be chosen. The follow-up also suggested that the treatment was suitable and the complications were under control. The prognosis was pretty good.

If aspiration occur, patients can be instructed to cough forcefully to expel the object, however, the vast majority of dental aspirations require medical evaluation and intervention¹³. Even asymptomatic patients should be evaluated as an aspirated object may shift causing airway obstruction. Other uncommon complications of dental aspiration include airway obstruction potentially leading to hypoxemia and perforation leading to potentially fatal infectious or bleeding complications.

In this case the gold inlay was cemented almost 10yrs back and it was working well. The factor which may be considered for its dislodgement and subsequent ingestion was the presence of periodontal disease in that region. Periodontal pocket leads to food lodgement and further causes dissolution of the cement and secondary caries leading to loosing of the gold inlay. The prognosis for dental ingestion is typically excellent, as it was in this case.

Thorough clinical and radiological evaluations are required for the ingested objects. Early location of an ingested dental prosthesis facilitates appropriate and timely treatment management and referral.

IV. Conclusion

Ingestion of fixed and removable dental prosthesis is a common complication. Early diagnosis and thorough documentation is necessary so as to provide vital treatment options. Patients with loose dental prosthesis and periodontal problems associated with the same tooth should revisit their dentists immediately.

References

- [1]. P. Nandi, G.B. Ong. Foreign body in the esophagus, review of 2394 cases. Br. J.Surg.1978;65:5-9.
- [2]. Treska TP, Smith CC. Swallowed partial denture. Oral Surg Oral Med Oral Pathol.1991;72:756-7.
- [3]. W. Cheng, P.K. Tam. Foreign-body ingestion in children: experience with 1265cases. J. Pediatr. Surg. 1999;34:1472-1476.
- [4]. W.A. Webb. Management of foreign bodies of the upper gastrointestinal tract. Gastrointest. Endosc.1995;41:39-51.
- [5]. J.T. Denny, S. Yeh, A. Mohiuddin et al. Preventing "A Bridge Too Far": promoting earlier identification of dislodged dental appliances during the perioperative period. J. Clin. Med. Res. 2015;7(2):115-117.
- [6]. M. Gachabayov, M. Isaev, L Orujova et al. Swallowed dentures: Two cases and a review. Annals of Med and Surg. 2015;4:407-413.
- [7]. G.G. Ginsberg. Management of ingested foreign objects and food bolus impactions. Gastrointest. Endosc. 1995;41:33-38.
- [8]. E.D. Hodges, T.M. Durham, R.T. Stanley. Management of aspiration andswallowing incidents: a review of the literature and report of a case. ASDC J.Dent. Child.1992;59:413-419.
- [9]. S.N. Bandyopadhyay, S. Das, S.K. Das, et al. Impacted dentures in the oesophagus. J. Laryngol.Otol.2014; 1-7.
- [10]. S. Khadda, A.K. Yadav, A. Ali, et al. A rare case report of sigmoid colonperforation due to accidental swallowing of partial denture. Indian J. Surg.2015;77(2):152-154.
- [11]. Susini G, Pommel L, Camps J. Accidental ingestion andaspiration of root canal instruments and other dentalforeign bodies in a French population. IntEndod J2007;40(8):585-9.
- [12]. G. Jüngling, V.Wiessner, C. Gebhardt, et al. Enterocolic fistula due to foreign body perforation. Dtsch. Med. Wochenschr Article in German1994;119:63-66.
- [13]. Hill EE, Rubel B. A practical review of prevention andmanagement of ingested/aspirated dental items. Gen Dent2008;56(7):691-4.

Dr A.P. Tikku" Accidental ingestion of Gold inlay restoration- A case report. "IOSR Journal of Dental and Medical Sciences (IOSR-JDMS), vol. 17, no. 7, 2018, pp 24-26.
