# Case Study on Enterolithiasis presenting with Intestinal Obstruction

Dr. Krishna Gopal<sup>1</sup>, \*Dr. Nameer Faiz<sup>2</sup>, Dr. Nadeem Ahmad<sup>3</sup>,

<sup>1</sup>Associate Professor, Department of Surgery, Indira Gandhi Institute Of Medical Sciences, Patna, Bihar, India <sup>2</sup>Senior Resident, Department of Surgery, Indira Gandhi Institute Of Medical Sciences, Patna, Bihar, India <sup>3</sup>Senior Resident, Department of Surgery, Indira Gandhi Institute Of Medical Sciences, Patna, Bihar, India Department of General Surgery, Indira Gandhi Institute of Medical Sciences, Patna, Bihar, India \*Corresponding author: Dr. Nameer Faiz

**Abstract:** Enterolithiasis or formation of gastrointestinal concretions is an uncommon medical condition that develops in the setting of intestinal stasis in the presence of the intestinal diverticula, surgical enteroanastomoses, Cholecysto-enteric fistulas, intestinal kinking from intra-abdominal adhesions, Crohn's diseaseand intestinal tuberculosis. We present a case of sub-acute small intestinal obstruction owing to a large impacted stone in the terminal ileum in a 65 years old man. The diagnosis was made by computed tomography. Laparotomy revealed grossly dilated small bowel with a 6cm intraluminal stone impacted in the terminal ileum. Resection and Anastomosis of the involved segment was done.

Keywords: Enterolithiasis; Cholecysto-enteric fistulas; impacted ileum stone; enterolithotomy,

## I. Introduction

Enterolithiasis is classified into primary and secondary types. Enterolithswere first described by Pfahler and Stamm in 1915, but enterolith causing ileus similar to gallstone ileus was first reported by Philips in 1921.[1] Primary enteroliths arise in areas of intestinal stasis in the setting of diverticular disease, surgical enteroanastomosis, blind pouches, and intestinal stenosis or strictures seen in the infectious or inflammatory bowel diseases.

Secondaryenteroliths include gallbladder and renal stones that may migrate into the gastrointestinal tract as a result of fistula formation. Prevalence of enterolithiasis ranges from 0.3% to 10% in selected populations. Proximalprimary enteroliths are composed of choleic acid salts and distal enteroliths are usually calcified

Clinical presentation includes abdominal pains, distension, nausea, and vomiting of occasionally sudden but often fluctuating sub-acute nature which occurs as a result of the enterolith tumbling through the bowel lumen. Radiological imaging can help establish a diagnosis in a patient at risk. The complications include bowel obstruction, direct pressure injury to the intestinal mucosa, intestinal gangrene, intussusceptions, gastrointestinal haemorrhage, and perforation. Mortality of primary enterolithiasis may reach 3% and secondary enterolithiasis 8%. Risk factors include poorly conditioned patients with significant obstruction and delay in diagnosis. Treatment relies on timely recognition of the disease and endoscopic or surgical intervention

## **Corresponding Author-**

Dr. NameerFaiz, M.S, MRCSEd Senior Resident, Department of General Surgery, Indira Gandhi Institute of Medical Sciences, Patna, Bihar, India drnameerfaiz@gmail.com

## **II.** Case Presentation

A 65-year-old male presented with sub-acute obstruction for 25 days with history of recurrent colicky pain in abdomen. After thorough history taking and examination patient was subjected to radiological imaging.

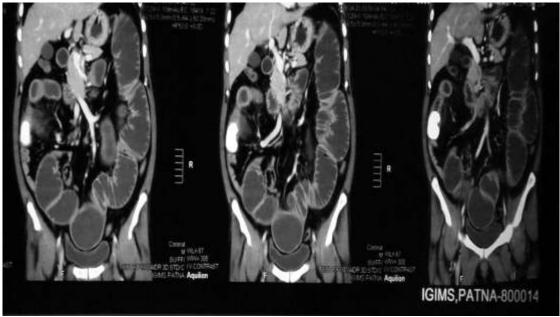

Fig 1

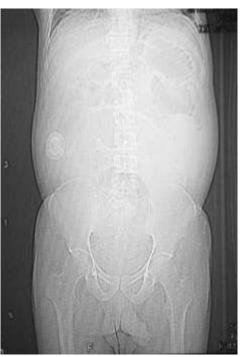

Fig 2

Plain X-ray and CECT of the abdomen showed a round opacity in the Right Iliac Fossa as can be seen in the photographs below. CT was suggestive of mechanical cause of small bowel obstruction in the distal ileum. Hence decision for operative exploration was done after optimization of the patient.

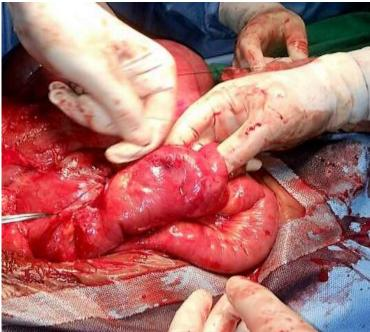

Fig 3

. On exploration, therewas obstruction in the ileum at approximately 15 cm from the ileocaecaljunction due to one hard impacted enterolith (approx 5-6 cm in diameter). The stone was immobile and no amount of maneuvering would allow removal on enterotomy. Hence resection was planned. The restof the proximal bowel was dilated and distended. Resection and Anastomosis of the involved segment of Ileum was done. Specimen can be seen below in Fig 4

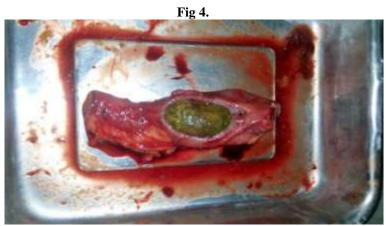

Bowel activity returned in 48 hour and postoperative recovery was uneventful, and the patientwas discharged on the 8th postoperative day.

## III. Discussion

Primary enterolithiasis may be asymptomatic or may present with sub-acute or acute intestinal obstruction.[2]The reported prevalence of primary and secondary enterolithiasisin selected populations varies widely from 0.3% to 10% and is largely dependent upon clinical presentation, etiology, and underlying risk factors. Intraluminal stone formation of various sizes is more commonthan anticipated, typically remains underreported in absence of clinical symptoms or due to its minute size that permits intermittent passage, and may not bevisualized on conventional radiologic imaging in majority of the cases. Primary enteroliths are classically formed in the areas of stasis within the bowel in the presence of the intestinal diverticula, surgical side-to-side enteroanastomoses, blind pouches (cul-de-sac), afferent loops in the Billroth II gastrojejunostomy and Roux-en-Y procedures, incarcerated hernias, small intestinal tumors, intestinalkinking from intra-abdominal adhesions, or proximal to the intestinal strictures encountered in cases of Crohn's disease and intestinal tuberculosis [3,4]. Gallstone ileus remains the most common form of secondary enterolithiasis. This condition

arises in estimated 0.3%-0.5% of general cholelithiasis [5,6]. It accounts for approximately 1%-4% of all cases of mechanical bowel obstruction, while significantly increasing to 25% in geriatric population [7].

It is interesting to note that althoughintestinal tuberculosis is fairly common in India and isassociated with multiple strictures of small intestine, providing ideal conditions for enterolithiasis, surprisingly, its occurrence seems to be rare. Low dietary calciumintake along with high phytate content may be the reasonfor the low incidence in such patients. [8]

Clinical presentation of enterolithiasis varies according to the etiology, age, location, chemical composition, finally, dimensions of the stone. Primary enterolithiasis should be suspected in a younger patient with underlying inflammatory bowel disease (industrialized countries) or tuberculosis (third world countries) or an older patient with intestinal surgery or small bowel diverticular disease who presents with abdominal pains, distention, nausea, and vomiting of occasionally sudden but often fluctuating subacute nature which occurs as a result of the enterolith tumbling through the bowel lumen [9,10].

Optimal treatment of enterolithiasis should focus on enterolithremoval and correction of underlying pathologyto prevent future formation of additional enteroliths. Incases of acute intestinal obstruction, expectant managementwith serial abdominal examinations, electrolytecorrection, appropriate hydration, and nasogastric tubesuctioning may be selectively considered for stones lessthan 2 cm in size in absence of underlying luminal compromise[11].

Spontaneous passage of a larger stone is unlikelyand a thorough search for an underlying pathologyshould be performed. In cases of intestinal stricturing, stenosis, or an anastomotic defect, an attempt at endoscopic segment dilatation and stone retrieval may beconsidered first. Surgical management remains the mainstay of therapy in the majority of the cases, with an attemptat digital fragmentation of the stone followed by manual "milking" of the smaller parts into the large intestine being successful in nearly 50% of the cases[12]. Alternatively, proximal enterotomy of the non-edematous segment with manual enterolith removal may be performed. In cases of impacted, immobile stones, inflammation, perforation, necrotic bowel, congenital diverticuli, and congenital duplication of the gut, resection of the involved gut segment and primary bowel anastomosis is the best option.[13][14]

## **IV. Conclusion**

Enterolithiasis is an uncommon cause of intestinal obstructionand can occur in patients of all age groups. It should beconsidered with high index of suspicion when plain abdominal radiograph or CT Scan shows multipleradio opaque shadows in a patient with mechanical smallbowel obstruction. It can be differentiated from gallstone ileusby documenting the absence of biliary pathology by ultrasoundor CT scan. Enterolithiasis may occur in the absence of anybowel pathology. The treatment is essentially surgical forrelieving obstruction as well as for confirmation of diagnosis.

#### References

- [1]. Ruiz Marín M, Tamayo Rodríguez ME, González Valverde FM, Méndez Martínez M, Sánchez Cifuentes Á, MaestreMaderuelo M, *et al.* Non-obstructive enterolithiasis: Report of two cases. GastroenterolHepatol 2012;35:247-50.
- [2]. Batra RK, Sandhu NS. Jejunal diverticulosis with enterolithpresenting as acute intestinal obstruction. Indian J Surg2005;67:219-21.
- [3]. Tan WS, Chung AY, Low AS, Cheah FK, Ong SC. Enterolithformation in the roux limb hepaticojejunostomy. DigDisSci 2007; 52: 3214-3216
- [4]. Wilson I, Parampalli U, Butler C, Ahmed I, Mowat A. Multiplelargeenteroliths associated with an incisional hernia:a rare case. Ann R CollSurgEngl 2012
- [5]. Lassandro F, Romano S, Ragozzino A, Rossi G, Valente T, Ferrara I, Romano L, Grassi R. Role of helical CT in diagnosisof gallstone ileus and related conditions. AJR Am J Roentgenol2005; 185: 1159-1165
- [6]. Nakao A, Okamoto Y, Sunami M, Fujita T, Tsuji T. The oldestpatient with gallstone ileus: report of a case and reviewof 176 cases in Japan. Kurume Med J 2008
- [7]. Kirchmayr W, Mühlmann G, Zitt M, Bodner J, Weiss H, Klaus A. Gallstone ileus: rare and still controversial. ANZJ Surg 2005; 75: 234-238
- [8]. Mishra D, Singh S, Juneja M. Enterolithiasis: An uncommonfinding in abdominal tuberculosis. Indian J Pediatr2009;76:1049-50.
- [9]. Mendes Ribeiro HK, Nolan DJ. Enterolithiasis in Crohn's disease. Abdom Imaging 2000; 25: 526-529
- [10]. Tewari A, Weiden J, Johnson JO. Small-bowel obstructionassociated with Crohn's enterolith. EmergRadiol 2013; 20:341-344
- [11]. Ihara E, Ochiai T, Yamamoto K, Kabemura T, Harada N. A caseof gallstone ileus with a spontaneous evacuation. Am J Gastroenterol 2002; 97: 1259-1260
- [12]. Leow CK, Lau WY. Treatment of small bowel obstruction byjejunalenterolith. Surgery 1997; 122: 977-978
- [13]. Perez Nolan E, Phillips Cherie R, Webber John D, GuzmanCB, Saksouk FA, Ehrinpreis MN. Jejunal obstruction causedby a calcified enterolith. PractGastroenterol 2006;30:49-53
- [14]. Quazi MR, Mukhopadhyay M, Mallick NR, Khan D, BiswasN, Mondal MR. Enterolith containing uric acid: An unusual causeof intestinal obstruction. Indian J Surg 2011;73:295-7

\* Dr.Nameer Faiz.et al "Case Study on Enterolithiasispresenting with Intestinal Obstruction." IOSR Journal of Dental and Medical Sciences (IOSR-JDMS) 16.7 (2017): 56-59.